SECOND EDITION

THE USE OF FORENSIC ANTHROPOLOGY

ROBERT PICKERING DAVID BACHMAN



THE USE OF FORENSIC ANTHROPOLOGY

SECOND EDITION

THE USE OF FORENSIC ANTHROPOLOGY

SECOND EDITION

ROBERT PICKERING DAVID BACHMAN



CRC Press is an imprint of the Taylor & Francis Group, an **informa** business

CRC Press Taylor & Francis Group 6000 Broken Sound Parkway NW, Suite 300 Boca Raton, FL 33487-2742

© 2009 by Taylor & Francis Group, LLC CRC Press is an imprint of Taylor & Francis Group, an Informa business

No claim to original U.S. Government works Printed in the United States of America on acid-free paper 10 9 8 7 6 5 4 3 2 1

International Standard Book Number-13: 978-1-4200-6877-1 (Hardcover)

This book contains information obtained from authentic and highly regarded sources. Reasonable efforts have been made to publish reliable data and information, but the author and publisher cannot assume responsibility for the validity of all materials or the consequences of their use. The authors and publishers have attempted to trace the copyright holders of all material reproduced in this publication and apologize to copyright holders if permission to publish in this form has not been obtained. If any copyright material has not been acknowledged please write and let us know so we may rectify in any future reprint.

Except as permitted under U.S. Copyright Law, no part of this book may be reprinted, reproduced, transmitted, or utilized in any form by any electronic, mechanical, or other means, now known or hereafter invented, including photocopying, microfilming, and recording, or in any information storage or retrieval system, without written permission from the publishers.

For permission to photocopy or use material electronically from this work, please access www.copyright.com (http://www.copyright.com/) or contact the Copyright Clearance Center, Inc. (CCC), 222 Rosewood Drive, Danvers, MA 01923, 978-750-8400. CCC is a not-for-profit organization that provides licenses and registration for a variety of users. For organizations that have been granted a photocopy license by the CCC, a separate system of payment has been arranged.

Trademark Notice: Product or corporate names may be trademarks or registered trademarks, and are used only for identification and explanation without intent to infringe.

| Library of Congress Cataloging-in-Publication | n Data |
|--|-----------------|
| Pickering, Robert B. | |
| The use of forensic anthropology / Robert B. Pickering and I | David Bachman. |
| 2nd ed. | |
| p. cm. | |
| Includes bibliographical references and index. | |
| ISBN 978-1-4200-6877-1 | |
| 1. Forensic anthropology. I. Bachman, David C. (David Char | les) II. Title. |
| GN69.8.P53 2009 | |
| 614'.17dc22 | 2008033792 |

Visit the Taylor & Francis Web site at http://www.taylorandfrancis.com

and the CRC Press Web site at http://www.crcpress.com

ά is book is dedicated to Triena Harper with whom both authors worked for many years her service in the Jefferson County (Colorado) Coroner's Office exemplifies the dedication, compassion, and professionalism that inspire us all.

Table of Contents

| Preface Acknowledgments The Authors Contributors | | xi xv xvii xix |
|---|---|--|
| 1 | Introduction | 1 |
| 2 | "Some Bones Have Been Found" | 7 |
| | Setting the Scene Scenario One Scenario Two | 8 8 10 |
| | Nine Key Points to Remember When Skeletal Remains Are Discovered | 13 |
| 3 | What the Forensic Anthropologist Can and Cannot Do | 15 |
| | Finding a Forensic Anthropologist What the Forensic Anthropologist Can Do How to Find a Forensic Anthropologist Establishing the Ground Rules Letters of Agreement The Case Report Case Report Samples | 15 17 26 29 32 35 36 |
| 4 | Techniques for Recovering Skeletonized Human Remains | 45 |
| | Equipment Requirements "I Think There's a Skeleton Buried in This Field" "Here's a Bone, We Have a Problem" "Hey Doc, What's in the Box?" The Forensic Anthropologist and Recovery of Remains Field Recovery | 45 47 50 54 57 67 |

| | The Final Report | 67 |
|---|--|------------|
| | Things You Can Do to Make Recovery Easier | 68 |
| 5 | Ten Key Questions | 71 |
| | Question 1: Is It Bone? | 71 |
| | Question 2: Is It Human? | 74 |
| | Question 3: Is It Modern? | 75 |
| | Question 4: What Bones Are Present? | 81 |
| | Question 5: Is There More Than One Person Present? | 81 |
| | Question 6: What Is the Race, Ethnicity, or Cultural Affiliation | |
| | Question 7: What Is the Sex? | 84 |
| | Question 8: What Is the Age? | 90 |
| | Question 9: What Is the Stature? | 97 |
| | Question 10: What Are the Individual Characteristics of the | |
| | Remains? | 99 |
| | Summary | 101 |
| 6 | Assessing Ancestry (Race) from the Skeleton | 103 |
| | George W. Gill | |
| | What Is Race, Ethnicity, or Cultural Affiliation? What Methods Are Used to Establish Ancestry/Race from | 104 |
| | Bones? | 107 |
| | How Accurate Are Assessments of Ancestry/Race from Bones? Conclusions | 109 110 |
| 7 | Determination of Time since Death | 113 |
| | The Body | 115 |
| | The Microenvironment | 116 |
| | Eight Essential Environmental Categories of Information | 118 |
| 8 | Special Techniques: Their Value and Limitations | 121 |
| | Facial Reconstruction | 121 |
| | Direct Facial Reconstruction | 122 |
| | Craniofacial Superimposition | 128 |
| | Video Superimposition | 129 |
| | Footprint Impression Analysis | 129 |
| | Osteon Counting | 130 |
| | Bitemark Analysis | 131 |
| | ABO Blood Typing | 132 |
| | Forensic Toxicology | 133 |

| | ¹⁴ C Dating DNA Testing | 134 134 |
|--------|---|--|
| 9 | An Introduction to Forensic Science and DNA | 137 |
| | Heather Miller Coyle | |
| | Forensics Defined What Is DNA? Benefits and Limitations of DNA DNA Databases The Future of Forensic DNA References | 137 138 141 141 142 143 |
| 10 | Skeletal Trauma and Identifying Skeletal Pathology | 145 |
| | Antemortem Trauma Perimortem Trauma Postmortem Trauma Pseudotrauma Pathologic Changes in Bone Follow-Up Steps for Skeletal Abnormalities | 145 149 151 155 159 167 |
| 11 | Putting Your Case Together | 169 |
| | Closing the Case, Closing the Book | 171 |
| Apper | ndix: Report Forms Human Remains Investigation: | 177 |
| | General Information Contextual Description Recovery Area General Description of Remains Inventory Photo and Video Inventory | 181 182 183 184 186 187 |
| Gloss | ary | 189 |
| Biblio | graphy | 193 |
| Index | | 195 |

Preface

This book is written for medical examiners, coroners, and other law enforcement officers who are responsible for conducting death investigations. Forensic analysis has become and will continue to be a complex and highly specialized field of study. No longer can the lone investigator take on the responsibilities of doing all the work of recovery, examination, and interpretation of a human remains resulting from unexplained circumstances. Today, a forensic investigation requires a team of specialists from many different scientific fields of study as well as legal and law enforcement specialists.

Of the many specialties that sometimes are used in forensic investigation, forensic anthropology is most often associated with the analysis of skeletonized human remains. Although this characterization is correct, it also is true that in recent years the range of cases on which forensic anthropologists consult has expanded dramatically. Unfortunately, forensic anthropology has become a popular topic for novels, TV programs, and even movies. While publicity sometimes can be helpful, the wrong kind of publicity can raise expectations beyond what the real specialist is able to deliver. Moreover, frequent publicity in the media about forensic anthropologists makes it appear that these specialists are more numerous than they really are.

This volume is written to give the medicolegal officer some guidelines for determining how to choose and when to use a forensic anthropologist. This book assumes that the medicolegal officer is not a trained anthropologist and is not particularly interested in how anthropologists do what they do. As Andy Principe, founder and former director of the Northern Illinois Police Crime Lab once said, "Bob, cops don't give a damn about how you do your job. They want to know how you are going to help them do their job." The authors assume that you want to do your job effectively and efficiently. This book shows how forensic anthropologists can help you do a better job.

The authors have tried to write this volume in a manner that is enjoyable to read as well as informative. Many examples and anecdotes are offered to illustrate the theoretical and procedural points that we are trying to make. We have tried to keep in mind that you are not necessarily anthropological or medical specialists. For that reason, we have kept jargon to a minimum to make our writing as clear as possible. Unfortunately, it is impossible to eliminate all jargon; indeed, jargon is the language each group of specialists invents to talk among themselves about their subject. To the best of our abilities, the authors will define terms in context so that a common use and understanding can be achieved.

Chapter 1 introduces the field of forensic anthropology. A historical overview shows that, in one form or another, forensic anthropology has been around for at least 200 years. Frequently, forensic anthropology has been associated with the recovery and identification of soldiers deceased in military conflicts.

Chapter 2 gives basic information about how to approach a forensic recovery site. A number of common sense guidelines should be followed to maximize the retrievable information, while minimizing redundant effort and personnel. One of those suggestions pertains to who exactly is required to be on the site and when versus those who have come to watch. Although access is sometimes a sensitive matter, particularly when other officers or elected officials are involved, it is crucial that it be controlled.

Chapter 3 offers some insights into forensic anthropology as a discipline and how one goes about finding the right forensic anthropologist. As mentioned earlier, although it might appear that there are many forensic anthropologists available, in fact there are fewer than 70 and they are not evenly distributed across the United States. Finding one may not always be easy. The best way to do it is in advance rather than waiting for a case to force the issue.

Chapter 4 discusses some of the scenarios in which the forensic anthropologist is helpful. A point repeatedly stressed is that the analysis and interpretation begin at the recovery site. If at all possible, the anthropologist should be part of the recovery team. The sooner he or she enters the case, the more comprehensive and better the data that will result. Forensic anthropologists, particularly those also trained in archaeology, can be invaluable. One of the old stereotypes of anthropologists is that they take too long to excavate. Just the opposite is true. Because these people have the knowledge of and experience with human remains and excavation techniques, they can excavate faster, more efficiently, and more carefully than people without training.

Once the recovery is made, detailed analysis begins. Chapter 5 presents a series of 10 questions that need to be answered about each case. Each is illustrated by real cases. This chapter also stresses that there is an order to the 10 questions. The answers to early ones are necessary for the accurate determination of the later ones.

Chapter 6 presents George Gill's perspective on race/ethnicity/ancestry. Although all three are related, they are not the same. In the modern world, contact between people from widely disparate cultures is not uncommon. Sometimes children result from those interactions. The United States has become a magnet, if not a melting pot, for people around the world. Because of the greater biological and cultural diversity, anthropologists are reviewing and rethinking our approach to this important and sometimes politically charged subject. Chapter 7 discusses one of the most difficult variables: determination of time since death. Many factors relating to the body and environment affect this variable. Understanding the kinds of changes that are important makes it easier to understand that this variable is best given and estimated as a time range.

Like every other science, forensic investigation now includes techniques that did not exist a decade ago. Chapter 8 discusses some of the most important of these techniques. This chapter stresses that each technique has value and appropriate uses but also limitations. No technique, regardless of how good or promising, works in all cases. Good use of scientific techniques includes recognizing the limits of each technique.

Chapter 9 is an introduction to forensic analysis and DNA. Over the past two decades, DNA has revolutionized our ability to identify individuals with a high degree of certainty. The theory behind DNA analysis is relatively straightforward, but understanding the techniques, their implications, and limitations are important. Heather Miller Coyle has generously allowed us to use a chapter from her book, *Nonhuman DNA Typing:* à *eory and Casework Applications* (Taylor and Francis, 2007), to help illuminate this important subject.

Chapter 10 is an overview of the major categories of trauma—antemortem, perimortem, and postmortem—that may be observed in forensic cases. Each has a story to tell, but not all of them relate to cause and manner of death. In fact, it is important to know how to differentiate between those incidences of trauma that occurred around the time of death and those that did not. Similarly, evidence of pathology on the skeleton also can be a valuable aid to identification, if properly identified.

Chapter 11 brings the various parts of the process together to reconstruct a case. Again, the point of this book is not to make the reader a professional forensic anthropologist, but rather to define how an anthropologist can help an investigation, and perhaps more importantly, to instruct the reader on how to locate a forensic anthropologist.

Finally, the forms, glossary, and lists of contacts contained in the appendix will provide specific tools and information to help the medicolegal officer create a system and a group of consultants that will contribute to the resolution of cases.

We had five goals when writing this book: first, to help you develop a standard protocol to follow when investigating skeletal remains; second, to remind you what kinds of questions you must have answered in such a case; third, to tell you who the people are who can provide those answers; fourth, to give you some direction on finding those experts; and fifth, to explain some of the steps the experts follow in trying to learn the answers to your questions. We want this book to serve as a guide for the law enforcement officer who is the first responder to a scene with skeletal remains and for the investigators from every agency who are responsible for solving the puzzle of the who, when, and how of an unexplained death.

Acknowledgments

We owe a special debt of thanks to many people. Triena Harper, Chief Deputy Coroner, Jefferson County, Colorado, provided photos, editorial comments, and support as we worked our way to completion of this book. Many thanks to George Gill and Heather Miller Coyle for kindly contributing new chapters to this edition. James Quale, MD, orthopedic radiologist, Swedish Medical Center, Englewood, Colorado, graciously opened his teaching file to provide x-rays of some unique skeletal problems. Linda Shulzkump, MD, created all the line drawings in the text and collaborated on how best to present their content. Lynne Bachman Brown did the initial editing of the first edition, cleaning up the errors in grammar, punctuation, and syntax. Diana Jensen and Carol Boyce provided great help in creating the second edition by accomplishing all of the time-consuming editing and organizing tasks required. Rick Wicker, former photographer at the Denver Museum of Natural History (DMNH), shot some of the photos that were needed to illustrate certain points. For the excellent assistance in digital photography provided by Chris Gimmeson and Sean Campbell, we are eternally grateful. To all of our colleagues who loaned us slides for the book, critiqued our concept, and helped us work through various points, we thank you very much.

We owe a debt of gratitude to Joel Claypool for his early encouragement when we proposed this project and to Becky Masterson, our editor at Taylor & Francis Group, who pressed us to do a second edition and labored diligently and kindly to bring it to completion.

To the extent that this book is successful, all of you deserve credit. For any errors, we take the responsibility.

The Authors

Robert B. Pickering, PhD, has been Collier-Read Deputy Director at the Buffalo Bill Historical Center, Cody, Wyoming, since 1999. He is also associate professor adjunct in the anthropology department, University of Colorado at Denver and the University of Wyoming. Dr. Pickering received his PhD in physical anthropology from Northwestern University in 1984. He received a BA and MA in anthropology from Southern Illinois University in 1972 and 1973, respectively.

Dr. Pickering was presented with the Forensic Service Award from the Royal Thai Institute of Forensic Medicine in Bangkok in 1994 and a Service Award from the Fourth Indo-Pacific Congress on Legal Medicine and Forensic Sciences in 1992. Pickering was elected to Sigma Xi in 1989 and received a letter of commendation from the Commander of the U.S. Army Central Identification Laboratory in Hawaii in 1976. He is a fellow of the Anthropology Section of the American Academy of Forensic Sciences and a member of the American Association of Physical Anthropologists and of the Society for American Archaeology.

Since 1990, Dr. Pickering has published 47 peer-reviewed and popular articles, authored or co-authored five books, and edited three books (academic and trade books) and two series of nonfiction anthropology books for juvenile audiences.

David C. Bachman, MD, is a 1962 graduate of Northwestern University Medical School and completed his residency in orthopedic surgery in the Northwestern Orthopedic Program in 1967. He began private practice and served as assistant professor of orthopedic surgery at Northwestern until 1980. During that time he also served as director of the Center for Sports Medicine at Northwestern and as team physician for the Chicago Bulls.

In 1980, he moved to Ouray County, Colorado, where he continued private practice and was elected coroner of Ouray County; he also served as chairman of the County Emergency Management Board. In 1993, after retiring from private practice, he moved to Denver, Colorado, and became a medical consultant for the U.S. Post Office. In 1995, he advanced as orthopaedic consultant and senior area medical director for Western Area, U.S. Postal Service. In 2002, Bachman was promoted to senior area medical director, Pacific Area, U.S. Postal Service and then in 2006 to national medical administrator, U.S. Postal Service.

His publications include a syndicated sports medicine newspaper column from 1978 to 1991 and three cowritten books: *Dear Dr. Jock,* $\dot{\alpha}$ *e People's Guide to Sports and Fitness;* $\dot{\alpha}$ *e Diet* $\dot{\alpha}$ *at Let's You Cheat;* and $\dot{\alpha}$ *e Way It Was.*

Contributors

George W. Gill

Department of Anthropology University of Wyoming Laramie, Wyoming

Heather Miller Coyle

Forensic Science Department Henry C. Lee College of Criminal Justice & Forensic Sciences University of New Haven West Haven, Connecticut

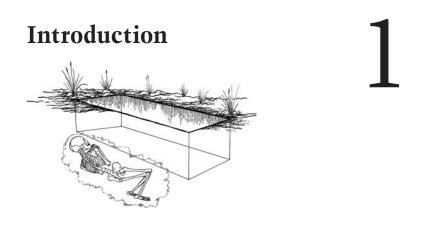

Forensic anthropology has a long tradition in the United States. Its roots are intertwined with other medical and scientific disciplines such as human anatomy, paleontology, dentistry, archaeology, and anthropology. As is true for many kinds of technical and medical developments, the history and use of forensic anthropology are closely linked to military action.

T. Dale Stewart, himself one of the most significant American forensic anthropologists, considers Thomas Dwight, MD, to be the father of American forensic anthropology. Dwight's first paper was published in 1878 and was called "The Identification of Human Skeleton, A Medicolegal Study." Dwight then went on to conduct important research and to publish extensively on topics in human anatomy and forensic anthropology.

More than 10 years earlier during the Civil War, the Union forces began an organized approach to the recovery of the remains of soldiers fallen in battle. The Graves Registration mission of recovering and burying the dead was given to the Quartermaster Corps. Some efforts were made to identify individuals, but success was based almost solely on presence of personal effects.

Surprisingly, there are two important cases that used the methods of forensic anthropology even before the Civil War. During the American Revolution, Dr. Joseph Warren was a medical doctor and an officer in the Continental Army. In 1775, he was killed at the Battle of Bunker Hill and his body was buried by the British with that of another American soldier in an unmarked grave. More than a year later the two remains were exhumed. At this point, another important historic figure enters the picture. When he was not riding around at midnight or smithing silver table services for wealthy families, Paul Revere made dentures. In fact, he had made a set of dentures out of "hyppotomus" teeth and silver wire for Dr. Warren. Revere identified his handiwork in the mouth of one of the exhumed bodies and thereby identified Dr. Warren who was later reburied as a hero of the Revolution. The second pre-Civil War case is a civilian case that involved money, power, and some fine old New England families. Dr. George Parkman was a medical doctor who, after retirement, focused his considerable energies on his investments. He rented small houses in the poorer sections of Boston and personally made the rounds collecting rent. Although he begins to sound like a soul mate of the Dickens character Ebenezer Scrooge, Parkman had many good points. He was an important donor to Harvard University and took particular interest in its Massachusetts Medical College. Perhaps it was this interest that led him to lend money to Dr. John White Webster, one of the professors at the college.

Although from a powerful and important family himself, Dr. Webster found that the Harvard salary did not allow him to indulge his expensive tastes. He also had two unmarried daughters to worry about. Within a few years, he was in debt to Dr. Parkman for thousands of dollars. Things began to get ugly when Parkman found out that Webster had used a mineral collection as collateral to another creditor; unfortunately, that same collection was already mortgaged to Parkman. After about 1:00 p.m. on the afternoon of Friday, November 23, 1849, Dr. Parkman was never again seen alive.

When an important man is missing, things happen fast. In this case, the circumstances and the trail seemed to lead to Dr. Webster, who taught anatomy at the college. Having portions of remains around and having to dispose of remains were common practices in his lab. However, the police and the public were shocked to hear that some of the fragments found in an incinerator appeared to belong to the missing Dr. Parkman. With the testimony of Dr. Parkman's dentist and other medical experts, Dr. Webster was convicted of the crime. Before he was hanged, he admitted his guilt and sought both forgiveness and redemption. His body was buried in an unmarked grave, its location known to a few of Webster's close associates, but not to his family for fear that his notoriety would attract ghouls and body snatchers.

As mentioned earlier, forensic anthropology begins to take on a more systematic and rigorous nature with the work of Thomas Dwight. By the end of the nineteenth and the beginning of the twentieth century, however, another important person, George A. Dorsey, appeared on the scene. In many ways George Dorsey represented the best of the early field of anthropology. He conducted ethnographic fieldwork among various Plains Indian tribes before 1900 and published his work through the Field Museum of Natural History in Chicago; his early descriptions are still valued today. Dorsey believed in popularizing anthropology and wrote a number of books that made anthropology intelligible and interesting to the public. He could conduct research and make it interesting to nonspecialists. George Dorsey's impact on anthropological research was broad and significant. He was a strong believer in writing for nonspecialists as well as for other researchers, as we are trying to do with this book.

Introduction

In addition to his academic anthropology, George Dorsey was involved in investigating a number of criminal cases in Chicago; the most famous was the Luetgert case (Loerzel 2003). Luetgert, a sausage maker, decided to dispose of his troublesome wife in one of the sausage vats. He nearly succeeded; however, it appears that attention to detail and neatness were not two of Luetgert's strong points. In the bottom of a vat from which caustic fumes rose, investigators found small pieces of bone as well as Mrs. Luetgert's wedding ring. Although medical specialists said that none of the bones was identifiable as human, Dr. Dorsey convinced the jury that they were. His statement marks the first time that the testimony of a physical anthropologist was given more weight than that of a medical doctor. Luetgert was eventually convicted of murdering his wife. Interestingly, this was Dorsey's last case; within a few years, he left anthropology altogether and went into military service during World War I.

During the 1920s, T. W. Todd, an anatomist, was beginning to look at large series of human skeletons and finding regularities in the age changes that occur on various parts of the skeleton. Perhaps his greatest contribution was the recognition that the pubic symphysis goes through regular changes and is an important indicator of age.

Dr. Todd was a teacher of another important contributor to forensic anthropology, Wilton Marion Krogman. His article on the identification of skeletal remains, published in the *FBI Law Enforcement Bulletin*, is the beginning of the modern era in forensic anthropology, according to Stewart. Besides the many people Krogman introduced to and mentored in forensic work, perhaps his most lasting contribution is the book $\dot{\alpha}$ *e Human Skeleton in Forensic Medicine* (Charles C Thomas 1962), the first book to focus on forensic anthropology.

During Krogman's long and productive professional life, he saw forensic anthropology change from a scientific novelty into an important discipline. Researchers in universities and medical schools were developing new information about skeletons and techniques for determining biological characteristics, such as sex, age, stature, and race, and the results were being applied in both civilian and military settings.

World War II was responsible for the next great advance in forensic knowledge. Sadly, like all forensic work, it was a response to a great need. In both the European and Pacific theaters of the war many soldiers were dying and, at times, their bodies were not immediately recoverable. In the Pacific, because of the heat and humidity, bodies could be reduced to skeletons in days rather than weeks or months. In 1947, the U.S. Army opened the first Central Identification Laboratory (CIL) at a military mortuary facility in Hawaii. Dr. Charles Snow from the University of Kentucky was the army's first "physical" anthropologist as the term "forensic" anthropologist had not yet come into use.

Eventually, Dr. Mildred Trotter, Professor of Gross Anatomy at Washington University in St. Louis, also went to the CIL facility in Hawaii. Like Snow, she was interested not just in identifying the military dead, but also in using the experience to gain greater knowledge of the human skeleton, patterns of age change, and postmortem changes in the body due to decomposition. Trotter, in particular, recognized that in addition to serving her country by helping to identify the war dead, she also needed to use this extraordinary opportunity to examine large numbers of skeletons from the military sector to develop better methods of analysis for future generations. The work of these fine scholars is still used today. They began asking the questions that present day forensic anthropologists are still researching.

During the Korean War, employing physical anthropologists to identify the war dead was no longer an experiment, but a standard. At various times, throughout the war and after, T. Dale Stewart, Thomas W. McKern, Ellis Kerley, and Charles P. Warren worked as physical anthropologists for the army. The most valuable anthropological result of this work was McKern and Stewart's "Skeletal Age Changes in Young American Males." This important work is still a standard and has led to the development of many additional researches into skeletal changes associated with age, sex, and race.

Following the Korean War, Stewart returned to his post at the Smithsonian and was active in forensic and archaeological research for the rest of his professional career. McKern returned to teaching. Much later, both Kerley and Warren returned to government service as a result of the Vietnam War. Warren had been in the University of the Philippines in 1950 and 1951 on a Fulbright scholarship when he was called to come to Japan. Previously, he had received a BS degree in zoology from Northwestern University and was the Big Ten's first African American varsity quarterback. Before going to the Philippines, he received an MA in anthropology at Indiana University. Warren served as a physical anthropologist in Japan until 1955 and then returned to Chicago to teach at the Navy Pier campus, which eventually was renamed the University of Illinois at Chicago and was moved to another part of the city. Chuck Warren moved with the university as part of the anthropology faculty. At the time of his death, he had more years of service to the university than any other anthropology faculty member. From 1973 to 1975, Warren was on leave from the university while again working as a physical anthropologist at the U.S. Army CIL in Thailand. Warren's contribution to research includes work on the effects of tropical plant growth as an agent of decomposition and study of the social dynamics of the CIL.

Ellis Kerley returned to university teaching after his stint in Korea. For many years, he conducted research in human osteology using both forensic and archaeologically recovered samples. One of his most important contributions was developing the technique of osteon counting to determine age (see Chapter 8 for more about this). In 1976, the U.S. Army CIL moved from Thailand to Hawaii. In 1987, Kerley returned to the CIL and became the chief of the Anthropology Laboratory. He retired in 1991.

Overlapping the time of Warren and Kerley were two other anthropologists. Tadao Furue worked for the U.S. Army in Japan and served as physical anthropologist from the mid-1950s until 1977, at which time he and his family immigrated to Hawaii where Furue became the CIL anthropologist. Furue experimented with many identification techniques. One of the most promising was the craniofacial superimposition technique (see Chapter 8 for more information). Tadao Furue served the U.S. government as an anthropologist until his death in 1988.

In 1975 and 1976, one of the authors of this book, Bob Pickering, was the physical anthropologist at the CIL in Thailand and during its transition to Hawaii. After his one-year tour of duty, Pickering went to Northwestern, finished the PhD program in physical anthropology in 1984, and has been consulting in forensic work since that time.

Today, the U.S. Army CIL fields the largest forensic team in the world. In addition to the military recovery and support staff, there are *30* physical anthropologists and *3* odontologists who work together to recover and identify remains not only from Southeast Asia, but also from the Persian Gulf, Afghanistan, Korea, and various sites of World War II battles. The mission of the CIL also includes the recovery and analysis of recent military disasters, such as the Gander Mountain plane crash. Over the years, CIL has become one of the premier forensic facilities in the world.

As can be seen from the preceding discussion, the American military has recognized the importance of physical anthropology to the identification of human remains for more than half a century. In the civilian sector, however, formal recognition is not so old. Before 1971, Wilton Krogman was the only member of the anthropology section of the American Academy of Forensic Sciences (AAFS), an organization of professional forensic specialists. In 1972, the physical anthropology section of the academy was founded. In 1977, the American Board of Forensic Anthropology (ABFA), Inc., was founded to provide professional certification for those individuals who complete the requirements. This board is equivalent to the various professional organizations that certify medical specialists. The growth of the AAFS anthropology section and the founding of the ABFA signify the increasing recognition that anthropology is an integral specialty within the forensic sciences.

"Some Bones Have Been Found"

All of us with responsibility for investigating death scenes have developed a standard procedure to ensure that our investigation is thorough and complete. We have perfected this technique through experience and training and try to follow it on every case.

There is one circumstance where that standard approach does not always meet our needs. This happens when we encounter a bunch of bones or a decomposing carcass rather than the expected recently dead body. Most of us rarely encounter this problem and most of us lack training in recovery of skeletal remains. Because of that we cannot rely on our standard procedure and, worse, our investigation runs the risk of being compromised.

Badly decomposed remains have lost several of the components that we rely on for identification, such as facial features, fingerprints, and body weight. Fully skeletonized remains have lost eye and hair color. Disarticulated remains make estimation of stature difficult. Burned remains make everything seem impossible.

A number of other things complicate our investigation, some under our control but most are not. Things that you cannot control include destruction of the remains by the perpetrator, animals, or time. Lack of personal effects or artifacts and absence of any unique skeletal characteristic make identification of the subject difficult, if not impossible.

Loss of these components makes the question of who this person was and when and how he or she died more difficult to answer. This is the time when we may need some outside help to find those answers.

Regardless of the state in which the remains are found, the one thing you do control, and the element that may have the greatest effect on your ability to solve this puzzle, is how you conduct your investigation of who this person is and how death occurred. There is a right way and a wrong way to do things. This chapter describes two scenarios that demonstrate these two ways.

Setting the Scene

"Hello Sheriff, this is John Brown and I think I just found a body. I was out hunting and I came across what looks like a human skeleton in the woods."

Great, what do you do now? Well, this is hunting season and chances are this is not an April Fool's joke. Your first step is to contact someone from the coroner's office to go with you to meet John Brown and have a look at this body.

John Brown is right, this looks like a human skeleton to you, too. So what's your next step? It is November, it is 6:00 p.m., there's snow on the ground, and the temperature is 20°F. If you're smart, you won't make the same mistake one coroner did with his first skeletal remains case.

Scenario One

It was a Sunday night and the dispatcher called to report the discovery of a body on the side of the mountain south of town. The rest of the scenario was the same: night, snow, and cold. A couple of sheriff's deputies, an emergency medical technician (EMT), and the coroner accompanied the reporting party to the scene, which was about a quarter of a mile off a county road. It was a body of a white male, dressed in khaki army surplus clothes lying on a rocky ledge next to a large pine tree. They could see the body was male as it had a red beard, but that was about all they could tell. The body had been there for some time and birds and animals had done their work. The eyes were gone along with all the abdominal organs. The skin of the exposed hands and bare feet was decomposed past the point at which fingerprinting was possible. Because the body was lying on a south-facing slope, the sun had desiccated the skin of the face to the point that it appeared mummified.

So what did they do? They used their flashlights to look around and discovered an old knapsack, a few canned food items, a pair of hiking boots with socks, and an old blanket stored under the low-hanging limbs of the pine tree. It was obvious that the man had been camping there for a while. Then, they made their first serious error by putting the body in a body bag, heading back to town, and transporting the body to the morgue. They did one thing right though—they ordered an autopsy. But did they do anything else right that night? Did they take photos? Did they really examine the scene with the body in place to see if they could figure out what happened? Did a scene investigation give them any clues about who this man was? No, it was cold, it was dark, they had other plans. They hustled the body away before a real investigation could be done. Why? Was the body going to get up and leave town that night? Was someone going to steal it? Not likely. They disobeyed the first rule of forensic investigation: *Do not move the body until your investigation is complete*. This situation, as all cases of discovered skeletal remains, required a full forensic investigation. This was a homicide until proven otherwise. There were many unanswered questions. Who was this man? How did he get here? How long had he been here? How did he die?

At the morgue they searched the body and clothing and found nothing helpful. There was no identification, no wallet, and just a few coins in the pants pocket. He wore no jewelry. There were no name tags in the clothing. An inventory of the body did not reveal any external evidence of gunshot or stab wounds and no signs of major skull trauma. They had to wait for a formal autopsy report to see if they could learn the cause of death.

The next day they returned to the scene to collect the remaining belongings and to search the area for other clues. The knapsack gave no information. There were no letters with a name. The other clothing had no name tags. The hiking shoes were worn and of a common type. Nothing was found that offered a clue to this man's identity.

The autopsy gave more information: the man's age was estimated to be about 40 years old, he was approximately 6 feet tall, and probably weighed about 150 pounds. That was the best possible estimate because of the advanced decomposition. What was his eye color? Unknown; they were gone. The pathologist's estimate of the time of death was several weeks earlier based on the soft tissue preservation and the winter conditions present at the site. The fact that the body was lying on a rocky ledge with full daily sun exposure made that estimate inexact. The dental exam revealed a full set of teeth with some fillings. That gave hope that information existed somewhere that would identify this man.

X-rays showed no evidence of long bone fractures. No bullet fragments were found on x-ray and there was no evidence of chest wounds found on autopsy. There was a small, 0.5-inch laceration on the back of the scalp. X-rays of the skull revealed a linear fracture in the occiput. Had this man been struck on the head and murdered? That was not probable. A blow on the head from a blunt instrument that kills someone produces a skull fracture similar to what you see when you crack a hard-boiled egg. The point of impact is usually crushed in and fracture lines radiate from that impact point in all directions. A linear skull fracture is usually caused by the body falling with the head hitting a hard surface. The pathologist did not think that his skull fracture was enough to kill this man. So what was the cause of death? The best they could come up with was a probable cause. It looked as if he had fallen and struck his head hard enough to knock himself unconscious. As he was lightly dressed, lying outside in the mountains in the winter, the probable cause of death was hypothermia; the manner of death was accidental, not a homicide or suicide.

With that information the investigation continued. Interviews in town asked if any one had seen a 6-foot, 150-pound, bearded, redheaded white male

about 40 years old dressed in army-surplus khaki clothing in the past few weeks. One of the clerks at the local market vaguely remembered someone of that description buying food in the past but had no idea who he might be. No one else had any recollection of anyone of that description. Dental x-rays were shown to the 18 dentists in the surrounding area; there was no match. There were no missing persons reports that matched the man's description. One of the nearby counties had been searching for a missing hunter for several weeks, but this man did not fit their missing man's description.

What did they know? They had an unidentified man who had probably died of hypothermia several weeks ago. There were many questions they were unable to answer. What were the circumstances that led to his death? Had he been alone? Was there any evidence that someone else had been with him? They certainly could not answer that. They had trampled all over the scene in the dark peering under the tree with flashlights and removing the body. Any tracks that might have been present had been totally obscured by their conduct. Had he been stabbed in the abdomen by some unknown assailant? No one could tell that because the abdominal organs were absent. Was there any sign of blood on the ground? As a matter of fact there was a small amount. After they learned that there was a small scalp laceration they went back to the scene and found some blood on a small rock that appeared to be where they thought his head was lying when he was discovered, but they didn't know this for sure because they had moved him in the dark.

This was a straightforward case of discovered remains of a recently deceased man. They could guess that he was a lone transient who had hiked to the site to set up a campsite for the night. Moisture on the rocks probably caused him to slip and fall, striking his head hard enough to render him unconscious. Lying there unconscious in the cold produced hypothermia and death. They knew a good bit about him: height, probable weight, age, clothing, dental records, and approximate date of death, but they were still unable to identify him.

Scenario Two

Let's return to the first case of John Brown's body. This time let's review the recovery as it should be conducted. You begin securing the site for the night, then wait until morning and return with a full team to do your investigation. Who do you want on your team? The most experienced investigators from both local law enforcement and the coroner's office make the best team. Although this case will arouse much interest in town, you don't want the press as this is still a possible homicide investigation. Limit the number of people at the scene. This is an investigation, not a spectator sport. The more extraneous people there are at the scene, the more likely that someone will

walk over and obscure or destroy some piece of evidence that is crucial to your investigation.

Before you start a more detailed examination, your first step should be to photograph the scene with the body in place and to make a map to record location details. If you end up in court, your investigation is only as good as your records so make sure they are complete.

Next, get detailed photos of the body. It is evident that you have a major problem. Although this is a full skeleton, it is just that; your subject is completely skeletonized. There is no tissue on the body, no hair, nothing to indicate race or sex, and nothing to give you a hint about how long this body may have been here.

This is the time when you had better have a plan for how you are going to proceed. Because the skeletal remains can give no additional help, you will have to look elsewhere for any information that might help you resolve this situation. The first step is to search the surrounding area. It would be helpful to know that there are no other bodies lying around. Is there anything else in the area that might be helpful? An abandoned vehicle, luggage, boxes anything out of the ordinary might provide clues. It is unlikely that tracks in the area are going to be helpful as it appears that this body has been here for a long time. Unfortunately, there does not appear to be anything unusual in these woods.

After the area search is complete, it is time to look at the area immediately around the body. What are you going to look for? You would look for artifacts or anything that would not naturally occur here. You're lucky and find some bits of clothing and some decaying shoes. It looks as if the subject was wearing denim pants and a flannel shirt. The shoes seem to be remnants of hunting boots. Although not certain, these clues increase the odds that this subject was a male. More men than women hunt.

That pretty much exhausts what you can learn from the skeleton at the site. Because you photographed the body from all angles earlier, now you take detailed photos of each body section before removing any portion. Next, you collect all the bones, making certain that you label each individual bone as you bag it. All of the bones, even the smallest one, may give an expert a clue about this death. Did you find the hyoid? If that is intact, you can be fairly certain that your subject was not choked to death. Did you find all the small bones of the hands and feet? Has something carried them off? Remember, not all scavengers are ground dwellers. Bird nests in the area should be checked for evidence of human hair or even pieces of jewelry that might have been with the body.

After the bones are removed, it is time to sift the ground under and around the skeleton. Look for any signs of bug debris; they could help make a determination of time since death. Sift all the dirt through a ½-inch mesh screen. Again, you are lucky as there are some coins partly buried in the dirt

next to the subject's hip. The latest coin is dated 2001. You know this is not a discovery of an ancient Native American. This subject was alive in 2001. You still don't know how or exactly when this person died. Here's a metal button that has Levi Strauss and Co. printed on it. That confirms your find of denim jeans. More sifting turns up two bullets. Your weapons expert identifies them as .30-30 bullets. Does that mean your subject has been shot? Maybe, but people have been hunting in these woods for years. All these finds are photographed, recorded, tagged, and bagged. Collect *everything* you find at the scene. If it turns out to be unimportant when it is examined in the lab, you can throw it away without causing any problems. The problem arises when you ignore something at the scene that may be important. Going back and finding it later may be impossible.

What do you know so far? You have skeletal remains of a subject, possibly male, that died sometime in 2001 or after and who may have been shot. Is there anything else you can learn at the site? Probably not. You have done your part thoroughly and that is about all you can do. You are going to need professional help to tell you more about this skeleton. Your medical examiner will look at the skeleton but will probably need to call in a forensic anthropologist to help unravel your problem. What can this person tell you? The anthropologist will be able to provide you with the subject's sex, an age in a fairly limited range, the stature, and race or ethnicity. That will help you narrow the investigation as you search missing person's records. A forensic anthropologist also may be able to identify skeletal damage caused by a knife or bullet; information that is essential for determining cause and manner of death.

In this situation, the initial investigation of John Brown's body was straightforward. But what if you had found just a few scattered bones at the scene? How should you handle that situation? Are you or anyone in your department expert in identifying bones? Are you sure these bones are human? Do you know if you have a complete skeleton scattered around, or just a part of a skeleton? Worse, do you have parts of several skeletons? If it is just part of a skeleton, were these bones dug up by animals with the rest of the skeleton in a grave near by? Could you find the grave? Or did some homicidal fiend dismember another person and scatter different body parts all over the county? Are you able to recognize cremated remains? If you are smart, you will protect the scene and go for help. The most expert help in a situation like this is a forensic anthropologist—someone experienced in finding and examining skeletal remains that may form part of a crime scene.

Nine Key Points to Remember When Skeletal Remains Are Discovered

- 1. Do a full investigation; this is a homicide until proven otherwise.
- 2. Establish a plan before you begin.
- 3. Get your key people to the scene for the investigation.
- 4. Do not move the remains until you have completed a thorough investigation; there is no rush.
- 5. Search the area for all artifacts and clues.
- 6. Collect and tag everything—all the bones and all objects.
- 7. Sift the ground under and around the remains.
- 8. Make sure your field notes and records, including photographs and mapping, are complete and accurate; your final report depends on it.
- 9. Get expert help if you still have unanswered questions.

What the Forensic
Anthropologist Can and
Cannot Do3Image: Constraint of the second s

Finding a Forensic Anthropologist

The forensic anthropologist is one of the specialists who can greatly contribute to the recovery and analysis of evidence in a case. At minimum, the forensic anthropologist can determine the major biological characteristics, such as age, sex, stature, and possibly race or ethnicity of a skeletonized, human remains. However, in a wide range of cases, forensic anthropologists often can do much more than collect evidence. Because of their training, forensic anthropologists may help reconstruct the events that led to the crime scene and may provide a sharply focused image of the deceased. The first step toward taking advantage of the anthropologist's abilities is to find one and begin developing a working relationship before the first case.

The following scenario is fictitious; unfortunately, it also is rather common. It typifies the kind of misunderstanding that can occur without finding a consulting anthropologist before you actually need one.

Some bones are found out in the woods. The medicolegal officer thinks the bones are probably human, but doesn't know for certain. The officer takes the bones to the nearest college campus and asks for someone who knows about bones. Once the contact is made, the officer brings the bag of bones over to the "professor" and says, "Well, Doc, tell me all you can." After ascertaining that there are no photos or field notes, the professor rather anxiously peers into the bag of dirty broken bones and says, "I'll get back to you in a few weeks." The professor is thinking: "These guys don't know what they're doing! They cannot even tell me if the bones were in anatomical position. I don't have any time until the end of the semester. Oh well, I will put in an hour or two and tell them something. After all it's *just* a forensic case; it's not real research." Meanwhile the forensic investigator is thinking: "This guy doesn't know what he's doing! What does he mean, he'll get back to me in a couple of weeks? Doesn't he realize this case has to be resolved? This is a forensic case, not some crazy research project!"

Clearly, this kind of interaction is neither satisfying to either party nor is it likely to produce the best result. Unfortunately, virtually every forensic anthropologist and probably most medicolegal officers have a similar story. It is based on a number of faulty assumptions on both sides. First, not all physical anthropologists, and very few archaeologists, are trained as forensic anthropologists. Because of that lack of forensic perspective, the professor may not understand the importance of time in a forensic case. Without sufficient background information, the anthropologist's report may either be incomplete or too tentative. Conversely, a professor trained as an osteologist may provide an abundance of descriptive detail that is unreadable and unwanted by the investigating officer. Two assumptions, both faulty, are commonly found among investigators: either they think that the professor can determine only a few biological traits, such as age, sex, and height, or they expect that the anthropologist can determine eye color, state and county of birth, and possibly religious preference. Both of these assumptions miss the mark. Forensic anthropologists can interpret the data available. The more data, the better the interpretation. As is true when people from different fields work on the same project, communication and a common understanding are critical to success.

In recent years, the amazing interest in television shows and mystery books on medicolegal subjects has raised the expectations of the public for investigators to have a broad mastery of skills and the ability to solve cases in 30 minutes (including commercials). Sometimes called the "CSI effect," these expectations occasionally influence real investigations and even trials. Having a forensic anthropologist on the case may not solve the problem. However, the public or the media may expect anthropological involvement in any case that revolves around skeletal remains

Physical Anthropology/Forensic Anthropology

A **forensic anthropologist** is a specialist in recovering and identifying human remains. As a college undergraduate, this person may have come through any one of a number of disciplines including anthropology, archaeology, criminalistics, or premedicine. These individuals have had graduate training in human osteology, recovery techniques, and the analysis of human remains. Although different forensic anthropologists have their own research interests, all should be able to help the forensic investigator recover, analyze, and identify remains. A professional forensic anthropologist should be a member of the American Academy of Forensic Sciences (AAFS), Anthropology Section and may be certified by the American Board of Forensic Anthropology (ABFS).

A physical anthropologist studies humans as biological beings. The range of topics within this seemingly simple statement is enormous. Some physical anthropologists may focus on the morphology (size and shape) of the fossilized ancestors of modern humans or on the biology and behavior of other primates, such as chimps, gorillas, or macaques. Among the physical anthropologists who study modern humans, the subjects may range from the study of high altitude adaptations in various parts of the world to concepts of health and sickness in different cultures. Others focus more precisely on nutrition of infants and how different models of child care affect newborns. Not all physical anthropologists study human bones, just as not all medical doctors are forensic pathologists. Although many forensic anthropologists begin as physical anthropologists and may continue to conduct research or teach in other areas of anthropology, the forensic investigator should not assume that any physical anthropologist is also a forensic specialist.

An **archaeologist** is an anthropologist who studies ancient cultures and people. Although some archaeologists are trained in human osteology, most are not. An archaeologist can certainly be helpful in recovering a buried remains; however, that person may not be familiar with the kinds of questions that are important in a forensic investigation.

Anthropology is the study of human beings and their cultures. All the above specialties are part of the discipline of anthropology, which also includes linguistics, cultural anthropology, and other fields that normally are not directly relevant to forensic cases.

What the Forensic Anthropologist Can Do

Forensic anthropologists can help you recover and analyze human remains, particularly those that are decomposed or skeletonized, in a rapid, efficient manner. The training of forensic anthropologists allows them to recover skeletons quickly. Besides rapid recovery, their training enables them to glean information from the site that may be of value in later analysis. Anthropologists

can also help reconstruct previous events that are related to the deceased, as well as natural and intentional changes to the body and its surroundings at the place of discovery. Once recovered, the forensic anthropologist can determine many of the biological characteristics of a skeleton that are needed to identify the deceased. Finally, the anthropologist will find any relevant clues on the bones and teeth that may be related to cause of death.

Perhaps the first question to be asked by the medicolegal officer is: "How can a forensic anthropologist help me?" To some extent, that answer is defined by the case and by the specific training and experience of the forensic anthropologist. However, it is possible to outline the kinds of cases in which anthropologists have been helpful.

To make a gross generalization, there are four scenarios (Figure 1) in which human remains require examination:

- 1. Complete remains with no or minimal decomposition
- 2. Decomposing remains
- 3. Skeletonized remains
- 4. Remains altered by extraordinary conditions, such as fire, dismemberment, high-impact trauma, or any one of many natural or artificial methods

In each scenario, the goal is to determine the identity of the person and to reconstruct the events surrounding his or her death. The less complete and more disturbed the remains, the more likely that a forensic anthropologist can and should be called to assist in recovery and examination (Figure 1).

Each of these scenarios can be divided into phases of activity. Traditionally, the forensic anthropologist was primarily involved with the last phase—examination. However, it is probable that the forensic anthropologist can aid in earlier phases, such as the discovery and recovery phases. Discovery includes all of the work done up to the point at which the actual remains or gravesite is found. The recovery phase includes the work of removing the remains to the laboratory facility. In the lab, the formal examination or last phase begins.

The forensic goal, regardless of body condition or phase of investigatory activity, is to identify the remains and to determine the circumstances, of the unexplained death. Ascertaining major biological characteristics, such as age, sex, race/ethnicity, and stature, are often the first pieces of data that help focus the investigation on specific group characteristics. Individual biological characteristics, such as pattern of dental restoration, evidence of previous trauma and medical conditions, or unusual biological characteristics, focus the search within a specific age/sex/race–ethnicity group. The

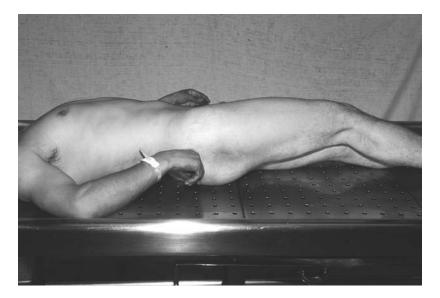

(A)

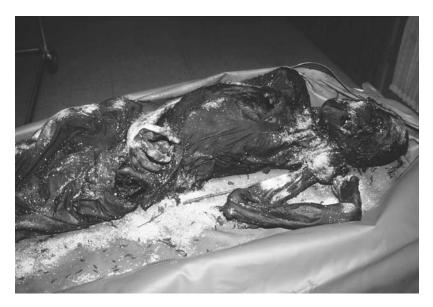

(B)

Figure 1 Four conditions of remains. The greater the decomposition, the more often a forensic anthropologist is called in the case. (A) Complete remains, (B) decomposing remains, (C) skeletal remains, and (D) cremated remains. (Photos courtesy of R. B. Pickering.)

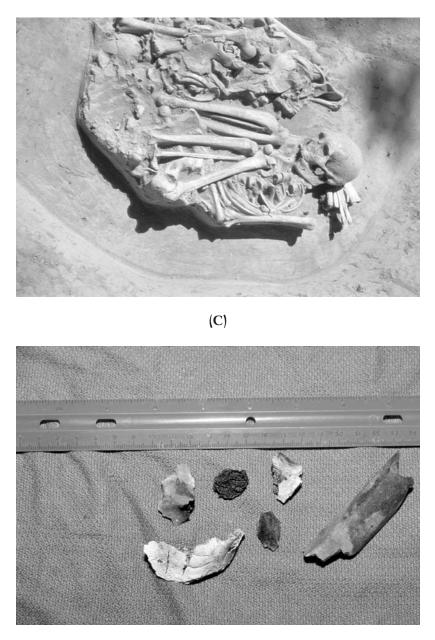

(D)

Figure 1 (continued)

forensic anthropologist can identify and determine these characteristics. Examining small structures on the skeleton and determining what they mean is the anthropologist's key contribution to forensic investigation. For example, small changes at joints, such as the knee and elbow, may indicate

to the anthropologist that the person has suffered a particular type of injury in the past. A small bump on a bone may indicate the site of a well-healed fracture (Figure 2). An empty tooth socket might indicate either a tooth lost before death or during the recovery. Evidence of healing separates the two. In summary, the forensic anthropologist can determine what on the skeleton is normal or what is abnormal, and which characteristics are of forensic significance and which ones are not.

Just as important as the biological characteristics of the remains is identifying the circumstances leading to the discovery of the remains and determining what has happened to the remains since death occurred. For example, whether or not the body was moved, time since death, and indications of trauma that might have occurred before, at the time of, or after death are all critical elements that the forensic anthropologist often can provide in forensic cases.

When a remains is complete, determining sex, race/ethnicity, and stature can be done without great difficulty. The soft tissue provides the answers. In addition, tattoos, hair color and style, evidence of past surgery, or dental modifications provide individualizing characteristics that help identify remains. If the soft tissues and organs are intact, their analysis can reveal the kinds of information which may contribute to determination of the cause of, and events surrounding, death. Most often, the complete remains is examined by the medical examiner and pathologist. These cases are routine and the anthropologist is seldom involved.

However, the physical anthropologist may have a role to play on some occasions. An example comes from a rural county near an urban center where bodies of homicide victims often were dumped. The body of an adult, African American man was recovered from the side of the road. The unusual circumstance of this case was that the head, hands, and feet had been severed from the body. Determining the "group characteristics" of sex and ethnicity was clear. Even determining the general age category was easy. Body size and body hair development clearly indicated that the person was a young adult. However, determining a more precise age range within the adult category required further examination. The severing removed the individualizing characteristics offered by the fingerprints and the head, perhaps the two most important portions in identifying intact remains. Without these portions, the anthropologist was asked to examine radiographs of the body to help refine the age estimate and to look for potentially identifying characteristics on the bones that might be significant, or that might likely have been recorded on medical x-rays (Figure 3). The anthropologist was asked to help determine the height of the headless and footless corpse. In addition, a detailed examination by the anthropologist of the severed ends of the neck and limbs made it possible to determine the type of cutting instrument used and the direction from which the cutting blows were delivered.

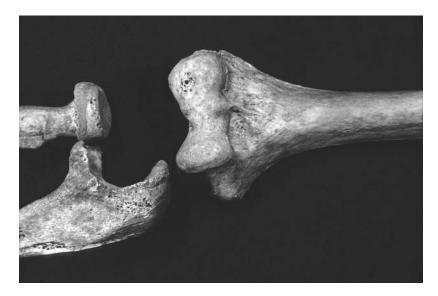

(A)

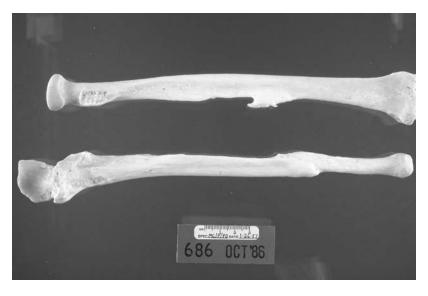

(B)

Figure 2 (A) An arthritic elbow joint shows change at the joint surfaces. (B) A healed fracture can be seen on the shafts of the radius and ulna. (Photos courtesy of R. B. Pickering.)

Decomposing remains present a more difficult situation for recovery and analysis. A medical examiner or pathologist should examine these remains. However, if the organs and other soft tissues are sufficiently deteriorated, determining the condition of the organs, identifying soft tissue trauma, or

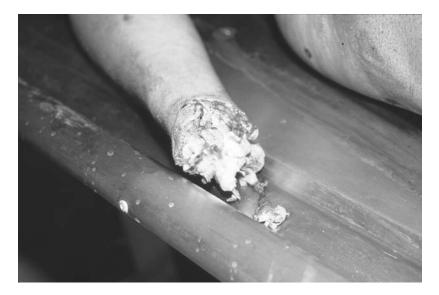

Figure 3 Detail of a corpse from which the hands, feet, and head had been severed. (Photo courtesy of R. B. Pickering.)

finding toxicological evidence may be impossible or nearly so. In such cases, a slightly different team of specialists should be consulted. In addition to the forensic pathologist, a forensic anthropologist, a radiologist, and a forensic entomologist all may contribute important insights.

Remains in the process of decomposing give off offensive odors and are unpleasant to handle. For that reason, recovery and examination are difficult and may not be done in the detail they deserve. Yet, professional standards require that a systematic and complete examination must be conducted because what seems apparent at first view may not hold true on closer inspection.

Take, for instance, two actual cases in which the remains displayed 50 to 75 percent soft tissue decomposition, yet at first inspection the skeletons appeared to be complete. On conducting a decidedly unpleasant yet necessary bone-by-bone inventory, it became clear that some elements of these remains were missing or had been altered. The decomposing tissue still adhering to the bones obscured important evidence. The inventory determined that the hyoid, a few phalanges, and at least one vertebra were missing. The missing hyoid could have been crucial evidence in both cases because homicide was a strong possibility. Because the recovery had been incomplete, a team including the anthropologist returned to the recovery site and within a few minutes the missing elements were recovered (Figure 4). In one case, the hyoid was intact, but the ossified thyroid cartilage was fractured (Figure 5). This finding was important for two reasons. First, ossified thyroid cartilage, while not rare, is unusual. It is not part of the skeleton as it is ossified connective tissue

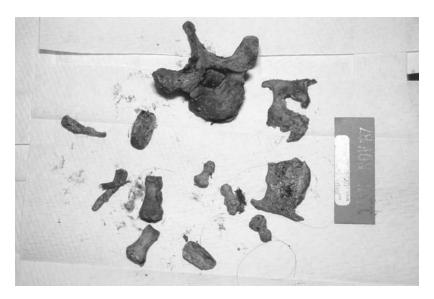

Figure 4 Remains found in a "second recovery" after investigators had left the scene. (Photo courtesy of R. B. Pickering.)



Figure 5 A fractured ossified thyroid cartilage found after the initial recovery. Determining if the break was peri- or postmortem is crucial evidence. (Photo courtesy of R. B. Pickering.)

not bone. Second, the cartilage was, in fact, fractured while the hyoid was not. This finding usually indicates compression of the throat and strangulation. However, because this and other elements were not found the first time, and because the site had been left unsecured for more than 24 hours, the significance of the fractured thyroid cartilage as evidence was questionable. There were conflicting indications whether the break was perimortem or postmortem. In addition, the investigators said that because the bones were found after the initial recovery, they did not think the evidence would be admissible in court.

Fully skeletonized remains do not present soft tissue or organs that can be examined by pathologists. Forensic anthropologists are most likely to be used in this scenario. Forensic odontologists who specialize in identifying and analyzing the teeth and surrounding dental structures also may contribute expertise to this type of case.

In the scenario where remains are severely traumatized or otherwise altered, forensic anthropologists may also be valuable assets to the identification team. For more than three decades, forensic anthropologists have routinely helped in the recovery and analysis of civilian and military air crashes. In the early 1970s, forensic anthropologist Charles P. Warren, on staff at the U.S. Army Central Identification Laboratory (CIL) in Thailand, served a crucial role in the examination of a flight of orphans killed during the evacuation of Viet Nam. Two major factors affected the work in this case. First, the crash itself caused tremendous dismemberment, commingling, and destruction of body parts. Second, virtually all occupants were children of a similar age and ethnic affiliation. This sad case points to one more task often assumed by forensic anthropologists in mass disaster cases. In addition to identification and determination of cause of death, the need to separate commingled remains and to consolidate them into individuals is crucial.

Commingling of decomposing or skeletal remains creates one of the most difficult problems faced by an identification team. The goal in such cases is to determine how many persons are represented by the remains and then to consolidate the body parts into individuals. When fire and/or explosion severely traumatizes the remains, many details may be obscured. The situation represented by the planeload of young refugees had the additional problem of many individuals of about the same age killed and traumatically dismembered at the site. Commingling requires a team of specialists for recovery, identification, and data organization to make sure that no information is lost or misattributed.

As the investigator or medicolegal officer, you try to solve cases, determine causes of death, and identify remains. The preceding discussion should make it clear that a forensic anthropologist can make valuable contributions in each of the four scenarios identified at the beginning of this section. Finding a forensic anthropologist and developing a good working relationship increases your ability to solve cases. Once you have decided to work with a forensic anthropologist, finding a person with academic training and field experience is crucial. Forensic anthropology is an unusual specialty that requires much training and experience. As the medicolegal officer, you need to be certain that you have the right people on your team. Taking a few courses in physical anthropology or watching the recovery of a body is insufficient training to call yourself a forensic anthropologist.

How to Find a Forensic Anthropologist

Within the forensic field, there is one principal organization to which forensic anthropologists are likely to belong—the AAFS, Anthropology Section. In addition, a person may belong to regional or international forensic organizations and may be a diplomate of the ABFA. Your interview process could be shortened by asking about these credentials, first. However, not every jurisdiction has a forensic anthropologist who is a member of these organizations. Therefore, it is still important for the investigator to determine the level of training and experience held by any potential anthropological consultant.

Determining if there is a bona fide forensic anthropologist in your jurisdiction can be accomplished by calling the office of the AAFS (719-636-1100; http://www.aafs.org) in Colorado Springs, Colorado, and asking about the location of members in your state or region. At the end of 2006, there were 75 fellows and active members of the Anthropology Section, but they are not evenly distributed over the country: they are concentrated at the U.S. Army CIL in Hawaii, at the University of Tennessee, and in Washington, D.C. Only Kentucky has a state forensic anthropologist, and in some states there are no forensic anthropologists at all (Figure 6).

To reap the maximum benefit from working with a forensic anthropologist, there are some basic questions that you should ask a potential consultant. The answers you receive can help you select a well-qualified forensic anthropologist.

In some sense, the questions are the same kind that you would ask any potential expert regarding his or her scientific education and training. However, because of the specialized nature of forensic anthropology, actual case experience is a primary consideration. In terms of education, it is virtually impossible to get the training needed in a four-year bachelor's program at any university. A master's degree in anthropology is the minimum that one should expect. A master's specialization in forensic anthropology would be ideal and can be obtained at the University of Tennessee. Beyond the master's level, there are ABDs (all but dissertation) and PhDs. At both of these levels, the individual

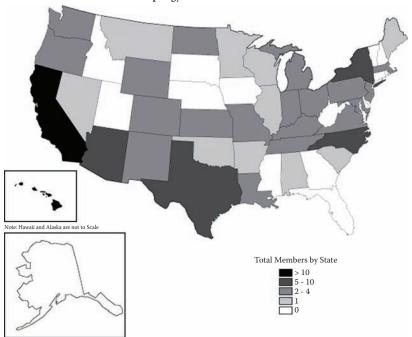

AAFS - Anthropology Section Members and Fellows - 2008

Figure 6 Distribution map of forensic anthropologists who are members of the AAFS in 2008. (Illustration courtesy of R. B. Pickering.)

specializes in some aspect of human anatomy or osteology, bioanthropology, or paleopathology. It is important to remember that not all physical anthropologists work with humans and not all human-oriented anthropologists work with bones. People in other anthropological specialties, such as archaeology and even cultural anthropology, may be helpful on some topics, such as how to excavate a site, how to differentiate animal from human bones, or how to identify clothing or jewelry from another country. As helpful as they are, these specialists will not be able to provide the detailed skeletal observations that you need, the kind that can be done by a forensic anthropologist.

As part of the interview process, you should determine the kinds and levels of the candidate's training and experience. For example, has the person participated in any archaeological excavations to learn proper recovery and recording techniques? Archaeological field schools are the best place to gain experience and learn proper excavation and data recording techniques. Has the person participated in one or more field schools? Your candidate should have participated in at least one field school for one season; however, that is an absolute minimum. Did the candidate supervise an excavation? As in most fields, supervising others helps one learn the job. Supervising an excavation adds the organizational and management skills that are valuable on a forensic team. Does the person's experience include directing a laboratory? It is in the laboratory that remains are cleaned, data and samples are organized and documented, and detailed examinations are conducted. Laboratory experience on a field project is an important element of training. Has the person ever written a report on his or her research? A list of publications and/or a sample of the candidate's forensic publications will help you evaluate the candidate's work.

For direct osteological experience, one of the best questions to ask is how many skeletons has the person examined and in what context? Forensic anthropology, like virtually all other forensic specialties, is an applied science. The more skeletal cases examined, the wider the anthropologist's range of experience. Physical anthropologists who work with archaeologically recovered material may have examined hundreds or even thousands of human skeletal remains (Figure 7). They may have seen a wide range of ages of skeletons and degrees of preservation. However, it also may be likely that they have seen skeletons mainly from one small geographic region. Anthropologists who were trained primarily on cadaver or museum collections also may have worked with a large number of skeletons, sometimes from many parts of the world. However, they may not have had direct experience in recovering human remains from the ground.

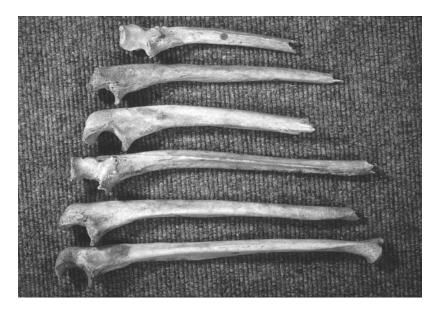

Figure 7 Archaeological sites sometimes yield large numbers of skeletons or portions of human remains. These ulnae were part of an ossuary in which a large number of commingled remains were found. (Photo courtesy of R. B. Pickering.)

The point is that people come into forensic anthropology from a number of different directions. As the medicolegal officer, you need to ascertain the kind and level of experience of the potential consultant. It would be entirely appropriate to ask the potential forensic anthropologist for references, just as you would in a job interview. In fact, you *are* conducting a job interview.

Establishing the Ground Rules

Once you have found a forensic anthropologist and determined that this person's qualifications fit your needs, additional discussion should be started to outline your working relationship. You need to tell the forensic anthropologist what you expect of him or her and the forensic anthropologist needs to tell you what he or she expects of your office. That discussion should include everything from who provides various kinds of equipment, who takes and who may use photographs, fee structure, acceptable response time both at the site and for timely delivery of the report, and general format of reports. Other subjects also may arise, but these are some of the basic points upon which understanding should be reached in advance.

There are no hard and fast rules concerning these aspects of work; however, there are some accepted practices that might be helpful to review. The timing for sharing information is important regardless of the other aspects of the case. For example, forensic anthropologists do not like to know, in advance, the particulars of the person's remains they are examining—even if you are nearly certain that you know the identity of the deceased. Giving anthropologists details about what should be found may bias their results. Anthropologists do, however, want to know about the context of the case if they have not participated in the recovery. Any photos, drawings, videotapes, or other media that were used to record the discovery and recovery should be made available to them. Access to the actual personal effects or pictures of them also should be made available.

The following fictitious conversation, which takes place at the beginning of a recovery of a skeleton, is an example of giving information to the anthropologist before it is needed.

"Well, Doc, we found this skeleton in a well behind the old Smith place. The old man has been missing for about three years. Just disappeared. He was just a month short of his sixtieth, too. Sort of a short, scrawny guy, no more than five foot seven. Skinny, too. By the way, he broke his leg in a farm accident about five years before he died. I talked to the town dentist. He said that if there was a full set of upper and lower dentures, it was ol' man Smith."

Although the investigator thinks he is being helpful by offering all these details, in fact, he is creating a problem for the anthropologist. The anthropologist needs to establish the biological profile of the deceased independently, without preconceptions of what results should be found. Independence allows the anthropologist to work without bias. Equally important, when the anthropologist works independently, the investigator can have more confidence in the accuracy of the findings. Should this kind of case come to court, the independence and lack of bias could be important issues.

As stated previously, anthropologists need to know about the context of the case, in advance. Details of the type of ground cover, whether the remains is partially or completely skeletal, and whether it is on the ground surface or buried help the anthropologist prepare for the recovery and analysis. However, the purported identity and biological characteristics of the deceased should not be discussed in advance of recovery.

Now let's take a more detailed look at the ground rules for working effectively with your forensic anthropologist. To make the most efficient use of everyone's time, the investigator should discuss in advance which supplies and services will be provided by which person or office. For example, you should expect that a forensic anthropologist will provide excavation and recovery tools, such as trowels, brushes, notebooks, tape recorder, and so forth. The following is a list of basic equipment needed at the recovery site by the forensic anthropologist. This list should be considered as the absolute minimum of equipment. Additional digging and screening equipment is usually a good idea. Similarly, recording the data verbally and as images is critical. Therefore, using video equipment, tape recorders, and the like is recommended.

- Short-handled sharpened shovel
- Trowel
- Screen (@18" sq.)—½" mesh
- Screen (@24" sq.)—¼" mesh
- Bamboo picks
- Dental picks
- Graph paper for mapping
- Plumb bob
- Line levels
- String
- Flagging pins
- GPS (Global Positioning System) device
- Compass
- Directional arrow marked off in inches or centimeters
- Two tape measures (20' or 50' lengths)
- Two carpenter's rules
- Pencils and pens with indelible ink

- Paper and plastic bags of different sizes for specimens
- Paper labels for specimen bags
- Film canisters or small jars for small specimens
- Digital camera
- Additional close-up lens (optional)
- Flash attachment

At recovery sites, such as plane crashes or explosions where special or protective gear is needed, the anthropologist will depend on you to provide it. The anthropologist will expect the law enforcement office or coroner to provide site security, people to record and recover nonskeletal evidence, and someone to talk to the news media.

Photographs are an important part of any case file; they are also important for the forensic anthropologist who will use them to record important details of the remains. For example, most anthropologists photograph characteristics on the skeleton that are used in determining age, sex, or other biological characteristics, such as trauma, dental restoration, or other unusual characteristics. These photos provide a long-term record to help the anthropologist remember exactly what the remains revealed. That information is of obvious importance should the forensic anthropologist have to testify in court. In addition, most forensic anthropologists conduct research on forensic topics. Case photos may be used in future research projects. Allowing the forensic anthropologist to take and keep photos is standard practice. Not allowing the forensic anthropologist to photograph remains unnecessarily limits the educational potential of casework. If your office has a staff photographer, that person and the forensic anthropologist should decide who will be responsible for recording specific kinds of data. For example, the staff photographer may do all of the recovery scene shots, evidentiary materials, and general pictures of the remains while the forensic anthropologist photographs details pertinent to the remains themselves.

In addition to photos, the forensic anthropologist may request to cast parts of the remains or to take occasional samples. For example, it may be appropriate to take casts of the dentition or the pubic symphyses. Casts create a tangible record that has value in court, in research, and in the classroom. If taking casts is allowed, a letter of agreement (see sidebar) defining how they may be used is appropriate. For example, having actual casts from known-age and known-sex individuals is useful for teaching future generations of anthropologists and investigators. Taking actual samples of bone may be requested so that additional testing can be conducted. For example, if determining age is not possible by normal visual examination, taking a small section of bone for osteon counting might be requested. Bone samples also might be required for DNA and chemical analysis, or presence of heavy metals or drugs. Permission to keep physical remains must be

Letters of Agreement

Printed here are examples of letters of agreement that you might use as models for letters between your office and consulting forensic anthropologists. However, they are only models. Actual wording should be discussed in advance with the anthropologist and the final letter should be reviewed by your office's legal advisor.

Dear Forensic Anthropologist:

This letter constitutes my permission for you to use photographs of forensic cases on which you consulted for my office. Photos may be used for teaching purposes and as references to past cases. Photos also may be used in professional articles or books. However, the following stipulations apply:

- 1. The name of the deceased cannot be used or published without prior written consent of this office.
- 2. No photos can be published without prior written consent of this office. You should provide one copy of the publication in a timely manner to this office.
- 3. If the photo was taken by a staff photographer, a credit line should appear with the photo. For example, "Photo provided by the Alpha County Coroner's Office."
- 4. This permission does not apply to use of case photos by other persons and cannot be transferred by you to another person.
- 5. Any use of photos from cases in this jurisdiction, beyond training of students and colleagues, which is not specified in this letter, must be approved in writing by this office.

By signing this letter and returning it to me, you signify your agreement with and willingness to abide by the terms of the letter.

Respectfully,

Alpha County Coroner

Forensic Anthropologist

Date:

Date:

Dear Forensic Anthropologist:

This letter constitutes my permission for you to make casts of skeletal specimens from forensic cases on which you consulted for my office. Casts may be used for teaching purposes and as references to past cases. However, the following stipulations apply:

- 1. The process of creating a cast cannot damage or alter any portion of the bone.
- 2. You must provide to me in writing a protocol for how the casts are made. Include a list of all chemicals or materials that will come in contact with the bone and a description of the casting process, including times for each portion of the process.
- 3. You must specify the number of casts made and be able to account for them at all times. Each cast should be labeled with the case number of this office.
- 4. Casts may not be given away, traded, sold, or otherwise dispersed to other individuals.
- 5. If casts are no longer serviceable or if you no longer need them for instructional purposes, all casts should be returned to this office.

By signing this letter and returning it to me, you signify your agreement with and willingness to abide by the terms of the letter.

Respectfully,

Alpha County Coroner

Forensic Anthropologist

Date:

Date:

compatible with all appropriate laws and practices and should be documented in a letter of agreement that ideally is signed prior to the beginning of an investigation.

The fee structure for anthropological services varies by region and individual. However, remember that a forensic anthropologist is a highly trained specialist with many years of academic training. Medical doctors and lawyers are not expected to work for free. You do not expect to work for free and neither should you expect the forensic anthropologist to provide services for free. As usual though, there are exceptions to the rule. For example, many anthropologists, when asked to look at a bone to determine whether or not it is human, do not charge. In most cases they can quickly say that it is or is not human. Although it is not required, having access to a zoological skeletal collection is beneficial. The ability to directly compare the bone or bones in question to bones identified to genus and species in the zoology department's osteology collections (Figure 8) increases the reliability of identification for both the anthropologist and the investigators.

If the bone specimen is identified as human, a search and recovery operation may be required. Usually anthropologists charge an hourly rate for fieldwork and laboratory examination, plus expenses. If the case is large and complex, establishing a weekly or monthly rate may be more appropriate. Fees can scare medicolegal officers, particularly those from rural or otherwise lightly inhabited jurisdictions. As they begin to mentally calculate the potential cost, a picture of an entire year's budget disappearing on one case may come to mind. Although that is a possibility, it is virtually unheard of for forensic anthropologists to refuse to work on a case because of insufficient remuneration. They are professionals and they serve. The terms *professional* and *service* are both important.



Figure 8 All three bones are metatarsal bones of deer. The one in the middle is weathered and the other two are study specimens. (Photo courtesy of Rick Wicker/DMNH.)

The Case Report

The purpose of an anthropologist's report should be stated clearly. The case report records physical observations on the remains, identifies important biological characteristics, identifies and differentiates changes in the remains due to natural and cultural forces, and *provides this information in a meaningful and understandable form to the medicolegal officer in charge.* As part of the preliminary understanding between you and the forensic anthropologist, a report format should be agreed upon. Examples are given at the end of this chapter.

The report is generated by the anthropologist after careful examination, research, and reflection. To a large extent, the complexity of the case will determine how long this process takes. The anthropologist's report should provide the most detailed and precise data that can be provided at the time. However, that does not mean the report cannot be modified. If a statement is unclear, or if the clues that lead to a particular conclusion do not make sense to you, it is reasonable for you to ask for further clarification. If additional technical tests are conducted, that information should be given to the anthropologist for consideration. Any new evidence may require a new look at the anthropologist's findings.

A caution concerning reports: they need to be written, *not verbal*. It is always a bad idea to press the anthropologist for detailed and positive determinations during the recovery phase or the initial parts of the examination phase. Speculation is dangerous for you and the anthropologist. Although any investigator, including anthropologists, makes observations and may be mulling over various ideas while in the field, these are not final results and may change once all the data has been reviewed. Although everyone wants the results as soon as possible, rushing to conclusions does not save time; instead it costs time, effort, and credibility.

The anthropologist's report should provide a succinct determination of results, which can be substantiated by the data. In general, each major biological characteristic should be identified. The anthropologist should state conclusions as clearly and unequivocally as possible. The advice of former commander of the U.S. Army CIL Lt. Colonel Harold Tucker relates: "If you are going to sign your name to a report, say what you need to say clearly. If you cannot support it, don't say it!" However, if a conclusion is tentative, it should be stated in that manner and accepted as such.

At times, the medicolegal officer may ask the forensic anthropologist to address specific points of information such as identifying the probable cause of trauma on a remains or determining the time since death. The report should include a discussion of how each result was reached. However, a full discussion of techniques and the reasoning behind the use of one technique over another may not be helpful; rather, it may confuse and get in the way of the actual results. Additionally, the most useful reports are complete, yet concise. The report should avoid conclusions that cannot be substantiated within the anthropologist's sphere of knowledge. Anthropologists do not know everything, and their written comments should be limited to their expertise. You may damage your case any time you ask for or accept statements from people who are willing to speak on subjects beyond their fields.

Case Report Samples

The following examples of reports are presented to clarify the kind of information best supplied by the forensic anthropologist. The format was developed by the author, Robert Pickering, from more than 20 years of consultation. His format works, but so do others. The first page of the report is a listing of the major biological characteristics and other observations, such as timing of trauma observed on the remains. The information in each category is purposefully brief and, one hopes, clear. The second part of the format provides a more detailed explanation of how each variable was determined.

This report format provides accurate and pertinent information in a manner that is understandable and useful to medical and police investigators. The first page, with its brief biological profile, can be used to start a missing person search and can be released to a wide circle of people who might need to know some of the general aspects of the case. The second part of the form, with its explanations, is useful for the investigators and pathologists who may need more detail. Experience has shown that one format does not serve the purposes of all people involved in death investigations. The format presented here attempts to resolve that problem.

These examples present different kinds of cases. The first is a complete adult skeleton. The forensic anthropologist was brought into the case when the skeleton was already at the medical examiner's office. The second case was a body drastically altered by fire. The forensic anthropologist was called to the site and conducted the recovery with the assistance of coroner's and sheriff's personnel. The third case involved a nearly complete remains. Again, the anthropologist saw it in the lab and did not take part in the recovery. Soft tissue and most organs were generally intact. As you review these examples you will note that although many of the basic procedures of examination did not change, the condition of the remains and amount of data are different. These examples clearly show that the number of characteristics that can be determined does vary with the completeness of the remains.

Summary of Physical Characteristics Case XXX—Sept. 1986

| Sex: | Male |
|--------------------|--|
| Age: | 55–70 years |
| Race: | Caucasoid |
| Height: | 5′5″–5′7″ |
| Handedness: | Right |
| Antemortem trauma: | Numerous facial fractures; three ribs (left); two ribs (right); first metacarpal (right). |
| Perimortem trauma: | Extensive fracture across the face and extending to the left temporal. |
| Pathology: | Extensive degenerative joint disease; antemortem tooth loss; caries; periosti-tis at left ankle. |
| Build: | Short and robust |

Explanation of Physical Characteristics Case XXX—Sept. 1986

Sex — All pertinent morphological characteristics of the pelvis and skull indicate that the remains are male. Characteristics on the pelvis include a narrow sciatic notch, narrow subpubic angle, and the alae are high and relatively narrow. Cranial characteristics include a very prominent supraorbital ridge, large mastoid process, and robust nuchal crest. There are no morphological characteristics that would indicate the female sex.

Age — All of the epiphyses of long bones and the basi-occipital suture are fused. Therefore, the individual is definitely an adult. All the major endocranial sutures are closed, thus indicating an age of 45+ years. Morphological features of the pubic symphyses also indicate advanced age, at least 55+ years of age. Lack of accepted morphological features make it very difficult to assign an upper age limit to people in the older adult category. The best estimate, however, is 55 to 70 years of age.

Race — Characteristics of the facial portion of the skull were used to determine race. In general ,the skull has a long narrow shape. It lacks prognathism and robust malar elements. It should be noted, however, that both zygomatics present healed fractures. The nasal elements are particularly important. The nasals are narrow throughout their length and are ridged. The nasal aperture is relatively long and narrow and presents a sharp nasal sill. All of these

features are compatible with caucasoid features and are not compatible with negroid or mongoloid features.

Height — Determining an accurate height estimate was difficult because of destruction of the ends of long bones by rodents. In almost all cases, the superior and inferior articular surfaces were totally eaten away. Only the right fibula was complete enough to get a precise measurement on its total length. Although the humeri were damaged, they were complete enough to provide a usable estimate of their length. In addition, Steele's formula for reconstructing the length of long bones from their specified segments was used to estimate the length of the tibia. That estimated length was then used to estimate stature of the individual. The following figures show that all of the elements provided similar estimates.

 A. Right fibula (36.1 cm)

 Height estimate
 66.1" — 67.4" — 68.73"

 B. Left humerus (32.3 cm)

 Right humerus (32.2 cm)

 Height estimate
 66.23" — 67.9" — 69.47"

 C. Right tibia (est. 35.9 cm)

 Height estimate
 66.29" — 67.64" — 68.98"

In this case, height estimates were calculated on three different bones. For each bone, the low and high end of the range as well as the central height estimate are provided. Note that all three estimates are similar but not identical. The anthropologist uses all of these measurements to refine the final height estimate. Because of the person's age, it is appropriate to reduce the stature estimate. Although regression formulas result in the estimates listed above, approximately 1 inch should be subtracted from those figures. I suggest the best estimate as being 65" to 67".

Handedness — From the size of the glenoid fossa on the scapula, morphology of the scapula and size of the humeri, it is probable that the individual was right handed.

Antemortem Trauma — There is evidence of numerous healed fractures on the facial portion of the skull. Both nasal bones and adjacent portions of the maxillae have been broken and healed. The nasals are deviated to the left. Both zygomatic bones have been broken and healed. In both cases, the fractures were at or near the zygotemporal symphysis. There is a noticeable thinning in these areas and a slight displacement at this junction of the zygomatics and temporals. Three ribs on the left side of the body have been broken and are now healed. Left ribs 10, 11, and 12 appear to have healed without serious complication. On the right side, ribs 9 and 10 also indicate healed fractures. The right first metacarpal has been badly damaged by rodent gnawing. However, it is obvious that the bone has been fractured near its proximal end and later healed. The fracture appears to have been complicated by possible infection. There is hyperostosis and ankylosis with an adjacent carpal element.

Perimortem Trauma — There is a major unhealed trauma that diagonally crosses the face of the skull and the left temporal bone. A small portion of bone along the nasal sill of the right maxilla has been fractured away. The contiguous portion of the left maxilla is bent rather than completely fractured. A fracture line is visible running from the nasal margin of the left maxilla and extends diagonally down to the area above the upper molars on the left side. Another fracture line extends from the nasal margin of the right maxilla to the maxillozygomatic symphysis. The fracture then bifurcates: one side extending up to the lower portion of the right orbit, and the second branch extending down along the symphysis line between the maxilla and zygoma. A fracture line also crosses the base of the left sphenoid, extends across, and bisects the left temporal.

There is no evidence of healing on any of these fractures. There is no discoloration which might indicate that they are recent; that is, they do not appear to be the result of improper recovery or care. The fracture pattern would indicate that all of these fractures could have resulted from the same traumatic event.

Pathology — The dentition shows poor dental health. There is only one cavity, although it is a large one. Most of the dentin has been destroyed and only the hollow enamel shell of the upper right canine remains. There is a probable abscess at the alveolus of the upper right first molar. At least 10 teeth have been lost before death. Their sockets are in various stages of resorption. The remaining teeth show calculus deposits along the gum line. Another 10 teeth have been lost after death. There is no resorption at their sockets.

On virtually all long bone joints that are observable, there is evidence of degenerative joint disease. Vertebrae also present considerable degenerative change. The second and third cervical vertebrae show partial ankylosis on the left side. The lower cervicals and upper thoracics all have marked lipping on the body of the vertebrae. The sixth thoracic vertebra is wedged as a result of compression stress and degeneration. There is a probable Schmorl's nodule affecting the 10th and 11th thoracic vertebrae.

There is initial ligament ossification on the superior surfaces of the sacrum and adjacent areas of the ilia, just above the sacroiliac junction. There is no ankylosis. However, the ossification would be visible on radiographs of the area.

There is degeneration and periostitis on the distal portion of the left fibula. Examination of the adjacent tarsals revealed evidence of some initial ligament ossification and erosion of the articular surface between calcaneus and cuboid. It is probable that the extent of this degeneration would cause some disability, possibly a limp.

Build — Although the long bones are relatively short, they have rugged areas of muscle attachment. The humeri and ulnae are particularly rugous.

Summary — A generalized description of the remains would include the following characteristics. The individual was a short, stocky white male in his late 50s or 60s. He led a life that was physically stressful as indicated by muscularity and degenerative change. Numerous examples of healed trauma also may indicate a physically stressful life. Trauma to the face might have resulted in some disfigurement. Certainly, the formerly broken nose would be obvious. The man may have walked with a limp which favored the left leg. The thumb of the right hand probably did not have a full range of motion.

| Age: | Adult |
|-------------------------------|--|
| Sex: | Male? |
| Race: | Indeterminate |
| Height: | Indeterminate |
| Stature: | Indeterminate |
| Handedness: | Indeterminate |
| Distinguishing dental traits: | The left lower lateral incisor was lost antemortem and the socket has totally resorbed. A three-tooth ceramic bridge was found in the area of the head. It appears to correspond with the lost incisor. |
| Pathology: | None observed |
| Antemortem trauma: | None observed |
| Perimortem trauma: | None observed |
| Postmortem trauma: | Extreme discoloration, fragmentation, and destruction of bone because of exposure to intense long-term burning. |

Summary of Physical Characteristics Case YYY—1994

| Postmortem disturbance: | Some scattering of the bones occurred during and after incineration. An additional thin (1 to 3 inch) layer of dirt was then thrown on the remains. A second smaller burning episode occurred on top of the dirt layer. |
|--------------------------|--|
| Disposition of the body: | The body was lying on the left side with arms and legs flexed; a wristwatch band and metal studs from clothing were found among the bones indicating that they were with the body at the time of incineration. |
| Time since death: | Less than 2 years. |

Explanation of Physical Characteristics Case YYY—1994

Age — Adult. All epiphyses of long bones that were present are fused. The third molar was erupted and the root tip was closed.

 \mathbf{Sex} — Male? The size and robusticity of the long bones suggests that the individual was male.

Race — Indeterminate. No diagnostic criteria.

Height — Indeterminate. Long bones were too fragmentary to be used as a basis for height estimation.

Stature — Indeterminate. Remains were too incomplete to determine this trait.

Handedness — Indeterminate. No comparable left and right arm elements are measurable.

Distinguishing Dental Traits — The left lower lateral incisor was lost antemortem and the socket has totally resorbed. A three-tooth ceramic bridge was found in the area of the head. It appears to correspond with the lost incisor. A forensic odontologist should examine these remains.

Pathology — None observed.

Antemortem Trauma — None observed.

Perimortem Trauma — None observed.

Postmortem Trauma — Extreme discoloration, fragmentation, and destruction of bone because of exposure to intense long-term burning. Much of the bone is calcined, that is, burned gray to white, cracked, and warped.

Postmortem Disturbance — Some scattering of the bones occurred during and after incineration as evidenced by finding bone fragments in different parts of the burning area. An additional thin (1 to 3 inch) layer of dirt was then thrown on the remains after the fire had subsided. No discoloration of the dirt on top was evident. Thus, it had been deposited after the fire cooled. A second smaller burning episode occurred on top of the dirt layer. It was not an intense fire in that it did not discolor the underlying layer.

Disposition of the Body — The body was lying on the left side with arms and legs flexed. The head lay toward the northeast and the feet to the southwest. Bones of the forearms and hands, and the wristwatch band, were found together and indicate that the bones were in anatomical position. The two forearms were together or slightly crossed. They were positioned in front of the upper chest. The back was adjacent to the left side of the interior of the fire pit as evidenced by the vertebral elements recovered. Bones of the leg and feet were found on the right side of the fire pit. A wristwatch band and metal studs from clothing were found among the bones indicating that they were with the body at the time of incineration.

Time since Death — Less than 2 years. Moisture in the bone layer was frozen and there was snow on top of the bone layer. Ash from the second (most recent) fire was adhering to the underside of the snow. Much of the bone was exposed directly under the snow. The dirt layer between the two burning episodes was soft. Under the bone an ash layer was evidence of previous fires. The twig and bark residues were different in texture, content, and compactness from the ash and charcoal residue in the incineration layer.

Summary of Physical Characteristics Case ZZZ—1992

| Age: | 20-24 years |
|----------|---|
| Sex: | Male |
| Race: | Caucasian? |
| Tattoos: | Tattoos were visible on both sides of the |
| | thorax. |

| Pathology: | Many episodes of dental intervention. |
|-------------------------|--|
| Antemortem trauma: | Healed fracture of right nasal bone. |
| Perimortem trauma: | Two blunt instrument strikes to right supraorbital ridge and related fracture to right orbital roof; incomplete fracture of right wing of hyoid, fractured enamel of right upper canine tooth. |
| Postmortem trauma: | None |
| Postmortem disturbance: | No animal, insect, or mechanical disturbance. |

Explanation of Physical Characteristics Case ZZZ—1992

Identiácation — Antemortem dental records and radiographs for John Doe were compared with the dentition and postmortem dental radiographs. The records were compatible. There were no unexplainable incompatibilities. Other major physical characteristics were compatible with this identity. There were no incompatible characteristics.

Age - 20-24 years. The medial clavicles are fusing. The basi-occipital suture was fused. Examination of the pubic symphyses indicates the age range of 20 to 24 years.

Sex — Male. The remains were complete enough for a visual examination of external genitalia and determination of sex as male.

Race — Caucasian? The face is relatively long and narrow. Face is not broad. The nasal aperture has a sharp lower rim and is relatively high and broad. The nasal bones are ridged at their common suture and are narrow.

Tattoos — A tattoo was visible on each side of the chest. The anthropologist did not examine them in detail.

Pathology — Many episodes of dental intervention. The dentition evidences one well-healed extraction and one that was in the process of healing at time of death. There are many filings and one probable pulp extraction at the lower left first molar. All fillings appear to be amalgam except the filling on the upper left first incisor, which is a material that approximates the color of enamel. See attached dental chart.

Antemortem Trauma — Healed fracture of right nasal bone. The right anterior portion of the nasal bone was fractured but has healed.

Perimortem Trauma — Two blunt instrument strikes to right supraorbital ridge and related fracture to right orbital roof. One strike was to medial portion of the supraorbital ridge. There is a fracture approximately 10 mm in length that runs superior and perpendicular from the medial ridge. The second strike hit the frontozygomatic suture. Both strikes resulted in a detachment of a piece of bone. Viewed from inside the cranium, a fracture to the right orbital roof is clearly visible. It is related to the strike to the supraorbital. There is an incomplete fracture of the right wing of the hyoid. Morphology of the hyoid fracture indicates that pressure was applied from lateral to medial. The occlusal portion of the right upper canine tooth enamel has been fractured away.

Postmortem Trauma — None.

Postmortem Disturbance — No animal, insect, or mechanical disturbance. The remains was recovered in a heavy plastic bag that had been buried.

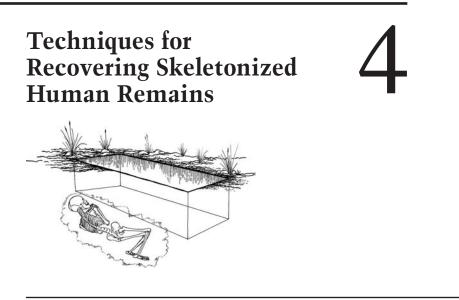

Although every forensic case is different, each case goes through many of the same phases. Each phase requires its own procedures and expertise. Throughout each phase, the chain of evidence must remain intact. The first phase usually is the discovery of the case. As likely as not, discovery is made by accident. The second phase is recovery of the remains and evidence. This and future phases require professional help. Next, laboratory analysis and research on the remains and evidence proceed. At some point, all of the data from the different labs and investigators comes together and is synthesized into the case report. Although changes may be made, this synthesis is the formal interpretation of the data and provides the most logical explanation or reconstruction of the events and the identification of the remains.

Proper and complete recovery of human remains is critical to the resolution of the case. The reverse of that statement is also true. If the recovery is incomplete or poorly executed, major problems are likely to be encountered in solving the case. As discussed in the Chapter 3, finding the right forensic anthropologist and being prepared in advance can help assure efficient and accurate resolution of a case. Just as important, planning strategy and organizing equipment in advance can facilitate recovery.

Equipment Requirements

From the anthropologist's viewpoint, the basic equipment list for field recovery includes tools of excavation: shovels, trowels, screens, various measuring instruments, storage, and labeling material. Your office should always have a few shovels available as well as other hand excavation tools. In addition, at least two screens should be available; ¹/₂-inch and ¹/₄-inch mesh hardware screens are basic. For the ¹/₂-inch mesh, a screen of 18 to 24 inches is an adequate size. For the ¹/₄-inch mesh, a 12- to 18-inch screen is convenient. Figure 9 is an example of a ¹/₂-inch screen. Depending on the kind of case, even finer mesh screens may be useful. As discussed in Chapter 3, it is essential that the forensic anthropologist and the investigator in charge of the case agree what equipment and personnel each will provide before beginning a recovery.

The investigator in charge needs to think about equipment and personnel in a broader context. At a minimum, the equipment list should include material to secure the site, to provide communication with all necessary law enforcement and medical agencies, and to document evidence. Personnel to handle all of these functions also is required. In addition, a person designated to handle news media can help provide information without impeding the work. The most important person is the one in charge and authorized to make decisions. This person directs the work flow and assures that everyone knows his or her task and is able to accomplish it efficiently.

Recovery activities might be broken down into three categories. In the first, someone has said, "I think I know where a remains can be found." If the statement is credible, your job is to find those remains. In the second category, someone brings a bone or bones to you. Your first step is to find out

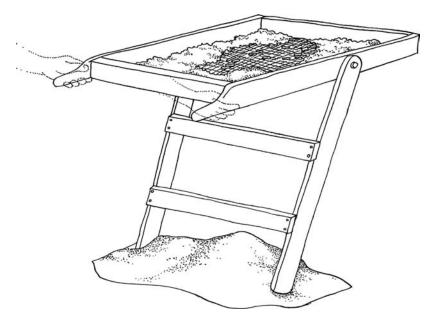

Figure 9 A portable screen is invaluable in finding remains and evidence at the recovery site. (Drawing courtesy of L. Schulzkump, MD.)

if the bone is human. If it is, you have a skeleton to find. In the final case, you are presented with the entire set of bones. Although well meaning, the person has given you a difficult job as none of the remains is now in its original context. Your task is to try to reconstruct that context.

Each of these recovery scenarios requires a slightly different approach. However, some characteristics are common to each. All the above-mentioned scenarios include skeletonized human remains. In the following section, each scenario is discussed and explained with examples from past cases.

"I Think There's a Skeleton Buried in This Field"

In some cases, finding remains is a difficult task. Therefore, discovery of the remains precedes recovery. Sometimes, the region of probable disposal is known fairly precisely and sometimes it is not. Depending on the precision of location, different techniques will be needed. Obviously, the investigator will try to obtain specific information from informants regarding the location of a body. The more information provided, the more efficient the search. However, time passes, seasons change, and the informant may not be able to pinpoint the location precisely. In such a case, the environment itself may provide clues to the previous disposal of a body. Forensic anthropologists, particularly those with archaeological training, can help with the discovery process. They are experienced in observing natural and artificial changes in soils, plants, and insect communities. A truism of archaeology is that anything done to the soil leaves a record.

Archaeologists routinely "read" the soil to determine what kinds of natural and cultural changes have occurred. Throughout the United States, as well as in other countries, it is not uncommon to find pits, trenches, or other earthmoving activities that can be dated at hundreds or even thousands of years of age. By removing dirt, the natural stratigraphy and the compact nature of the soil are disturbed. Even if the same soil is put back in the pit, it will not have the same compactness, color pattern, and structure as the undisturbed soil. Great age does not mean that soil disturbances have been obliterated. The forensic timescale of a few weeks or decades, rather than hundreds or thousands of years, means that many changes in the soil that might indicate a clandestine interment is still visible to the knowledgeable eye.

Figure 10 shows a round break in the plastered floor of a building that is more than 1,200 years old. Simply removing the dirt above the floor and sweeping the surface revealed a pit that held ancient human remains. A much more recent example, Figure 11 is the grave of a Japanese soldier on the Island of Yap dated to the last year of World War II. The dark soil is the fill in the grave pit and is distinct from the surrounding natural soil. A characteristic of most soils on Yap is that it is acidic and has high moisture



Figure 10 With the right soil conditions and proper excavation, pits older than 1,500 years can easily be revealed. (Photo courtesy of R. B. Pickering.)



Figure 11 Although this pit dates near the end of World War II, virtually no skeletal remains were recovered because of poor preservation. (Photo courtesy of R. B. Pickering.)

content. Even though the pit shape has been well preserved, excavation of the grave revealed that the bones had virtually disintegrated. After no more than 35 years in the ground, the only recognizable human remains consisted of only a few enamel tooth crowns (Figure 12). However, remnants of eyeglasses and boot soles remained. The paradox here is that although the soil clearly revealed the location of the remains, soil conditions destroyed most of the skeletal evidence.

Similar to these two early examples, pits containing more recently interred bodies can be discovered from a detailed examination of the ground surface. In addition to the clues provided by the soil texture, color, and compactness, the vegetation on and around the pit may be useful. In virtually all parts of the country there is a succession of plants that begins to grow any time the soil has been disturbed. The name often given to the first arrivals on disturbed soil is "volunteer plant" (Figure 13). Contacting a local botanist can help you identify the volunteer plants in your area that may be helpful in identifying disturbed ground even when it is covered with plant growth.

The habits of animals or birds can provide clues to the location of a remains, either on the surface or buried. Remains that have been left on the surface are likely to be scavenged by wild and domestic carnivores, such as dogs, coyotes, or wolves. Even when skeletonized, the remains may be attacked by rodents that are attracted by the mineral-rich bones. Birds including vultures and corvids, such as crows, ravens, and magpies, are common



Figure 12 Personal effects recovered from a Japanese grave dated 1944. Only a few tooth crowns survived because of the high soil acidity and water saturation. (Photo courtesy of R. B. Pickering.)



Figure 13 In many parts of the United States, *Chenopodium* (lambsquarters is a volunteer plant that indicates recent soil disturbance. (Photo courtesy of R. B. Pickering.)

scavengers. Knowing the habits of these animals can be helpful. For example, birds may take hair as nesting material or shiny objects, such as jewelry, for the nest. Small bones may be taken into rodent burrows and later expelled on the dirt pile at the entrance to the burrow. It is not uncommon to find that groundhogs and other tunneling mammals will make burrows in ancient burial sites. Rodents also may be attracted to the loose soil in recent clandes-tine gravesites. The attraction of carnivores to recent remains is well documented. As part of any search, the investigator should examine the nests, lairs, and resting spots of animals and birds within the search area.

"Here's a Bone, We Have a Problem"

The second scenario in the discovery of remains involves someone actually bringing in a portion of the body. The task then is to find the rest of it. In this case, the informant may be able to lead the investigator directly to the remains or at least to the spot where the recovered portion was found. Yet, there are times when the portion is not recovered at the actual site where the body has been deposited. Therefore, a broader search is required to find the remains. Again, the role of animals is often important.

A case involving a small dog provides a good example. Like many rural homes and businesses, a mechanics shop in northern Illinois had a dog, a

mixed breed weighing about 10 pounds. This country dog was adept at chasing wildlife and sometimes brought back the carcasses to the fenced-in yard. The dog's scavenging ability was known to the dog's owner, but it was not a matter of concern until the day the dog tried to drag a human skull under the fence and into the yard. The skull, weighing about half as much as the dog, got stuck under the fence (Figure 14). At this point, the owners clearly recognized that something was amiss. Immediately, the owners called the local sheriff who in turn called the coroner's office. The coroner's office called a forensic anthropologist and within about 90 minutes the recovery crew of sheriff's deputies, coroner's officials, and an anthropologist converged on the site.

An examination of the skull revealed a number of important details. There was no doubt that the skull was human. Moreover, soft tissue and hair still adhered to the skull's surface signified that it was of a recently deceased person. Although badly deteriorated, remnants of the brain were still inside the skull. The first few neck (cervical) vertebrae were in their normal anatomical position at the base of the skull. Cursory examination revealed no obvious perimortem trauma. The dog had found the skull in midsummer, a time of long, hot, and humid days in northern Illinois. With the amount of soft tissue still adhering to the skull, it was determined that the time since death was a matter of weeks rather than months. The discovery of the skull prompted the question, "Where is the rest of the body?" Dogs have fairly regular habits. Knowing something about those habits can help determine



Figure 14 A skull with soft tissue still present was discovered by a small dog. This was the first clue that a search of the area needed to be initiated. (Photo courtesy of R. B. Pickering.)

how the dog may have found the remains. For example, dogs often look for cool places to sleep in the afternoon heat. According to the owner, although this particular dog had free range over a large area outside the fenced yard, it always returned to the yard to rest. When asked to point out the spot, the owner quickly led the team to a grassy area near the garage that was shaded in the afternoon. A quick walk over the area revealed a large number of bone fragments scattered over an area of about 4 by 6 meters Even this superficial examination revealed that most of the bone fragments were human (Figure 15). Using flagging pins obtained from the investigator, the anthropologist began marking the location of each bone fragment. Once all fragments were marked and photographed, they were collected. Although it was clear that virtually all fragments were human bone, it still was not clear whether just one or multiple bodies were represented. Therefore, the anthropologist made a logbook giving each fragment a number and identified it by location and type of bone fragment. In this way it was possible to see if there were duplicate remains that might represent multiple bodies. In fact, there was only one body present.

By having an anthropologist in the field, it was possible to record the pertinent data quickly and efficiently. During this part of the discovery, it was also possible for the anthropologist to think and make preliminary observations while still at the site. Two particularly important points emerged. First, the anthropologist was able to segregate the human remains from animal



Figure 15 Each flagging pin marks the location of a human bone fragment brought to the yard by the family's dog. (Photo courtesy of R. B. Pickering.)

remains while in the field. The preliminary examination showed that virtually all the bones were human and that only one individual was involved; determinations that help speed the investigation and keep it on track. More importantly, it determined that all of the fragments found were from the upper part of the body, that is, the head, chest, and arms. Nothing from the pelvis or below was represented by even a single fragment.

Considering that the team now was faced with remnants of an upper torso, the obvious question was, "Where is the rest of the body?" Because the recovery site was about 200 meters from a busy interstate and the intervening area was a field in waist-high grass with a few clumps of trees, the deputy predicted that the body had been dropped off along the highway. This conclusion was reasonable considering the not uncommon occurrence of such events over the years. The entire team fanned out over the field and for more than an hour walked, looked, and sweated through a systematic survey. Nothing was found.

The decision was made to return to the garage and call for more assistance. In the meantime, the people already assembled would continue to search. On a hunch, the anthropologist asked the owner where the dog slept and from which direction the wind blew during this time of the year. The reason for these seemingly strange questions was that the dog had found the body and unless the body was very near, the suspicion was that the dog must have smelled it first and then went looking for it. With a puzzled look on his face, the owner pointed out the direction of the wind and the anthropologist and one remaining deputy began walking in that direction. Shortly, a remnant of hair that might have belonged to the remains was found. After about a 1-minute walk along the fencerow lined with scrub trees and high grass, the remains was found in a shallow pit. The dog had found the body and over a period of weeks had been digging it out and carrying portions away. Standing at the site of the pit, one could look back through the trees at the garage-no more than 100 meters away-but in the opposite direction from the interstate where the body was initially thought to have been. Surprisingly, there was no great odor except at the edge of the pit where the body had been hastily interred in a very shallow grave. The tell-tale smell of a decaying corpse attracted the dog, but could not be detected at the garage or at the gravel road just a few meters away. Walking a straight line back to the garage from the pit, other remnants of the body including the complete but disarticulated mandible were found. Apparently, the dog took the shortest line between two points to get back to the yard.

The point of this story is that decisions made in the field by the forensic anthropologist, who identified the skeletal elements on site and recognized patterns of behavior that led to their disposition in the yard, made it possible to conduct a recovery that was more rapid and efficient than would have been possible if the bones had been taken to the lab for analysis. Expertise in the field leads to rapid decisions that not only may save time, but also may reveal more details about the circumstances of the remains and their disposition.

"Hey Doc, What's in the Box?"

The third scenario involves a forensic anthropologist presented with a box of bones and asked to provide as many details as possible about the remains. In such cases, the anthropologist can determine the biological characteristics of the remains but, without seeing the remains *in situ* (where they were found), may not be able to reconstruct much of the context (Figure 16). However, the bones themselves do carry clues about their context as two actual cases will help explain.

The anthropologist received a call from a municipal detective saying that some boys had brought some bones to school for show and tell. The teacher recognized that the bones were human and called the police. Upon questioning, the boys said that they had walked to school through a cemetery in a large urban community. In cities, cemeteries sometimes do not have much room to expand; therefore, they sometimes "stack" caskets, meaning they excavate a series of graves to a greater depth than normal. A casket is then placed in the bottom of the deep hole, dirt is added and another casket is



Figure 16 A box of bones delivered to the lab is a typical case for forensic anthropologists. Although many biological details can be determined, more data can be gained when the anthropologist is part of the recovery team. (Photo courtesy of R. B. Pickering.)

placed in the hole, and finally the grave is filled in. The detectives determined that the cemetery in question recently had finished an extensive project of this type. Apparently, the cemetery was not as tidy about reinterring remains as might be expected. When the boys walked through the cemetery, they picked up bones found on the ground and took them to school.

The anthropologist was asked to determine the age and sex of the bones so that they might be reinterred in the proper grave. Within a few hours, the detective delivered a box of bones and asked, "Who is it?" The most obvious bone was a complete skull with a gold crown and evidence of a number of antemortem dental extractions. The bone still was a bit greasy. A cursory examination showed that the skull belonged to a female, probably a small person, who at minimum, was in her late 50s. While looking at the rest of the bones in the box, a large femur that appeared to be from an adult male was discovered. It did not seem to go with the skull. It was only after all the bones had been laid out that the shocking complexity of the case became apparent. There were four femurs representing four different people: an adult male, an adult female, and two children of different ages. What initially looked like a simple case suddenly had become more complicated and required a better explanation, particularly from the cemetery association.

Although the detective in the cemetery case needed only a few facts about the bones, there are many cases in which the anthropologist is asked to provide much more detailed information from a box of bones. Colorado, like many states, is known for its natural beauty, which attracts many campers, hikers, and immigrants from other states who want to enjoy nature. As more people explore remote areas, there are more accidents and more people die from falls, exposure, or any number of other causes. There are homicides, too. Remains are found in remote areas by hikers, hunters, and foresters. They sometimes collect the bones and bring them to the local ranger or sheriff, thinking they are providing a service. In this situation, the anthropologist receives the bones, but little other useful information.

Unlike the cemetery case, in cases like the one described the coroner wants to know everything about the remains. Is there evidence of trauma? When did this person die? Who is it? Determining the biological characteristics in this kind of case is no different from other cases. However, if the remains has been collected by amateurs, it is rare that all of the bones are found. Two main factors are responsible: first, the recoverers may not recognize human bone, particularly if it is fragmented, and second, remains in remote areas are commonly disturbed by animals. If there are large carnivores, such as bears, mountain lions, wolves, or coyotes, the damage and loss may be severe (Figure 17). In these instances the anthropologist works with whatever remains are recovered and usually can determine the major biological categories of age, sex, race, and height. If present, other kinds of



Figure 17 Puncture wounds and gnawing marks are typical damage on bones and bodies made by large carnivores, such as dogs, wolves, and coyotes. (Photos courtesy of R. B. Pickering.)

unusual bony changes can be identified by the anthropologist. However, an incomplete skeleton means incomplete data and description.

Even when a remains is incomplete, the anthropologist still may be able to answer some questions about context, which may be used to determine time since death. However, this is one of the most difficult questions to answer for any investigator because there are so many variables that affect it. If the anthropologist has not been at the site, it is helpful to have the anthropologist and the investigator talk to the recovery team to glean any details that might help bracket the time in which death may have occurred. Important questions will include: Was the body dressed or covered with any other material? What kind of soil or other material was under the body? Was it in direct sunlight or was it shaded under trees? Were the bones all together, "like a skeleton," or were they scattered in any way? While this list is not exhaustive, it shows that a detailed description of the recovery site is needed. If the anthropologist cannot do it firsthand, then it needs to be reconstructed through bones, evidence, photos, and questions.

This last scenario makes an important point: All forensic cases require detailed data gathering at the scene and in the lab. When skeletons are involved, forensic anthropologists can gather more data more efficiently than can people who are not trained to work with bones. In the long run, bringing the anthropologist to the field can save time, money, and headaches.

The Forensic Anthropologist and Recovery of Remains

There is no unimportant link in the chain of events related to the identification of human remains. However, the actual recovery of the remains and recording of the information at the recovery site provide the data for all subsequent analysis and interpretation. Without complete recovery, and accurate and detailed descriptions, an accurate reconstruction of events is not possible.

A forensic anthropologist, particularly one who also has training and experience in archaeology, can be a valuable asset at the recovery site. The goal of good recovery is to record the relationships between the remains, the personal effects, other evidentiary materials, and the natural surroundings so that the disposal event can be reconstructed. Simply picking up bones and personal effects does not constitute good recovery. Although a detailed recovery may answer some questions, it is the relationship between remains and objects that reveals the events and behavior that occurred. More succinctly, the goal is to answer the questions: "Why is this remains here?" and "How did it come to be?" The systematic identification of which objects are cultural and which ones are natural and the recording of these observations in writing and photo images are essential. To confuse a piece of evidence as being caused by a person when it was a natural change due to climatic conditions, scavengers, or other natural processes can be misleading as well as embarrassing, particularly when it is revealed by someone else.

One hypothetical and two actual cases provide useful examples. For the hypothetical case, we can assume that the probable place where a body was buried has been found. There is a depression in the dirt, the ground obviously has been disturbed, and there are volunteer plants growing (Figure 18). If the remains is indeed buried in this spot, the next step is to carefully excavate and document what you find without causing any destruction of the remains or evidence. If the remains is not there, you want to find out quickly, without wasting a lot of time or effort, and move on.

One method that allows for careful yet rapid and efficient excavation is as follows. The area around the presumed grave, at least 2 meters on all sides of the grave, should be cordoned off for security. Photos should be taken of the ground surface as found so that your reasons for excavating can be documented. Any vegetation and leaf litter should then be scraped or raked away. Even this surface debris should be examined in detail for any evidentiary material. With the vegetation removed, the ground surface is exposed. If a clandestine grave has been excavated recently, the surface of the ground will be different from the surrounding ground. The soil may be softer and not densely packed. The color of the soil also may differ from the surrounding undisturbed soil.

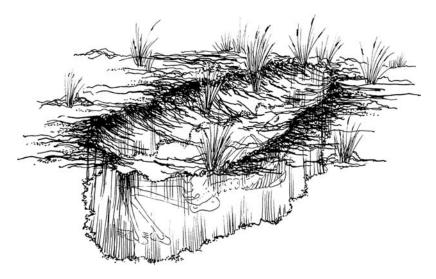

Figure 18 A depression in the ground with soft, loose dirt and a scattering of volunteer plants may indicate a clandestine grave. (Drawing courtesy of L. Schulzkump, MD.)

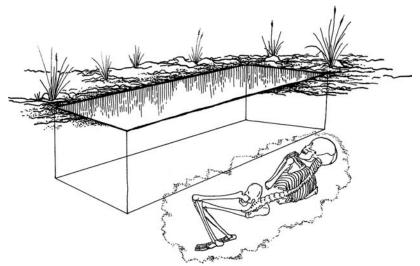

Figure 19 Stage 1 is the excavation of a rectangular trench along one side of the burial pit. (Drawing courtesy of L. Schulzkump, MD.)

If a pit can be defined on the ground surface, it is likely that the remains is directly below. The worst method of excavation is to dig directly down through the pit to the skeleton. Almost without doubt, this method will break bones or objects and will make the process of excavation difficult. The preferred method is to lay out a rectangle along one long side of the pit (Figure 19). As this rectangle is excavated, it will be possible to see the side of the pit and to determine what part of the earth is undisturbed and which part is fill dirt within the pit. Very likely, this rectangle will have to be excavated no more than a few feet in depth. However, to make sure you have reached the bottom of the pit and for the physical comfort of the excavators while working, digging this rectangle below the level of the bottom of the pit is useful.

Once the long rectangle is finished, it is time to excavate a narrow, short rectangle along one of the short ends of the pit (Figure 20). If you think you know which is the head and which is the foot end, choose the foot end first. As the excavation nears the bottom of the pit, care needs to be taken not to disturb anything. At this point, the purpose is to find the precise location of the skeleton. Uncovering the remains comes later.

After the first short rectangle is excavated, then a short rectangle can be excavated at the other short end of the pit (Figure 21). This procedure lets the excavators know exactly where the skeleton is lying. Knowing this in advance makes the rest of the excavation go faster and more efficiently. In addition, by working on the skeleton from the side, the chances of accidentally breaking something are much reduced and the ability to map things exactly as found is greatly enhanced. In short, this technique will give you more information faster than digging down on the skeleton from the top.

The final excavation stage (Figure 22) involves turning the three small rectangles into one large rectangle that reveals the remains. The space allows for clear mapping and photography, it gives workers enough space to move around, and it clearly shows the exact locations and relationships of objects and bones.

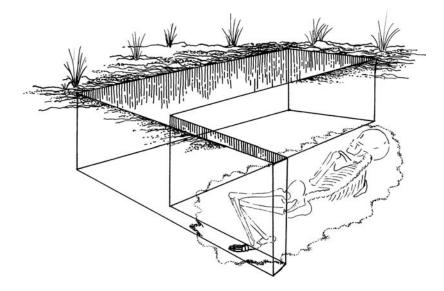

Figure 20 Stage 2 of the excavation extends a narrow trench at one end of the pit to find the feet. (Drawing courtesy of L. Schulzkump, MD.)

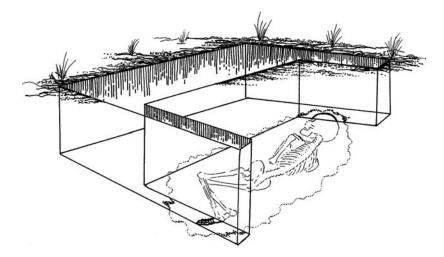

Figure 21 Stage 3 of the excavation extends the pit along the other end of the burial pit to find the head. (Drawing courtesy of L. Schulzkump, MD.)

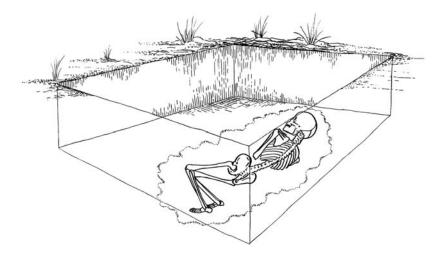

Figure 22 Stage 4 of the excavation removes all of the soil over the remains to allow easy mapping, photography, and removal of the skeleton. (Drawing courtesy of L. Schulzkump, MD.)

Let's take a look at a second case. In this one the local coroner, police, or sheriff recovers a skeletal remains and takes the bones to an anthropologist. The remnants of clothing and other personal effects and objects go to the crime lab. The anthropologist can determine from the bones the biological characteristics of the person, such as age, sex, height, and possibly ante and perimortem trauma. The crime lab personnel might find and identify bullets, parts of clothing, or other objects; however, they may not know the



Figure 23 Careful removal of the rocks and soil over the remains revealed the skeleton and items of evidence. (Photo courtesy of R. B. Pickering.)

relationship of these objects to the actual skeleton. If the anthropologist conducts a careful excavation and recovery, the relationship of personal effects and other objects to the skeleton can be clearly demonstrated. Figure 23 shows a skeletal case in which clothing was found, but much of the fabric had disintegrated. However, as the anthropologist excavated the remains in place, the presence and position of clothing could be seen, that is, the body was fully clothed in blouse, bra, panties, blue jeans, socks, and shoes.

The more complicated the case, the more important it is to have the anthropologist at the site. Knowing skeletal anatomy in detail, the anthropologist is thinking about the relationship of bones with indications of the normal deterioration process versus those resulting from human intervention. The recovery of a remains can be complicated by several factors: general age of the individual (infant, juvenile, adult), the number of individuals, and intentional attempts to destroy the remains. For example, a single, fully



Figure 24 The skeleton of a fetus or a newborn looks very different from the skeleton of an adult. (Photo courtesy of R. B. Pickering.)

skeletonized remains with all bones present and in anatomical position is much easier to recover and examine than is commingled remains.

The remains of infants and juveniles are a greater challenge because, in the very young, bones are not only smaller than those of adults but also have different forms. At birth, long bones such as the humerus are not one single bone (Figure 24). They consist of a shaft (diaphysis) and growth centers (epiphyses) at each end. As the individual gets older, the shaft and ends grow together to make the complete bone. It is the regularity of this process that allows anthropologists to estimate age from juvenile bones. Unfortunately, the bones of the very young may not look human; they are a size that can be confused with the bones of some animals. Even more difficult is that, while an inexperienced recovery may identify and retrieve the shafts of long bones, it may not recognize the growth centers that exist throughout the skeleton. There are even cases where the normally unfused portions of bones have been confused with fractures; thereby, the normal condition was confused with trauma.

Remains that are not completely skeletonized present other kinds of problems. Partly decomposed bodies are unpleasant at best. In advanced stages of decomposition, internal organs may be completely gone. In such cases, the pathologist and toxicologist may have little to examine. Yet, even in an intermediate state of decomposition, it is necessary to examine all remains to



Figure 25 Remains in advanced stages of decomposition offer special challenges to the pathologist and the forensic anthropologist. (Photo courtesy of R. B. Pickering.)

determine whether the remains is complete and to determine if any culturally induced change has occurred, such as a gunshot, stab wound, or a blunt instrument strike. Figure 25 illustrates a remains that was badly decomposed and internal organs were virtually unidentifiable. In a case such as this, the physical anthropologist assisted the pathologist in extracting the maximum amount of data from a poorly preserved remains.

A case from Will County, Illinois, provides a good example. Remains were found in late winter on the edge of a stream. Most of the soft tissue had decomposed except for the left foot and lower leg which had been submerged in the cold water of the winter stream. Here the skin and other soft tissues were relatively well preserved. Some burning was noted on an area of the chest and on an arm (Figure 26). In these areas, both soft tissue and bone had been burned. The remains appeared to be mostly complete, except for hands, which were missing. The broken ends and partial burning of the bones of the forearm indicated that they had been traumatically severed. The forensic anthropologist conducted a complete inventory of bones in the lab. While palpating the neck vertebrae, small sharp splinters and bone fragments were encountered. The neck vertebrae were removed from the body and cleaned by simmering them in an enzyme-action detergent solution. The result clearly showed that the head, like the hands, had been severed from the body. Once cleaned, the neck vertebrae were placed in anatomical position and the position of the cut could be seen (Figure 27). Determination of the type of weapon used and the direction from which the blow was delivered



(A)



(B)

Figure 26 (A) Although the soft tissue still covers part of the remains, the forensic anthropologist conducts a complete inventory of all bones. (B) Detailed examination reveals changes to the body, some of which may be natural and others that may be related to the crime. (Photos courtesy of R. B. Pickering.)



Figure 27 This group of neck vertebrae for the case pictured in Figure 26 revealed that the head had been severed from the body from the rear. (Photo courtesy of R. B. Pickering.)

also was done. In this case, the examination added considerable detail about how the perpetrator had attempted to alter the body.

Attempts to disguise or destroy remains also cause identification problems. The more determined the attempt, the greater the difficulty. However, even major destruction of bone still can yield information about the deceased and the event of death. In these kinds of cases, having the anthropologist at the recovery site is absolutely crucial. Perhaps a truism of analysis is that the less evidence that survives, the greater the need for specialists from the beginning.

Attempts to destroy remains by fire are not uncommon, whether by starting a fire to cover up a murder or intentionally trying to incinerate the body itself. The example below gives insight into this problem.

This case involves murder and the intentional effort to dispose of a remains. A few fragments of bone had been sent to the state crime lab (Colorado Bureau of Investigation). At the lab director's request, the anthropologist examined the bone and identified it as human and as a portion of the lower forearm. On that basis, he was asked by the coroner and sheriff's detectives to fly to a remote part of the state and recover a burned remains. The remains was found in a backyard barbecue pit that had been excavated out of the soil and lined with medium-sized boulders. Inside the pit could be seen the ash and charcoal that would be expected as a result of any cookout. However, on close examination of the pit, particularly near the sides, badly burned but identifiable human bone and tooth fragments could be seen.

In consultation with the staff of the sheriff and coroner, the recovery team quickly created a plan for recovery. The sheriff had asked a local university archaeologist and one of her students to come to the site in case help might be needed. Because of her training, the archaeologist was a great asset in mapping and recording our observations.

With trowel and small brushes, the anthropologist began to excavate the contents of the pit. By working from the side of the pit that had the least concentration of remains toward the higher concentrations, it was possible to quickly isolate the area in which the bones were to be found. In addition, excavation was done in layers; each layer being a different color or density of charcoal debris or soil. The entire excavation was completed in one day and resulted in only a small box of remains and evidentiary objects. However, recording the relationship of these pieces of data in the field helped reconstruct some details surrounding the disposal of the body. For example, it was possible to determine that even though a high percentage of the actual bone had been destroyed, portions representing virtually all sections of the body, such as the head, vertebrae, arms, hands, pelvis, legs, and feet, were found. The position of the body in the pit as it was being burned was discernible. The careful excavation also revealed fragments of the deceased's watch and footgear. Most important was the discovery of a small fragment of mandible with a single antemortem tooth loss and a dental appliance that matched the mandible fragment. Indeed, this find was the primary means of identifying the victim. Careful recovery of even tiny fragments made it possible to reconstruct teeth and bones in the lab. For example (Figure 28), most of a humerus was reconstructed from more than 25 fragments. In some cases, teeth were reconstructed from as many as four fragments.

Field Recovery

Efficient recovery of remains from the field requires:

- 1. Preplanning of equipment needs.
- 2. An ability to read soil disturbances that may indicate where a body is buried.

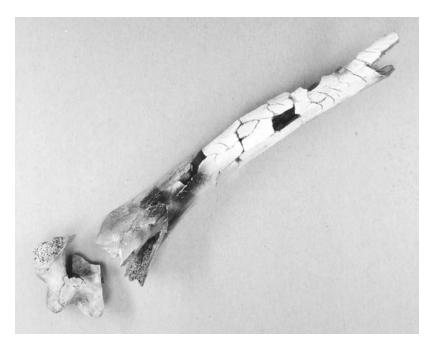

Figure 28 Remains recovered from fire or explosion sites may require reconstruction as part of the analysis. This partial humerus was reconstructed from more than 20 fragments. (Photo courtesy of R. B. Pickering.)

- 3. An understanding of how animals may disturb burials and damage bones.
- 4. The ability to excavate buried bones without disturbing their relationship or damaging them.

The Final Report

All forensic specialists understand the importance of clear, concise, and comprehensive recordkeeping; you should expect no less from a consulting anthropologist. Any report submitted should be the result of your consultation with the anthropologist and in the format and style that are agreeable to both parties. The style of the report or portion of the report that describes the recovery of remains also should be agreed upon in advance. Discuss the kinds of maps and imaging, still photography, and video that you expect.

The report should be clearly labeled with a case number provided by the officer, either the coroner or medical examiner, who requests the anthropologist's services. This point may sound obvious, but it is a common problem because different agencies, and even the anthropologists themselves, may have their own numbering system to keep track of cases. Therefore, because each system is likely to be different, careful attention must be given to make sure that each case is clearly identified. A list of anthropological personnel who participated in the case and their roles also should be given. For example, some people may have helped on only one or a few parts of the process. The list should identify who actually excavated material, who screened, who drew maps, took photos, and so forth.

In addition to the personnel, there should be a listing or outline of the procedures used. For example, was excavation done by trowel, shovel, or a combination of techniques? Was the debris screened? If so, what width mesh screen was used? Procedures describing the removal, bagging, and marking of objects should be provided as well.

The graphic section of the report should include a basic plan and crosssectional view maps of the recovery site. If the recovery site is complex, additional detailed maps may be needed. At least one version of the site map should pinpoint the location of each bone or bone fragment and each artifact (evidentiary item), identifying each find by a code number. These numbers should be keyed to an inventory that defines every item that was taken out of the ground and saved.

A set of photos should be taken that includes views of the recovery site from various directions and distances. These views will assist in placing the discovery site in its context. Next, photos of the remains as it was found should be taken. If excavation is required, then photos at different stages of the excavation should be made to show the relationship of remains and objects that might be overlapping. The anthropologist will take close-up photos of each section of the remains. These images provide crucial verification of important pieces of evidence or relationships between objects and remains. A copy of these images should be required as part of the report. A video record is a valuable tool for recording the process as well as the results of recovery. However, if the anthropologist is doing the recovery, someone else will have to be the videographer. The most prudent course of action is to use multiple techniques to record the scene. For this approach to be most effective, however, the team must decide in advance who is responsible for each kind of recording.

Things You Can Do to Make Recovery Easier

1. Decide on necessary equipment and personnel and who will provide them before starting the recovery.

- 2. Get expert help if the location of the remains is not evident.
- 3. Use a forensic anthropologist to assist in field recovery to obtain more complete information about the case.
- 4. Use excavation techniques that are not going to damage the remains or evidence.
- 5. Discuss the information required in final report with the forensic anthropologist prior to the investigation.

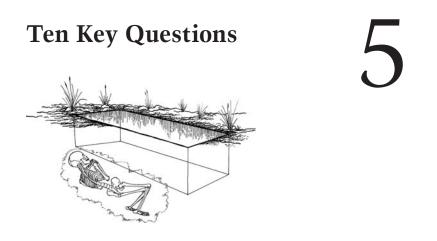

Each time you are responsible for investigating partially or completely skeletalized remains, you know that you will be facing a situation with many unknowns. To simplify your task, a series of 10 key questions must be answered in order for you to complete a thorough forensic investigation. The answers to these questions rarely are obvious enough to let you close your case quickly. In most cases the only way to get accurate answers to these questions is to seek outside help. A forensic anthropologist is the specialist who can help you answer the questions that will lead to identification and, possibly, determine cause and manner of death.

The first in this series of 10 questions will determine if this is a forensic case or if it fits more properly in the domain of historians or archaeologists. For example, an ancient Native American burial has importance to the tribe from which it comes (if that can be determined) and to the archaeologist, but such a case is not of forensic interest. Likewise, a skeleton found on a nine-teenth century battlefield or farmstead may be exciting to the historian, but neither of these is a forensic case, either.

The remaining questions describe specific biological characteristics of the remains that may help identify both the remains and the circumstances surrounding the death of this person.

Question 1: Is It Bone?

All of us can recognize bones as part of a complete skeleton. Most of us can recognize individual intact bones. The recognition task becomes more difficult if we are faced with fragmented bones. Many common materials, such as plastic or pieces of tree root, have been confused with bone. Fragments of cortical bone have been confused with some types of foam insulation, turtle shell, or other materials of similar size and curve to the cranial vault. Few of us are able to confidently identify cremated human bone. Rarely are bones completely consumed by fire, but burned bones will be broken and deformed. Frequently, their color and texture will change from exposure to heat and fire. This makes visual detection difficult. Only someone experienced in bone identification will be able to tell if bones are present at a fire scene and then determine precisely what they are.

In the early 1980s, the Union Oil Refinery of Romeoville, Illinois, experienced a disastrous explosion and fire that claimed more than 10 victims. At the time the anthropologist was called in on the case, all but one had been identified. Finally, a fragment was found that was identified by the pathologist as a skull fragment, which should have represented the final unidentified victim. The anthropologist's task was to excavate and examine the area around the fragment and to find the rest of the remains. Aided by the staffs at the refinery and the coroner's office, and armed with trowel and shovel, the anthropologist began to excavate in an area covered by a thick mucky layer of petroleum product, chemicals, and debris from the explosion. Needless to say, it was a noxious and difficult environment in which to work (Figure 29). After more than half a day of systematically troweling, many small identifiable objects, such as bolts, washers, and pencils were found. However, nothing identifiable as bone was evident. After a few more hours of frustrating excavation, the anthropologist began to have some doubts. Although he had



Figure 29 A forensic anthropologist should participate in the recovery phase of a case, particularly those cases that involve explosion and fire. (Photo courtesy of R. B. Pickering.)

initially accepted the determination of the pathologist that the fragment was part of a human cranial vault, he now asked to see the actual specimen. Either the fire or explosion had been so intense that the body had been totally incinerated, or perhaps the fragment was not really bone.

The coroner's official arranged to have the specimen brought to the site within an hour. The piece was wrapped and protected in a small jar. Upon unwrapping it, it was evident that it was the right thickness and had a curve that made it look like human cranial vault. There was only one problem, it was not bone; it was burned plastic that was partially translucent and exhibited bubble formation (Figure 30). This rather disturbing conclusion created a dilemma. This case was the first one on which the anthropologist had worked for this particular coroner. The pathologist who had misidentified the fragment had worked for the county for 20 years. Who was the coroner to believe? The team continued to work at the site for another entire day without finding any remains.

Within a few days, the fragment was shown to a petroleum geologist who determined that the specimen was plastic. Sadly, no remains of the final victim were found but then, the falsely identified "skull fragment" did not really identify an area that was any more or less significant than any other area within the explosion area. At a very early stage of the field excavation, if the question, "Is it bone?" had been asked and answered, this whole exercise could have been avoided.



Figure 30 Initially, this object was identified as human bone. Later it was identified by the anthropologist and a petrologist as plastic. (Photo courtesy of R. B. Pickering.)

Question 2: Is It Human?

Again, anyone will recognize a skeleton that has the bones lying in a normal anatomical configuration. If soft tissue or hair is still present, you can feel even more confident that you are dealing with human remains. Scattered bones present a more difficult problem. You will be able to identify a complete human skull; its rounded vault and flat face distinguish human from animal skulls. A fragment of cranial vault bone can be confused with turtle shell. However, there are a number of traits from the cross section and the surfaces that allow for relatively easy differentiation. If teeth with dental work, such as fillings or caps, are found, you can be pretty certain they are human. People lavish a lot of money and attention on their pets, but it would be a rare veterinarian that will fill a dog's tooth.

Other bones, such as the vertebrae, ribs, long bones, pelvis, and small bones of the hands and feet, present their own problems. These bones, in both humans and animals, have similar characteristics and some experience is needed to tell them apart. Bones from a bear's paws, front and back, often have been mistakenly identified as human hands (Figure 31). Human and

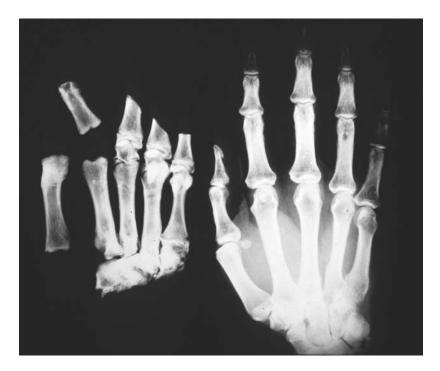

Figure 31 Some animal bones can be confused with human bones. The bones on the left are a bear's paw; the hand on the right is human. (Photo courtesy of C. C. Snow.)

deer vertebrae are similar in size and gross appearance. Skeletal remains that still have some flesh on them can be confusing.

Bones of young children and infants can confuse almost everyone. Fetal bones and those of newborns are even more difficult as they are small and do not look like the adult forms and sizes. Not infrequently, bones of young infants have been misidentified as those of animals or birds. Growth centers (epiphyses) separate the ends of long bones from their shafts (Figure 32). These growth centers fuse to the shaft at different times during development but, because of the ununited epiphyses, there will appear to be an excessive number of bones in children's skeletons. Unless a person is trained to identify these bones and has worked with them, these determinations are especially difficult.

If the bones are fragmented or burned, even an expert will have initial trouble distinguishing pieces of human bones from pieces of animal bones. A forensic anthropologist can make that determination, but it requires training, experience, and time.

Question 3: Is It Modern?

Are these skeletal remains from an ancient burial, more than 100 years old, or are they from a recently deceased person and of forensic interest? Determining time since death is one of the most difficult questions to answer because so many variables affect decomposition of a body. If the discovered remains are found on the surface of the ground and skin and hair are still present on the remains, you know that this death was relatively recent. Buried remains, particularly in a coffin or wrapped in protective material, such as heavy plastic, will also preserve soft tissue for a long time, which makes time since death difficult to determine.

Lt. Colonel William M. Shy, 20th Tennessee, was killed in the Battle of Nashville on December 18, 1864. In December 1977, his grave, located in the backyard of a Nashville home, was disturbed and skeletal remains were found. On first impression the remains appeared to be from a recent death because of the odor and pink flesh that were still present on the bones that were found in the coffin. Authorities were certain that Colonel Shy's remains would have completely decomposed. The initial opinion was that these remains were only six to eight months old. Further investigation showed that these were the remains of Colonel Shy whose body had been embalmed and buried in a coffin. Embalming and coffin burial slow decomposition.

Fully skeletonized remains are an even more difficult problem. Sometimes, morphological features, such as shovel-shaped incisors common to Native American skeletons, can be used to differentiate ancient and modern remains. However, this dental trait is common not only to ancient Native



Figure 32 Human infant skeletons include many more elements than an adult skeleton and they are small and delicate. Great care is needed to completely recover and identify bones from the very young. (Photo courtesy of R. B. Pickering.)

Americans, but also it commonly occurs in living populations of Indian peoples. In fact, it occurs frequently in all mongoloid populations. Shovel-shaped incisors are quite rare, but not unknown among ethnic groups with origins in Europe or Africa, thus making the trait a useful one.

Another trait that sometimes can be used to separate modern and ancient remains is the amount of bowing of the femur. For example, ancient peoples

did not use furniture as we do today. To rest, they squatted. This same posture is still common in many parts of the world. However, in the United States, most of us sit or recline on chairs and sofas when we rest. Resting postures as well as work-related activities affect the bone. People who squat tend to have bowed femurs whereas people who do not, tend to have relatively straight ones (Figure 33). These two traits represent an important rule: Although a trait may suggest a race or age for a remains, virtually no trait can be used alone. An anthropologist will look at all morphological features to see if they are useful.

Perhaps more important than physical traits separating ancient from modern populations is the state of preservation of the remains. Bones that have a strong odor and a "greasy" feel, representing the presence of organic substances within the bone, are more likely to be modern. Bones that are lightweight (having lost much of their organic content), and have physically deteriorated surfaces or ends, are more likely to be older. However, there are many natural and artificial factors that affect the deterioration process.

Artifacts discovered with the remains also can give evidence about whether a remains is ancient or modern. If a stone axe, arrowheads, and bone beads are found with the remains, it is probably an ancient burial. If you find coins dated 2007 with the remains you have another clue. Remnants of clothing will give you a hint of when this person lived. Buckskin clothing is most often associated with ancient remains although don't bet on that; modern

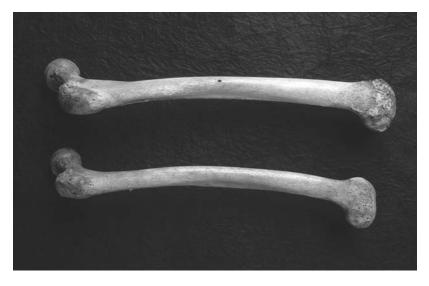

Figure 33 The femur on top is straight. The lower femur is curved along its length. Such subtle changes can be helpful to the anthropologist in identification. (Photo courtesy of Rick Wicker/DMNH.)

fashion and historical re-enactors have rediscovered buckskin. An Armani label should give you a hint that this is a recent death.

Make certain that the remains agree with the artifacts. Maybe someone discovered a grave robber, decided to exact the ultimate penalty for that crime, and killed and buried the thief right on the spot. In other words, you could find skeletal remains next to some ancient artifacts, but that would not mean that they were buried at the same time.

The insect population around remains often can give a hint as to how long these remains have been present at the site where they were discovered. Only a forensic entomologist will be able to accurately determine the significance of insect findings.

Dental changes are important. Severe tooth wear and attrition into the dentin are usually associated with prehistoric cultures in most parts of the United States. Dental repair and reconstruction indicate a more recent demise, but that still leaves a wide span of time. An odontologist, particularly one who teaches at a dental school, may be able to tell the age of the restoration from its style. That clue may help determine the era in which the individual lived, but will not necessarily help determine time since death. Even an expert may not be able to give you a definite date. There is an important statistic to remember: Less than 50 percent of the U.S. population sees a dentist each year, so not everyone has had dental x-rays made in the past.

The process of identifying one set of remains found on the side of a mesa in southwestern Colorado is instructive. It appeared that erosion due to runoff from snow and rain had exposed a human skull and some ribs. Because the burial was on a steep incline in an unpopulated area, and because the bones were buried directly in the ground, it was assumed that these remains were ancient Native American. In this circumstance, Colorado law requires investigation and recovery by the state archaeologist. He agreed that this was an ancient burial. When the remains were excavated and recovered, our suspicion was confirmed. One of the ribs had an arrowhead embedded in it. This was an ancient burial dating from 1000 to 1600 BP.

We could have dated this more specifically by having the bones carbon 14 (¹⁴C) tested. The unstable isotope of carbon, ¹⁴C, is present in every living organism. At death, ¹⁴C begins to decay at a predictable rate and, by measuring the remaining amount of the isotope, you can determine an accurate measurement of the time since the death of the organism. Although that is useful in proving that a skeleton is ancient, it is also expensive, from \$150 to \$800 per test, and most agencies do not have a budget that permits dating of ancient bones. Moreover, ¹⁴C is capable of determining the age of bone only within a specific range. For example, it can be used to determine age on organic material that is less than about 65,000 years of age or as recent as about 150 years. Outside of that range, ¹⁴C dating is not reliable. Although

this technique is useful to archaeologists, it does not answer forensic questions. At this writing, there is no independent dating procedure appropriate for measuring time since death if it occurred within a few years or a few decades of the present time.

The timeframe of most forensic cases frequently covers hours, days, or weeks. Months or a few years are usually the limit of forensic significance. A case from the Rocky Mountain region gives an example of the process used to determine time since death for modern remains. A man decided to hike a jeep trail over a 13,000-foot pass between two southwestern Colorado towns in the late fall. He did this in the face of strong cautions against this trip because of an impending storm. The winter storm moved in while the man was on the road, closing the road for the winter. He was reported missing. In the spring when the road was reopened, skeletal remains of a male were found seated on the ground, leaning against a rock. His shirt, jacket, and shoes had been removed and were neatly piled beside him. This behavior pointed to the conclusion that he had died of hypothermia. The fact that this body had not been spotted when jeeps were regularly crossing this pass in the fall was evidence that this was a recent death. Dental records positively identified this skeleton as that of the missing man. This case could be closed without notification of the state archaeologist because it was a forensic case with a natural cause of death.

Recent changes in the law, both state and federal, may affect the way you handle ancient skeletal remains. Colorado statutes require any person who discovers suspected human remains on any land to notify the coroner and law enforcement authorities. In the past six or seven years, all 50 states have passed laws that define the procedure for treatment of historic remains. In Colorado the coroner, along with appropriate law enforcement agencies, must examine all remains within 48 hours to determine if they are human and, if so, to assess their forensic value. If these people are unable to do so, a forensic anthropologist must be called to assist in that determination. If it is determined that the remains do not constitute a forensic case, then the Colorado state archaeologist must be notified. The state archaeologist will have the remains examined to determine if they are more than 100 years old. If the remains are determined to be Native American, the state archaeologist must notify the Commission of Indian Affairs. The remains will be disinterred unless the state archaeologist and the chairman of the Commission of Indian Affairs agree to leave them in situ.

Once the remains have been disinterred, the state archaeologist may assume custody for one year for study and analysis. A physical anthropological study must be done and must include osteometric measurements, pathological analysis, age, sex, and cause of death determinations. At the completion of this study, the state archaeologist must consult with the Commission of Indian Affairs regarding the site of reinterment of the remains. If the remains are shown to be non-Native American, they are to be conveyed to the Colorado State Anatomical Board.

If the remains are determined to be modern, then you must proceed on the assumption that you are dealing with a forensic case and continue your investigation by answering the next question.

NAGPRA

NAGPRA, new federal law, applies to ancient remains. In 1990, President George H. W. Bush signed the Native American Graves Protection and Repatriation Act (NAGPRA) into law. The NAGPRA law was written to protect ancient remains, but it has legal implications for all coroners and medical examiners. In the past, if remains were determined to be ancient and Native American, the coroner or medical examiner had no further legal responsibility. Now, discovery of ancient Native American remains, whether the discovery is accidental or intentional, constitutes "new discovery" under the NAGPRA law. If such remains are brought to your attention, you must contact the State Historic Preservation Office (SHPO) or the state archaeologist to determine how to proceed. If you do not know that individual, the person can usually be identified through the state museum or an archaeologist at the nearest college or university.

The law is intended to protect Native American burial sites and to control the removal of human remains, funerary objects, and items of cultural patrimony still located in archaeological sites on federal and tribal lands. The best advice is not to remove anything from a site, but to immediately call the SHPO or state archaeologist. One of them will know how to proceed and also will notify the appropriate tribal representatives. Removing any bones or associated artifacts may result in criminal prosecution under the Archaeological Resource Protection Act (ARPA).

As a federal law, NAGPRA has additional implications for federal agencies and museums receiving federal funds. They must inventory individual human remains and associated funerary objects and develop written summaries of unassociated funerary objects, sacred objects, and objects of cultural patrimony that are in the collections they control. They must make an attempt to identify the likely cultural affiliation of these items and notify the presumptive Native American organization and offer it the opportunity to claim the remains and cultural items.

Question 4: What Bones Are Present?

Answering this question requires knowledge of human osteology. After the scene investigation is complete, your job is to make certain that all the bones have been collected. If all the bones are not recovered, your investigation may miss important bits of information that could resolve the case. Every bone provides a clue to who this person was and what circumstances led to the discovery of the remains. As part of your case file, make certain that an inventory of the bones is done so you can be sure that all the bones are present. One of the often missed bones is the hyoid, which is so frequently broken in strangulation and infrequently broken in any other manner.

Two cases found within several weeks of each other in the same jurisdiction illustrate this point. Two badly decomposed bodies were brought into the county morgue. Even though the bodies were 60 to 80 percent decomposed, the bones had to be inventoried. In both of these cases, the inventory revealed that bones, including the hyoid, were missing. A forensic anthropologist was sent with a detective to search the areas again. The missing elements, including the hyoid, were found. In one case, an ossified thyroid cartilage was found to have a definite fracture. Because the second search was delayed, this finding could not be entered into evidence even though it pointed to strangulation as the cause of death. Had that fractured cartilage been found on the initial search and recovery, it would have been part of the case file as evidence.

Identification of the bones should be done by an expert, either the medical examiner or an anthropologist. The expertise of these individuals is vital, especially when viewed in the context of the next question.

Question 5: Is There More Than One Person Present?

Humans have a definite number of bones and many of them are paired. There are pairs of arm bones and pairs of leg bones. Humans have 24 ribs (12 on each side), 24 vertebrae, plus a sacrum which is usually made up of 5 fused vertebrae, a coccyx, 1 pelvis consisting of the right and left innominates, and 1 skull. If you suddenly come up with an extra set of any of these bones you have a problem; your subject had a friend and your investigation has just become more complicated. The question of whether you have more than one body becomes more critical and difficult to answer if the bones are fragmented. Only an expert will be able to determine that three fragments of bone came from three different tibias. Three tibias mean at least two different people, maybe three, are present. If you have a bunch of bones coming from a number of individuals, an experienced forensic anthropologist will be able to

distinguish which bones belong to which individual and make a determination of how many individuals are represented.

An example from the Vietnam War years illustrates this point. Near Christmas of 1975, a number of skeletonized remains of American prisoners of war (POWs) who had died in captivity were returned by the North Vietnamese to the U.S. Army Central Identification Laboratory in Thailand. Each remains was fully skeletonized and had been placed in a small, nicely made wooden box. On each box was a name, purported to be the name of the person whose remains were inside. Even with the name association, each remains was examined by an anthropologist who did not have knowledge of the biological characteristics of the individuals. Working separately, the civilian identification specialists within the lab used the names on the boxes to assemble medical and dental records to develop a biological profile for comparison.

Each remains was laid out on a separate examination table. A complete skeletal inventory was conducted and all bones were placed in normal anatomical position. All the bones had been cleaned by the North Vietnamese and appeared to have been covered with a preservative. During this process, extra bones were noted. In a few cases, there were extra finger bones. In one case, there was an extra, complete neck vertebra. None of the other skeletons was missing a neck vertebra. Clearly, these bones, and especially the neck vertebra, represented an additional person, totally unaccounted for by the complete skeletons and associated names. Although this single additional bone could not be associated with an individual, it did point out that the remains had been commingled and that, eventually, the North Vietnamese would have to account for that person, too.

Question 6: What Is the Race, Ethnicity, or Cultural Affiliation?

Race is both a cultural and a biological term. For more than a century, scientists and philosophers have tried to define race and describe races. Some scientists define only three races: caucasoid, mongoloid, and negroid, while other scientists have defined more than 10. In our current climate of multicultural sensitivity, some scholars, not forensic anthropologists, suggest that race does not exist, or at least it should not be talked about.

The dictionary gives several definitions for race. One definition is a local human population distinguished as a more or less distinct group by genetically transmitted physical characteristics. A second definition is any group of people united or classified together on the basis of a common history, nationality, or geographic distribution. In this definition, common history, religion, and other cultural characteristics supersede genetics. In any case, throughout the history of humanity there have been genetic patterns that vary in time and place. Even if one accepts the categorization defined by "race," there probably never was any such thing as a "pure" race. Wherever humans have gone, they have managed to successfully interbreed with any other group of humans encountered. Today, the ease of travel means that there are more people moving around the globe, creating greater genetic mixing opportunities than ever before.

From the forensic perspective, using the "three-race" model still has some value in describing broad genetic and morphological characteristics. This model is used by many people to describe themselves and others. Therefore, it falls to the forensic investigator to use the term defined by the model in trying to identify the dead. The model is not perfect, but it does help us understand some of the variation in shape and form on some parts of the skeleton, particularly the skull.

For the forensic anthropologist, determining race using the skull means looking at the shapes and relative sizes of some of the bones that form the facial features and some characteristics that contribute to the overall size and shape of the skull. Table 1 gives some of the characteristics used by

| Trait | Mongoloid | Caucasoid | Negroid |
|------------------------|---------------|------------------------|-------------------|
| Skull length | Long | Short | Long |
| Skull breadth | Broad | Broad | Narrow |
| Skull height | Middle | High | Low |
| Sagittal contour | Arched | Arched | Flat |
| Face breadth | Very wide | Wide | Narrow |
| Face height | High | High | Low |
| Orbital opening | Rounded | Rounded | Rectangular |
| Nasal opening | Narrow | Mod. wide | Wide |
| Nasal bones | Wide, flat | Narrow, arched | Narrow |
| Lower nasal margin | Sharp | Sharp | Troughed |
| Facial profile | Straight | Straight | Downward slant |
| Palate shape | Mod. wide | Mod. wide | Wide |
| | Broad U-shape | V-shape | U-shape |
| Shovel-shaped incisors | 90%+ | <5% | <5% |
| General form | Large, smooth | Rounded large, rounded | Smooth, elongated |
| | | Mod. rugged | |

Table 1 Racial Characteristics of the Skull

Modified with permission from Krogman, M. M. *& e Human Skeleton in Forensic Medicine*, 2nd ed., Springfield, IL: Charles C Thomas, 1973, 190.

anthropologists. However, every forensic anthropologist who has experience with skulls knows there are exceptions to this model. It is important to recognize that of all of the major biological variables, this one is perhaps the most difficult and easiest to misidentify. For this reason, your consulting anthropologist may not always be able to determine the race.

Question 7: What Is the Sex?

Initially, clothing provides clues to the determination of sex, but these clues may be misleading. Definitive determination must be based on a skeletal examination. If you find that your subject was wearing a brassiere and a skirt, you can usually, but not always, assume that you are dealing with a female (Figure 34). For identification of sex, it is important to see the subject *in situ* before the remains is moved. In a case from Chicago, careful excavation revealed a body with the bra hooked and in place around the rib cage. The material of the jeans worn by the victim had disintegrated, but the piping down the side was intact and the zipper was zipped and in the normal position. The clothing suggested that the subject was female. If the clothing fragments had been picked up and brought to the lab without the chance of seeing them in place it would have been impossible to tell if the subject had been wearing the clothes or if they were simply incidental findings at the scene.



Figure 34 Detail of skeletonized remains showing the location of deteriorated clothing and a plastic bag. (Photo courtesy of R. B. Pickering.)

Unisex clothing has become popular and complicates identification. A flannel shirt and jeans will not separate males from females. Jewelry is often indicative of sex, but with both females and males wearing earrings, lip plugs, and other accessories, jewelry is not as certain as it used to be. Other pieces of evidence, such as pocket contents, handbags, wallets, and so forth, also may indicate the sex or possibly the identity of the deceased. However, even with proper analysis of evidence, determination of the sex still requires a detailed examination of the skeleton by a qualified anthropologist. Personal effects are suggestive, but not definitive.

Determination of sex in adolescents and younger children ranges from difficult to impossible. Just as the external sexual changes do not become pronounced until adolescence, so too, the differences in the skeletons of young boys and girls are not pronounced until children begin to become adults. Determining sex from skeletons of children is based on a statistical assessment of measurements of numerous bones, particularly the long bones of the arms, legs, and the bones of the pelvis. Essentially, all or most of the major bones must be present (Figure 35).

Several elements of the skeleton can be used by a physical anthropologist to differentiate sex in adults, but the pelvis is the most reliable bony element. An expert can determine sex using the pelvis with about 90 percent accuracy, but a wise expert will not rely on just one skeletal element for that determination. The differences in the male/female pelvis reflect the basic biological difference between men and women: women bear children, men do not. From the skeletal perspective, the female pelvis tends to be broader and shorter than the male pelvis and the female pelvis has a relatively larger interior diameter than the male pelvis (Figure 36). Males tend to have a higher, narrower pelvis. A complicating feature is that sexual dimorphism—the difference in size and robusticity-varies from population to population. This point has forensic implications. For example, American blacks and American whites have a high degree of sexual dimorphism. The skeletons of males generally are noticeably larger and more robust than those of females. Therefore, seeing the skeletal differences is easier. However, among Southeast Asian populations, sexual dimorphism is less pronounced and the differences in bone sizes are not so pronounced. As the American population includes more people from other parts of the world, specifically Southeast and South Asia, investigators need to be aware of these kinds of variations. A potential error could involve identifying a Southeast Asian male skeleton as an American female skeleton. Because of the population differences in sexual dimorphism, race or ethnicity must be determined *before* sex can be determined.

It is not unusual to have forensic and archaeological cases in which the determination of sex was not clear cut or the data seemed to be conflicting. Take the case of Wenu-hotep, the mummy of an ancient Egyptian who lived about 2,500 years ago and now resides in a midwestern museum.

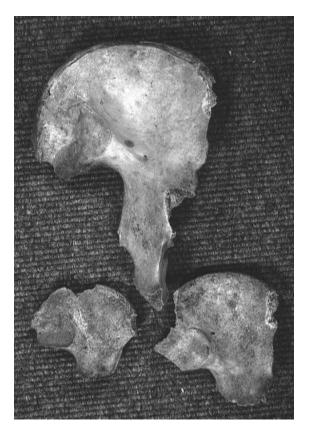

Figure 35 Bones of the pelvis are very important for determining age and sex from childhood to adulthood; both size and shape change. (Photo courtesy of R. B. Pickering.)

According to hieroglyphs on the coffin, the mummy was female. However, in Egyptology, checking to see if the mummy and the coffin actually go together is always necessary. Sometimes the ancient Egyptians put their relatives in other people's coffins and sometimes antiquity dealers put good mummies in good coffins to raise the selling price. On examining the fullbody x-rays of Wenu-hotep, it was noted that the mandible was broad and the skull had a prominent brow ridge. Both these characteristics suggest that the person was male, not female (Figure 37). X-rays of the pelvis were inconclusive. Subjecting the wrapped mummy to a CAT scan solved the problem. The pelvis presented clear female characteristics. Moreover, the CAT scan was capable of creating images of the soft tissue. The presence of desiccated breasts and lack of male genitalia clearly defined the sex. Although this case is archaeological, it demonstrates the need to look at the entire skeleton, not just one or a few features. Table 2 identifies differences in the pelvis in males and females.

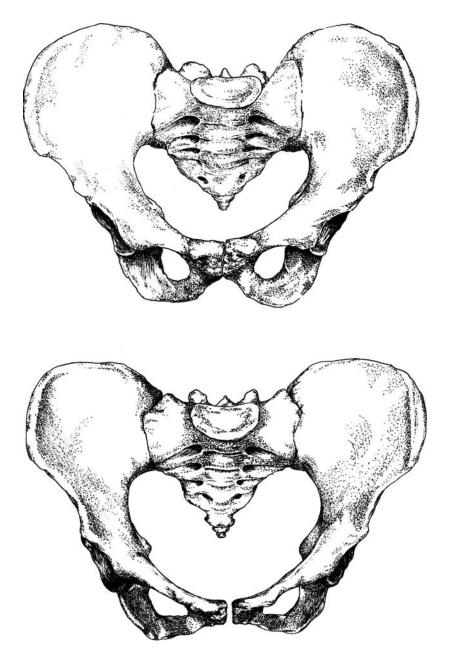

Figure 36 Top, the male pelvis has a smaller pelvic inlet and generally is narrower than the female pelvis. Bottom, the female pelvis has a broad, rounded pelvic inlet and a broader sacrum, relatively. (Drawings courtesy of L. Schulzkump, MD.)

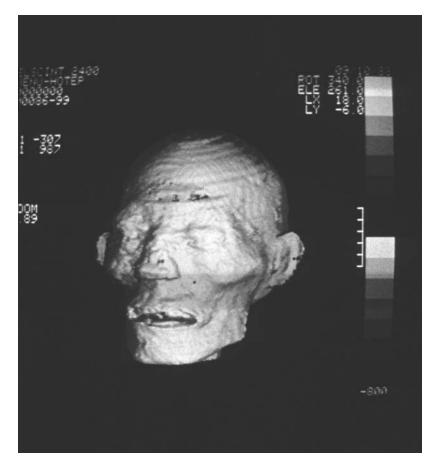

Figure 37 CAT scan reconstruction of the mummy Wenu-hotep suggests a face with a broad, masculine chin. However, soft tissue on the mummy definitely identified the sex as female. (Photo courtesy of R. B. Pickering.)

The skull is the next most reliable skeletal indicator of sex. Males tend to have larger and more rugged skulls than do females. Usually, a large supraorbital ridge, long and broad mastoid processes, and a rugged nuchal region of the occipital bone are indicators of the male sex. In contrast, female skulls are more gracile, meaning they do not present the heavy bony development of male skulls. As mentioned earlier, the mandible also represents sexual differences. Males tend to have broad, "squarish" chins while females have more "V-shaped" chins (Figure 38). Although the common wisdom is that the skull is the most important feature of the skeleton, using it alone to determine sex is much less accurate than using only the pelvis. Again, the best technique is to use all the available bones (Table 3).

| Trait | Male | Female | |
|-------------------------|------------------------|----------------------|--|
| Symphysis | High, narrow | Low, wide | |
| Subpubic angle | V-shaped | U-shaped, round | |
| Obturator foramen | Large, ovoid | Triangular | |
| Sciatic notch | Narrow, deep | Wide, 70–90 degrees | |
| Sacroiliac articulation | Large, straight | Small, oblique | |
| Ilium | High, vertical | Wide | |
| Sacrum | Long, narrow, straight | Short, broad, curved | |
| Pelvic inlet | Heart-shaped | Circular, elliptical | |
| Acetabulum | Large | Small | |

Table 2 Sexual Characteristics of the Pelvis

Modified with permission from Krogman, M. M. å *e Human Skeleton in Forensic Medicine*, 2nd ed., Springfield, IL: Charles C Thomas, 1973, 129.

Long bones also differ between males and females; however, the differences are subtle and are identified primarily through measurements and statistical analysis. Both the length and diameter of the bones are measured and, when compared to charts derived from many skeletal measurements, can give an indication of sex. Experience is the only way to learn to accurately make those measurements. The diameters of the heads of the humerus and the femur have been shown to be very useful. Unfortunately, these parts of the skeleton are delicate and are often damaged if not properly handled.

Unfortunately, the pelvis and skull are not present in every forensic case. If these bones are not available, the determination of sex is going to

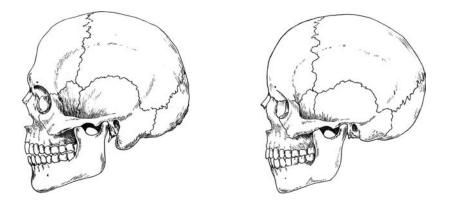

Figure 38 The skull on the right has a smoother, more rounded vault and a smaller chin; it is female. The more rugged skull on the left has male characteristics. (Drawing courtesy of L. Schulzkump, MD.)

| Trait | Male | Female |
|---|------------------|----------|
| Supraorbital ridge (ridge above the eyes) | Robust | Gracile |
| Occipital protuberance (base of skull) | Robust | Gracile |
| Mastoid processes (bony process behind ear canal) | Long, broad | Short |
| Chin | U-shaped, square | V-shaped |

Table 3 Sexual Characteristics of the Skull

Modified with permission from Krogman, M. M. à *e Human Skeleton in Forensic Medicine*, 2nd ed., Springfield, IL: Charles C Thomas, 1973, 115.

be tentative, not definite. In such cases, the forensic anthropologist will use as many techniques as necessary to make the determination. In some cases, DNA testing for sex may be appropriate. However, if there are no clear results, it is better to acknowledge this rather than to force the skeleton into one sex or the other, as forcing the determination may cause an error.

Question 8: What Is the Age?

The age determination provided by a physical anthropologist will be a range, for example, 2 to 3 years, 15 to 17 years, or 50+ years. There are no skeletal clues that allow a specific age, such as 12 years or 25 years. If you get such a determination, you should be suspicious. Trying to be too precise is likely to result in being inaccurate. For example, if the anthropologist tells you that the age range is 17 to 19 years, that response is a more accurate determination than if the anthropologist tells you the person is 18 years of age and other possibilities are ignored.

Determining age partially depends on the general age of the skeleton. The younger the individual, the narrower the age range; the older the person, the wider the range. The reason for this sliding range is simple. When very young, there are many biological changes going on in the soft tissue and bones of the body that occur at fairly regular times and rates. As a person reaches biological maturity, the number and rate of developmental changes goes down and the body is in a maintenance mode. As one enters the 40s, 50s, and older, regular changes are less common, but degenerative changes can occur. Although some of these are regular, many are related to the person's own life history.

Age determination is most accurate for infants and children. Under 3, age can be given in a 3- to 4-month range. For children 3 to 15 years of age, the range increases to 6 to 18 months. Between about 15 and 25 years, the range may be 1 to 3 years. After about 35 to 40 years, age estimates may be given in 5 to 10 year spans.

One of the keys to differentiation between the skeletons of children and adults is the presence of the epiphyses. Epiphyses are growth centers that occur in all bones but are most evident on long bones. These epiphyses are separated from the shafts of the bones by an epiphyseal plate made of cartilage. During decomposition of the body, cartilage is lost and the epiphyses may separate from the shafts of the bones. If the shafts have no bone ends attached, then you are looking at a child's skeleton. Because these epiphyses fuse to the shafts of different bones at rather specific ages, the areas of fusion help to pinpoint a child's age. It is necessary to identify the sex of a child's skeleton when estimating age because a girl's epiphyses close at an earlier age. Identifying these changes is one more reason why it is essential to have a forensic anthropologist involved. It is probable that no one else will be able to make this age determination (Figure 39).

Dental development is another important indicator of age. Particularly in the young, teeth provide some of the best age indicators, but they also can be difficult to identify. Up to the age of about 6, children have only deciduous teeth. From age 6–13, there will be varying combinations of deciduous and permanent teeth. After age 13, only permanent teeth are found, but not all are immediately visible. The third molar usually erupts at about age 17 (Figure 40). X-rays of the maxilla and mandible in children show the unerupted teeth and can give an accurate age determination. The time of eruption of these teeth, combined with the completion of root formation of the permanent teeth, give a good indication of age up to about 25. Many charts are available for determining age from teeth (Table 4). You will need

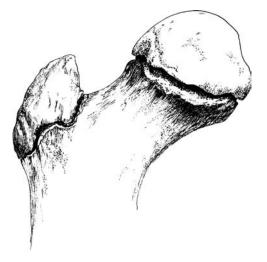

Figure 39 This drawing shows the femur at the stage at which the epiphysis for the head and greater trochanter are not fused. (Drawing courtesy of L. Schulzkump, MD.)

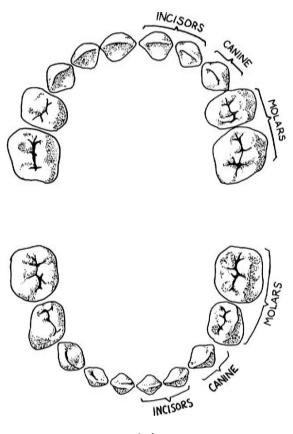

(A)

Figure 40 Deciduous (left side) and permanent (right side) teeth differ in size and shape. Care must be taken to recover all portions of the dentition in order to assure accurate aging. (Drawing courtesy of L. Schulzkump, MD.)

either a forensic anthropologist or an odontologist to interpret dental findings accurately. After age 25, developmental changes have virtually stopped and deterioration begins. Evidence of wear, deterioration, and type and style of dental restoration may be used as gross indicators of age.

The skull can be helpful in determining age as well. The sutures in the vault of the skull are the edges where the separate bones are joined. In infancy, the sutures are wide open and large fontanels are present on the top of the skull. The posterior fontanel closes by the end of the first year and the anterior fontanel is closed by the end of the second year. The other sutures are less well defined; however 10 sutures ectocranially (outside surface) and endocranially (inside skull surface) can be identified. Although the regularity of suture closure differs between endo- and ectocranial sutures, they are

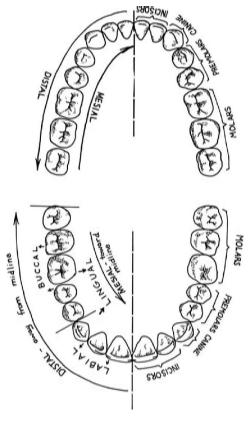

(B)

Figure 40 (continued)

still useful. These will close or fuse in a relatively consistent pattern and this pattern can give an age range. The problem is that this range is quite broad and provides only an estimate rather than a definite age (Figure 41).

The pubic symphysis, which is the surface of each of the pubic bones that meets in front (Figure 42), also can be used to estimate age and is most important in adults. The configuration of the face of the symphysis varies with age. A number of charts have been developed that predict age range based on the configuration of the symphysis. Some of the first aging standards were based on medical school cadavers, which tended to emphasize the older ages and consisted of people who may not have been in good health. The need to identify Americans killed in World War II led to a study of the aging changes in the pubic symphysis. Coming from the military context, most of the remains were young (17 to 25 years) and almost exclusively male. In recent decades, new studies have focused on symphyseal age changes

| Tooth | Eruption | Root Completed |
|------------------|---------------------|----------------|
| | Deciduous dentition | |
| Maxillary teeth | | |
| Incisor 1 | 7.5 months | 1.5 years |
| Incisor 2 | 9 months | 2.0 years |
| Canine | 18 months | 3.25 years |
| Milk 1 | 14 months | 2.5 years |
| Milk 2 | 24 months | 3.0 years |
| Mandibular teeth | | , |
| Incisor 1 | 6 months | 1.5 years |
| Incisor 2 | 7 months | 1.5 years |
| Canine | 16 months | 3.25 years |
| Milk 1 | 12 months | 2.25 years |
| Milk 2 | 20 months | 3.0 years |
| | Permanent dentition | |
| Maxillary teeth | | |
| Incisor 1 | 7–8 years | 10 years |
| Incisor 2 | 8–9 years | 11 years |
| Canine | 11–12 years | 13-15 years |
| Premolar 1 | 10-11 years | 12-13 years |
| Premolar 2 | 11–12 years | 12-14 years |
| Molar 1 | 6–7 years | 9-10 years |
| Molar 2 | 12-13 years | 14-16 years |
| Molar 3 | 17-21 years | 18-25 years |
| Mandibular teeth | | |
| Incisor 1 | 6–7 years | 9 years |
| Incisor 2 | 7–8 years | 10 years |
| Canine | 9-10 years | 12-14 years |
| Premolar 1 | 10-12 years | 12-13 years |
| Premolar 2 | 11-12 years | 13-14 years |
| Molar 1 | 6–7 years | 9-10 years |
| Molar 2 | 11-13 years | 14-15 years |
| Molar 3 | 17-21 years | 18-25 years |

 Table 4
 Growth Chronology in Human Dentition

Modified from Wuehrmann, A. H. and Manson-Hing, L. R. *Dental Radiology*, 2nd ed., St. Louis: C. V. Mosby, 1969, 258.



Figure 41 The ectocranial sutures are easily seen; however, they provide only a broad age estimate. (Photo courtesy of R. B. Pickering.)

in females. A complicating factor in using these changes in females is that childbirth causes irregular wear and tear on the pubic surface. There are two implications here: first, it is inappropriate to use the male standards to determine the age of the female symphysis, and vice versa; and second, the irregularity of change resulting from giving birth (or not having given birth) creates more variable changes on the symphysis and, therefore, makes accurate age estimation more difficult. This technique requires a great deal of experience because the changes are subtle.

Two other areas of the body deserve special mention when discussing epiphyseal fusion. The appearance and fusion of epiphyses on the iliac

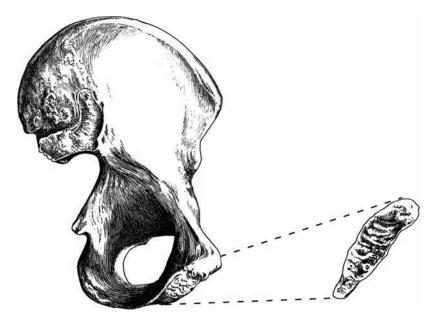

Figure 42 The pubic symphysis is very delicate, but it provides one of the best estimates of age on the entire skeleton. (Drawing courtesy of L. Schulzkump, MD.)

crest of the pelvis and medial end of the clavicle are used to produce an age estimate for the age range between 18 and 35. The difficulty is that the epiphyses, like all such portions, are relatively small, yet they occur on what generally looks like an adult skeleton. It is important that the clavicles and pelvis be examined in the field to see if the epiphyses are there. If they are present but not fused, special care should be taken to collect and label them.

A final age indicator is the amount of arthritic change found on the skeleton. Unlike epiphyseal fusion and the other indicators discussed so far, arthritis is a degenerative change that is specific to the individual. The changes can be affected by variations, such as sex, weight, occupation, diet, activities, injuries, and culture. Rates of degenerative change will not necessarily be consistent. Therefore, these changes should only be used as a general indicator of age. For example, no degenerative change probably indicates a young adult. Severe arthritic lipping probably, but not always, indicates an older adult. Changes on the vertebrae are more reliable than changes on the long bones, but all are relative (Figure 43).

To determine age, it is necessary to look at the teeth, the skull, the vertebrae, the pelvis, and the long bones and make your estimate based on all the indicators you find. And it will be an estimate as you need more information than just skeletal remains to be exact.

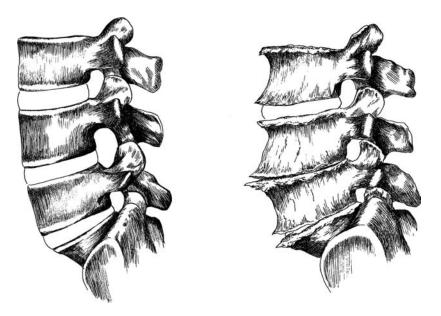

Figure 43 The section of spine on the right shows bony lipping and a slight flattening associated with spinal arthritis. The segment on the left represents the lower spine of a young healthy adult. (Drawings courtesy of L. Schulzkump, MD.)

Question 9: What Is the Stature?

An experienced physical anthropologist can estimate the height of an individual if complete long bones are present. This is done by accurately measuring the long bones and comparing these measurements to charts based on regression formulae that have been developed after many measurements of skeletal remains (Figure 44). Long bones of the legs provide a more accurate estimate of height than long bones of the arms. It is necessary to know both the race and sex of the skeleton when using the charts because the charts differ for the sexes within each racial category. To some extent you also need to know the age of the person because we all begin to lose some height in our 50s as intervertebral disks begin to degenerate. Even after accurately doing these measurements, the figure for the height will be an estimate and can only be given as a range. The charts give a mean height from long bone measurements; your individual could be an inch taller or shorter than that mean. If your "expert" gives a specific height, be suspicious. A range is the only thing that can be accurately determined because each formula has its own error range.

Although more difficult to analyze and less accurate, broken long bones or specific portions of long bones also can be used to estimate height. There are formulae for estimating long bone lengths from fragments of bones. The



Figure 44 Measuring long bones such as this femur allows the anthropologist to estimate the height of an individual. (Photo courtesy of Rick Wicker/DMNH.)

chance of error in determining stature from partial remains is even greater because you are basing an estimate of stature on an estimate of long bone length. Although not the best situation, this technique may be the best available, particularly in cases where bodies have been severely traumatized. It borders on the impossible to determine an individual's weight from skeletal remains. Weight fluctuates throughout life. It also looks different on different people. For example, two people may have the same weight, but if one is athletic and muscular while the other is sedentary and overly fat, they will carry their weight differently and may not be perceived in the same way. Some experts will give a weight range based on height, sex, and robusticity of muscle attachments. If they apply the WAG (wild-assed guess!) principle they can come up with a possible weight.

Question 10: What Are the Individual Characteristics of the Remains?

After all this analysis, what do you know? You have estimates of the class characteristics concerning sex, age, race, and stature that place your subject in a specific group, but you still have not answered the question of who this person is.

The previous questions pertained to biological "class" characteristics: the class of 21-year-old females, the class of males with a particular height. As important as these features are, each person also has unique traits that "individualize" one person from another. For living people, the shape of the face, color and style of the hair, or eye color may be among the traits by which we identify people. The skeleton also provides individuating characteristics that can be important in determining identity.

Dental changes including teeth missing before death and dental reconstructions are different in each person. Dental x-rays that match your subject give an identification. Skeletal changes including evidence of fractures during life, reconstruction of the skeleton including surgical implants such as screws, plates, and prostheses, and congenital anomalies can lead to almost certain identification (Figure 45 and Figure 46). Arthritic changes that can be compared on x-rays taken during the subject's life with x-rays of the skeletal remains also can make identification probable.

Any pathologic changes on the remains may aid the identification process. Take, as an example, the case of a man who detonated a case of dynamite under his car. Previously he had told friends that he was planning to be picked up by a spaceship. After the explosion, most of the remains and parts of his car were found scattered over several hundred yards of mountain cliff and canyon. The recovery team was able to find a license plate that identified the car and the owner, but the body was so incomplete and mangled that visual identification was impossible. The team did find most of his calvarium, which provided eye and hair color. His maxilla was edentulous and no dental plate was found, so dental identification was not possible. One

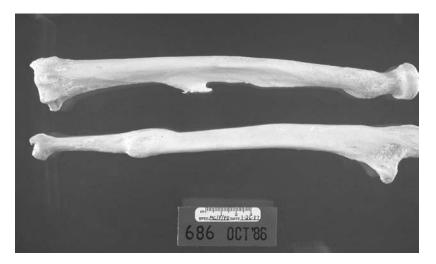

Figure 45 This person suffered from a fracture of both bones of the forearm. Although it healed, deformity from the fracture is clearly visible. (Photo courtesy of R. B. Pickering.)

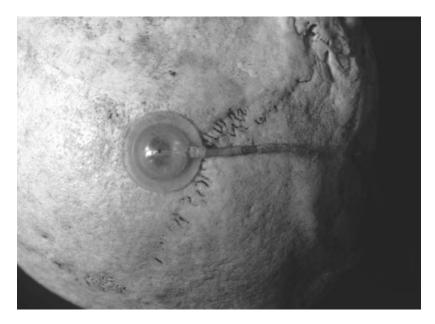

Figure 46 A cranial shunt is an example of a surgically implanted appliance that provides a clue to the person's medical history. (Photo courtesy of D. H. Ubelaker.)

critical part, his left hand, was found. The middle and distal phalanges of his left index, middle, and ring fingers had been surgically amputated. Driver's license records provided information that the owner of the destroyed car had identical hair and eye color as our subject. Hospital records of the suspected subject confirmed that he had identical finger amputations. Our identification was complete.

Certain kinds of illnesses that occur during life leave marks on bones that can give hints for identification. Bone infections, tuberculosis, rickets, scurvy, and some other diseases will leave permanent bony deformities that are different in each individual. Most of the people who have suffered from these diseases will have x-ray records in hospitals and physicians' offices. Comparing after-death x-rays with their medical records can help in identification.

An experienced anthropologist can often identify handedness by examining the bones and muscle attachments in the upper extremities. The length and circumference of the long bones of the dominant arm tend to be slightly larger than those in the other arm. Although this does not give specific identification, it does give you one more piece of evidence in your investigation.

Summary

If you are the investigator who gets the call from someone who has just discovered some human bones, your investigation should answer these 10 questions in sequence. It is the only way to ensure that your investigation is complete and that you have gained all possible information from these bones. Expert assistance to answer these questions is the best way to ensure a reliable outcome to your investigation:

- 1. Is it bone?
- 2. Is it human?
- 3. Is it modern?
- 4. What bones are present?
- 5. Is more than one person present?
- 6. Can cultural affiliation be determined?
- 7. What is the sex?
- 8. What is the age?
- 9. What is the stature?
- 10. What are the individual characteristics of the remains?

Will the expert who helps you answer these questions identify your subject? No, that is your job. However, this expert is the only one of your team members who can give information that will enable you to narrow your investigation to known missing persons that fit all of the identified characteristics.

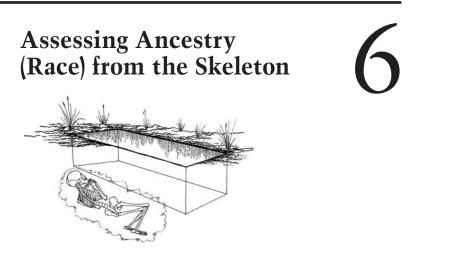

George W. Gill

The determination of ancestry (race) from human remains, as mentioned briefly in the preceding chapter, is a very important step in the identification process. Whether the decedent is a Native American, a white, or a black is important information to know in order to begin the process of screening missing persons' records. Just as determination of age, sex, and living stature can help narrow the number of records, so does knowledge of the major human population to which the decedent belongs. In fact, traditionally the four "pillars" of the skeletal identification process have always been the determination of *sex*, *race*, *age*, and *stature*.

For two reasons this separate chapter on assessing ancestry has been created, apart from the coverage of sex, age, and stature mentioned in the last chapter. First, establishing ancestry from bones, and other remains, is a more subtle and difficult process than determining, for instance, sex. Sex is a discrete, clear-cut condition in nature (either male or female) while populations and races follow a gradual gradient from one to the next, often without clear-cut lines of separation. Second, the entire concept of race today has become a socially and politically charged issue. Therefore, its utility both within science and within society has been questioned. Ironically, however, at the same time that this debate is going on among social science academics, concerning the reality and utility of the race concept, new discoveries are coming along each year that make race assessment from individual remains a more and more precise scientific process. In fact, research in this area is advancing faster than in the other areas, such as aging, calculation of stature, or sex determination.

What Is Race, Ethnicity, or Cultural Affiliation?

Most dictionaries provide adequate definitions of race and so do some textbooks of physical anthropology and human variation. Races (whether within Homo sapiens or other species) are always a "subdivision of a species," and they can be either major or minor subdivisions. Most definitions state that a race is a population that can be distinguished as a more or less distinct group by genetically transmitted physical characteristics. Within species of mammals, such as wolves or members of the deer family, for instance, the major subdivisions are called subspecies. Within Homo sapiens, the major subdivisions have historically been called major or geographical races. Examples would be those major groups, such as the caucasoid peoples of Europe and the negroid peoples of Africa. Local subdivisions, of course, occur within these (such as the Pygmies of central Africa and the northwestern Europeans of western Europe) and these have actually been given the name local races. Members of some of these local races, and the even smaller tribal or village populations within them, are sometimes difficult to discern from members of neighboring, related populations both visually on the living people and skeletally on the deceased ones. Thus, these minor distinctions between people have not become an important part either of society's assessment of a person (as reflected in the records) or of the forensic physical anthropologist's research focus or case work. Forensic anthropology attempts to describe human remains in the same terms as living people are described by society; that is, in this case by the major racial terms of white, black, East Asian, Native American, and so forth.

People often ask how many major or geographical races are recognized by scientists and what are the correct names for them. The answer is that there is not perfect agreement among physical anthropologists on these major categories. The East Asian peoples and the Native Americans, for instance, have been separated on two distinct continents for at least 11,000 years and yet share many physical traits in common due to their common ancestry. Therefore, some anthropologists classify them together as "mongoloid peoples" and others split them into two separate geographic races (East Asian, Native American) based on the traits that do differ between them.

Many forensic anthropologists recognize six geographical races: Polynesians of the Pacific Islands; Native Americans of North, South, and Central America; australoid peoples of New Guinea, aboriginal Australia, and Melanesia; east Asian or mongoloid peoples of Korea, China, Japan, and other regions of eastern Asia; whites or caucasoids of Europe, west Asia, and north Africa; and the blacks or negroids of sub-Saharan Africa. Terminology for these major human populations also varies. The leading handbook in human osteology (i.e., human bone studies) sticks to the traditional terms (caucasoid, mongoloid, negroid) while one of the most popular recent forensic anthropology textbooks has adopted the more current, politically correct terminology of Asian, white, black, Native American. In case reports, the forensic anthropologists normally present findings in the terminology most familiar to law enforcement and the other members of society (i.e., black, white, Native American, Asian).

Ethnicity is a more complicated matter than race and often involves language, culture, and religion, as well as biology. Culture means the ideas, customs, and life ways of a people, those attributes that are transmitted by tradition and not by genetics. In the broadest sense, then, culture includes both language and religion, but it also encompasses many other learned behaviors as well (e.g., art, music, foods, marriage customs, etc.).

Ethnic groups in the United States, such as the Hispanics, African Americans, and Jewish Americans are actually defined by their cultural identity more than by their ancestry. Yet, in almost all cases, ancestry is a distinctive part of the mix as well. Because most Hispanics in the United States are also *mestizo* (a blend of Spanish and Mesoamerican Indian) they show a distinctive blend of Native American and caucasoid traits that makes their skeleton identifiable forensically. Those that are entirely or almost entirely Spanish will, of course, not be distinguishable skeletally from other caucasoid peoples (but are usually classified in society as "white" as well).

Most African Americans derive about 75 percent of their genetics from sub-Saharan African populations (and are 25 percent northwestern European). They, in fact, are not classifiable as African American without some discernable black African ancestry. Therefore, members of this ethnic element are almost as readily identifiable skeletally as are the unmixed members of the major racial populations (but show a pattern of traits from *two* major populations instead of one).

At the other extreme in the culture–biology mix among American ethnic groups are the Jewish Americans. Even though most Jewish Americans trace their ancestry to the ancient Hebrews of the eastern Mediterranean, they are defined by their religion. This means that some Jews have no Hebrew ancestry at all (e.g., recent converts), and some others who do have some Hebrew ancestry still have received more genes from non-Jewish ancestors than from ancient Hebrew ones. This is further complicated by the fact that the original Hebrew peoples were skeletally nearly identical to other eastern Mediterraneans. Skeletally, American Jews are essentially indistinguishable from other white Americans; that is, they may be ethnically distinct, but are racially caucasoid.

Even though *cultural affiliation* usually leaves few indicators on the bones, sometimes it does leave clear, important ones. Extreme wear and other conditions of the teeth can almost always help distinguish the skeletons of prehistoric Native Americans from those of whites. Carving and decorating of teeth and sometimes the artificial shaping of heads are also permanent indicators of social statuses and cultural practices during life. Skeletal injuries, pathologies such as arthritis, and other markers of activity or occupation may indicate cultural affiliation. Items buried with a person can sometimes reveal things about their lifestyle, but they are also subject to falsification. When clear indications of cultural affiliation or lifestyle do occur on skeletons, they can be very helpful in establishing identity, just as much as the genetically produced skeletal characteristics. Figure 47 shows not only different cultural affiliation for the two skulls (by the different patterns of dental wear), but also different physical traits indicative of ancestry. As mentioned in Table 5 and illustrated in Figure 47, the Native American has wider cheekbones (and

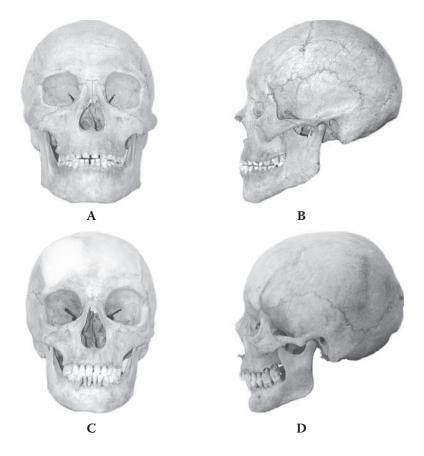

Figure 47 Frontal view (A) and left lateral view (B) of a Plains Indian male showing the extensive tooth wear common to prehistoric and early historic Native Americans. This contrasts with the culturally influenced condition seen in the frontal view (C) and left lateral view (D) of an American white female whose skull shows only quite limited dental wear. (Photos courtesy of Rick L. Weathermon.)

| | Native | | | |
|-----------------------|------------------------|----------------------|--------------------------|------------------------|
| Trait | American | White | Black | East Asian |
| Skull shape | Short, medium | Long, medium | Long, narrow | Short, broad |
| Skull height | Low | High | Low | High |
| Nose form | Medium | Narrow | Broad | Medium |
| Nasal bones | Medium | Large, high | Medium, low | Small, flat |
| Nose projection | Low | High, prominent | Low | Very low |
| Lower nasal margin | Medium | Sharp, long spine | Dull, reduced spine | Medium |
| Nasal profile | Concavo- convex | Straight | Concave/ straight | Concave |
| Face breadth | Wide | Narrow/ medium | Medium | Very wide |
| Cheek bones | Prominent, angled | Reduced, curved | Reduced, angled | Prominent, angled |
| | suture | suture | suture | suture |
| Mouth projection | Moderate | Reduced | Extreme | Moderate |
| Palate shape | Elliptic/ parabolic | Parabolic | Hyperbolic/ parabolic | Parabolic/ elliptic |
| Incisor form | Shovel-shaped | Blade | Blade | Shovel-shaped |
| Orbital form | Rhomboid | Rhomboid | Round | Round |
| Lower jaw | Robust | Medium | Thin | Robust |
| Chin | Blunt | Prominent | Reduced | Blunt |

Table 5 Racial Traits of the Skull—Assessing Ancestry

Modified from G. W. Gill, in *Forensic Osteology*, 2nd ed., ed. K. J. Reichs. Springfield, IL: Charles C Thomas, 1998, 300.

a less curved suture below the eye orbits) than the white, and the lower jaw is heavier. Also obvious from the Figure 47 photographs is a curved (concavoconvex) nasal profile of the Native American and a straight profile for the white. Even more obvious is the sharp lower margin of the nasal openings (with a long nasal spine) for the white and a medium/dull lower margin for the Native American with a much less prominent nasal spine.

What Methods Are Used to Establish Ancestry/Race from Bones?

Methods very similar to those used to determine sex from an unknown skeleton can also be used to determine race. That is, observations of the shapes of bones and also precise measurements of the skull and certain long bones can produce reliable results in the hands of well-trained forensic anthropologists. One big difference between race assessment and sex determination is that the best area of the skeleton for sex determination is the pelvis (and the skull is the second best area), while the best area of the skeleton for race assessment is the skull (and the pelvis is of little value). Particularly, the delicate bones of the mid-face (nose, palate, cheekbones) are the most valuable in assessing race. During body recovery, great care should be taken to preserve those thin bones of the face. The thigh bone, or femur, is also important in race assessment as well as sex determination, and calculation of stature. Preserving this bone for thorough study is important for many reasons.

Table 5 lists some of the common skeletal traits of the skull and face that are useful to forensic anthropologists because they vary significantly according to major geographical race. Only the major human populations common to North America are listed in Table 5 because, within the continental United States, at least, Polynesian peoples and Australian natives, and other australoid peoples, are only infrequently encountered in forensic contexts. It will be noted in the table that a fair number of traits are the same for the Native American and East Asian populations. Clearly, it is justifiable to combine them into a single "mongoloid" geographical race, as many authors do. Yet, they have occupied two separate continents for over 11,000 years and, therefore, have developed some differences as well (e.g., head form, nasal profile). So, it is likewise justifiable to place them in separate major geographical races (and as our society does this, so do most forensic anthropologists).

Precise measurements of the skull vault and face, using standard sliding and spreading calipers, can also be fed into discriminant function formulas that predict major racial affiliation. An important extensive database of skull measurements from skeletons from all over the world continues to be compiled at the University of Tennessee. A computer program based on the thousands of measurements in this database is available to forensic anthropologists. It is called FORDISC and the most recent updated version of it is FORDISC 3.0. It will match an unknown skull to the most likely population of origin. Sometimes surprising precision (local racial population identity, etc.) can be attained with this system. Skulls that are atypical for their population or from a poorly documented population may be misclassified by the FORDISC program. Many experienced forensic anthropologists have found that a combination of these metric (measurement) methods and the nonmetric (visual) ones, like those listed in Table 5, is the safest and best approach.

How Accurate Are Assessments of Ancestry/Race from Bones?

Law enforcement personnel sometimes ask, "How accurate is racial assessment from a skeleton?" In short, the forensic anthropologist can answer, "Quite accurate." This is for a number of reasons. First, North America has an almost unique history that allows race to be a bit more "biologically real" than in many other parts of the world. People have come here from widely separated regions of the planet (west Africa, northwest Europe, east Asia) where human populations have evolved different physical traits to allow adaptation to very different conditions (mostly climatic differences). Furthermore, they came to America without a lot of the "intermediate" populations being well represented. This makes the major races in North America look more distinctly different from each other than they might in most "Old World" areas (Europe, Asia, Africa) where all of the intermediate populations are represented, often forming a very gradual transition from one major population to the next.

In most parts of North America, where most people can identify themselves clearly within one major racial population or another, and where these populations are rather distinct from one another (Native American, white, etc.), a well-qualified forensic anthropologist can be very accurate in race assessment. As with sex determination, the experienced forensic anthropologist expects to almost never "misclassify" a skeleton as to major racial affinity. If a set of remains is too fragmentary (e.g., missing the facial skeleton) or otherwise too problematic to allow an accurate assessment, the anthropologist may choose not to offer an opinion. That kind of professional caution also helps keep the success rate high.

Some of us in forensic anthropology have explained to our students, who have also asked about the accuracy of assessing ancestry, that if you can tell racial identity on the living person, then you can be just as accurate (or more so) from the boney skeleton. It is true that skin color, hair form, shape of the lips and eyes are useful, and these traits are completely gone from bony skeletons. However, many of the skeletal traits listed in Table 5 are just as revealing of ancestry (to the well-trained forensic anthropologist) as those various soft tissue traits and there are more of them to look at.

Over the years I have personally encountered two cases where my own assessment of ancestry from the skeleton was more accurate than the personal records on the living individual compiled by law enforcement. One was a transient laborer from a community where those who worked with him had thought he was Hispanic. My examination of his skeleton revealed caucasoid traits without any sign of Mesoamerican Indian characteristics. I explained to law enforcement that this is certainly possible in the case of some Hispanics, but would be unusual for the Hispanics in that area. They went back to the community to check more thoroughly because sex, age, stature, and some distinctive physical traits clearly fit the decedent. More thorough research revealed that he had been a dark complexioned individual of Italian descent and not of Hispanic origin at all.

The other case was a difficult one because the well-preserved skull revealed a very clear pattern of caucasoid ancestry, but with two traits that strongly suggested Native American affinities. I had two other well-qualified forensic anthropologists also examine the cranium. Two of us concluded "white" ancestry and one said Native American (based especially on one of the two traits that admittedly would have been rare for an American white). Later the individual was identified. He was a Native American from a neighboring reservation. I saw a picture of him and he was dark and appeared fairly "Plains Indian" on the photo. As one of the two who had called him "white," I was shocked and I asked for his tribal genealogy record. All agencies cooperated and the records showed him to be of 25 percent European ancestry. I expressed interest in documenting this case for the forensic record as he was only 25 percent white, but showed well over 75 percent caucasoid skeletal traits. In the ensuing investigation a relative came forward and confessed that the tribal genealogy record was incorrect and that the decedent was in fact, of 50 percent white ancestry. This certainly made it easier to understand the pattern of traits found on the skull (and made two of us feel a bit relieved). It is also revealing that the skeletal profile on the decedent cast more suspicion on the veracity of the tribal records than did the young man's physical appearance when he was alive.

Conclusions

Clearly, the main reason many social scientists today are questioning the race concept and striving for new terminology for the major human population groups is a fear of racism. They believe that too much focus on racial variation might lead to racist thinking and that the old racial terms contribute as well because they carry too much baggage from a racist past. They are also unaware of any positive value in continuing to view human variability through a "racial lens" as they call it. Even though some of their fears have some basis in past human events, it would seem basically foolish to assume that racism today should arise from a focus on physical race differences any more than sexism should emanate from a focus on physical sex differences. The truth is that a recent focus on the physical differences between women and men has led to great strides in women's health. Some medical researchers today are also finding that the same sort of attention to human population differences in physiology is leading to new and more effective approaches in diagnosis and treatment of minority disease problems. So, not only does a knowledge of race and racial differences lead to positive identification in forensic science, but it helps fight disease more effectively among minority patients, who for too long have been overlooked when they were perceived as "biologically identical" to middle class whites.

It is because of the forensic anthropologists' realization of the abovementioned important applications of knowledge about racial variation, as well as a keen appreciation for the "beauty" of race and races as an evolutionary adaptive mechanism to differing climates that leads the vast majority to reject the "race denial" approach of many other contemporary social scientists. Even those forensic anthropologists who do reject aspects of the race concept as overly simplistic and do not particularly like the existing terminology for the major stocks of *Homo sapiens* know that they can work within that framework and provide answers that law enforcement understands and needs. Forensic anthropologists continue to serve law enforcement with clear answers on race that serve society in the important function of solving crimes by assisting with positive identification of unknown skeletons.



The first question asked whenever a body is discovered is, "Who was this person?" The second question is, "When did this person die?" It makes no difference if it is a fresh body or skeletal remains; you still need to know the answers to those questions. In forensic cases, that answer may be essential to obtain a conviction. Tying the time of death to a known victim's associates at that time points to possible identification of the perpetrator.

Recently discovered remains that still have flesh present certainly demonstrate that you are dealing with a forensic case and not a body from a historical period. A forensic pathologist's report will help you determine a probable cause and manner of death. In instances where the discovered remains are fully skeletonized, the question of whether this is a forensic case may be more difficult to answer. A thorough investigation, including an examination by a forensic anthropologist, will be necessary to make that determination and to identify a possible cause of death. In both circumstances the time of death question still must be answered.

Determining the time of death is almost always difficult. Unless you can find someone who observed the death, the only thing you can say for certain is that your subject died sometime between the time last seen alive and the time the body was found. Without a detailed examination, that is all you know. If the body is fresh, you can narrow your estimate to a fairly limited range of time. Several postmortem changes help refine the suspected range of time since death in recent cases. *Rigor mortis*, the stiffening of voluntary and involuntary muscles, usually starts in the small muscles and stiffens the major muscle groups in 4 to 8 hours. The entire body and trunk will stiffen in 8 to 12 hours. The rigor generally endures for 24 to 48 hours and then the body again becomes flaccid. Several things, especially heat, either external or internal, age, muscle development, and activity of the victim just before death, affect the onset and duration of rigor. Both a hot environment and

| Table 0 Estimating Thire of Death Dased on Rigor Mortis | | | | |
|---|-----------------|-----------------|--|--|
| Probable Postmortem | | | | |
| Observation | Interval | Range | | |
| Warm body—no rigor | 0–2 h | 0–5 h | | |
| Warm body—rigor progressing | 2-6 h | 1-8 h | | |
| Rigor fully established | 6–12 h | 1–24 h | | |
| Rigor disappeared | 18–36 h or more | 12-48 h or more | | |

Table 6 Estimating Time of Death Based on Rigor Mortis

Modified from Brady, W. J., Outline of Death Investigation, Oregon State Medical Examiners Office, 1982, 41.

increased body temperature due to fever or vigorous activity speed the onset of rigor. The onset of rigor is faster in the young and old, but slower in heavily muscled individuals. Having said this, however, it is important to emphasize that rigor mortis changes can only give you a range of time since death (Table 6).

Livor mortis, the gravity-produced settling of blood to dependent portions of the body, appears in pressure-free skin surfaces. This produces a color like a bruise. In areas where there is pressure on the body from contact with the ground or some other object, or from tight clothing, the skin remains blanched and white. This blanching gives useful information about the position of the body at the time of death. Livor mortis appears first as ill-defined blotches that coalesce and become evident in 1 to 4 hours. Over the next 3 to 4 hours, livor becomes well developed. After an additional 6 to 12 hours, the lividity becomes relatively fixed. Livor should never be used by itself to make a time of death determination; there are too many variables that affect the times of this settling.

Algor mortis, the loss of body heat, begins at death as the body's temperature falls to that of the surrounding environment. This temperature loss is caused by cooling due to convection, radiation, conduction, and evaporation. This loss is highly variable and depends on the body temperature at death, the sex of the body, the type of clothing on the body, how much skin is exposed, and environmental conditions, such as temperature, moisture, wind, time of day, and the surface on which the body is lying. With a fresh body, a rectal hypothermia thermometer can be used to measure core body temperature. However, there are many variables that impact the time since death prediction. It is extremely important to note all of the microenvironmental, contextual, and body observations on the report done by the coroner or medical examiner. The range becomes more inaccurate as the time interval since death increases.

If you are dealing with a badly decomposed body or one that is fully skeletonized, your range for estimation is much wider; in fact, determining the time since death involves an almost infinite number of variables that affect the rate of decomposition of a body. These variables can be fitted into two major categories: the body itself and the microenvironment in which it was found.

The Body

- 1. The first consideration is body size or mass. Large bodies take longer to decompose than small bodies.
- 2. The second important consideration is whether or not the body is intact. Just as in life, an intact skin surface protects a body from assault by noxious organisms. After death, decomposition begins around natural body openings; particularly the head, and then proceeds to areas of the body with the most tissue. If there are wounds on the body, there are more openings for organisms ranging from bacteria to insects to carnivores to attack, accelerating decomposition. If the body has been mutilated with parts severed from it, each small part will decompose more rapidly than if it was an intact body.
- 3. The third consideration is how the body has been handled after death. A nude body lying on the ground will decompose faster than a clothed body. Heavy clothing will slow decomposition more than light clothing. Wrapping a body in plastic or some other similar material will slow the process even more.

A buried body decomposes slowly. Burial in a cast-iron coffin will cause more delay than burial in a pine box, and both will be slower than if the body was buried directly in the ground.

Embalming the body severely retards the rate of decomposition—the purpose for which it was developed over thousands of years. In Chapter 4, we mentioned the discovery of residual pink flesh on the bones of Colonel Shy who had been buried 113 years previously. At the time of exhumation, his large and small intestines were still morphologically identifiable. His body had been both embalmed and buried in a metal coffin so decomposition was dramatically delayed.

Bones and hair are the last body tissues to disintegrate. President Zachary Taylor, "Old Rough and Ready," died in 1850, 16 months into his presidency. His death was attributed to acute gastroenteritis caused by food poisoning at a midsummer picnic. Due to a persistent rumor that he was poisoned, his body was exhumed for chemical analysis in 1991. At that time, 141 years after death, his hair and bushy eyebrows were still intact although the skin and soft tissue had decomposed. You will be pleased to know that no arsenic was found during this reexamination.

As bones decompose, they go through several stages. In the first stage, articular cartilage on the bone ends dries and cracks, then disintegrates. In the second stage, the bones themselves are "greasy." If bones are found that have a splotchy brown discoloration and a greasy texture, it generally means that fat is still present in the bones and that the bones are from a recent death that occurred months, not years ago. In the next stage of decomposition, the bones blanch and whiten. Finally, the bone cracks and exfoliates, and the surface flakes off. Postmortem cracks naturally develop in teeth after death and sometimes have been mistaken for antemortem fractures.

The color and appearance of old bones are indicators of the amount of time that has passed since death. but they are far from definitive. These changes can give only a general indication of whether the bones have been exposed to the environment for a long time or a relatively short time. Bones exposed to air and sunlight blanch more quickly. Buried bones take on the color of the material in which they are buried. In fact, a single bone may show different stains if it is partially exposed and partly buried. In that situation, the best stage of bone preservation is the most reliable indicator of time of exposure. The environment itself will affect all these changes.

The Microenvironment

The variables directly associated with decomposition of the body are relatively straightforward compared to the variables from the microenvironment that affect the rate of decomposition.

- 1. The time of year when the body is exposed dramatically affects decomposition. Cold weather slows the rate; hot weather accelerates it. Frozen bodies do not decompose, as we know from recovered bodies that have been preserved in ice; however bodies that thaw after being frozen for a long time decompose rapidly. At high elevations with frequent temperature extremes, repeated freezing and thawing accelerate decomposition. High humidity also accelerates decomposition.
- 2. Exposure of the body to direct sunlight hastens decomposition. Shaded areas are cooler and slow the rate.
- 3. A buried body will decompose more slowly than one found on the surface, yet acidic soil and high soil moisture content will accelerate decomposition of buried bodies. These were the conditions that existed when Japanese graves were exhumed on Yap Island in 1980. It was found that skeletal remains buried in late 1944 and early 1945

had almost completely decomposed. The only things found in 12 graves were tooth crowns and a few long bone slivers. The opposite occurred in western Illinois. A 7,000-year-old neonatal skeleton that had been buried in dry, nonacidic soil was exhumed in good condition. A body submerged in water will decompose more slowly than if exposed on the ground surface, unless it is attacked by sharks, fish, or crustaceans. The FBI pulled a virtually intact body from a northern lake where it had been submerged for 30 years in water at a temperature of 36 to 38°F.

- 4. Plant growth can sometimes give a hint regarding how long a body has been exposed. Plants go through a definite cycle, and if plants have grown around or through a skeleton, that cycle length indicates how long that body has been there. Plants also can accelerate deterioration of the body.
- 5. Animal and bird scavengers can have a dramatic effect on the appearance of a body. Large scavengers tend to devour a corpse in a characteristic sequence beginning with the torso and viscera. They may drag parts of the body to secluded areas for feeding; disarticulated remains may be found 100 meters or more away from the original body location and even in dens or burrows. State wildlife officials may be needed to help you locate dens. These scavengers are usually nocturnal, feeding at night, especially in winter. Smaller scavengers, such as rodents, feed at the site and usually only on well-skeletonized remains; consumption of the bones gives them a source of dietary minerals. These rodents leave characteristic tooth marks on bones. It would be unusual to find bones exposed for a year or more that did not have such marks.
- 6. Nothing affects the rate of body decomposition more than insects. Properly identifying the insect species and understanding the interaction between environment and the life cycle of each kind of bug are extremely important and best assigned to another team member, the forensic entomologist. Insect activity varies from yard to yard, state to state, region to region, and season to season. Only an expert can provide that kind of information and the expert will need to be at the scene to collect specimens to provide a full story.

Necrophilous (dead-flesh eating) insects arrive at an exposed body quickly, and different species arrive in a relatively predictable sequence. Blowflies can show up in minutes. Flies lay eggs which hatch into larvae. Fly larvae, which can live in a semiliquid medium, are the first insects attracted to a decomposing remains and the first to colonize one. These fly larvae (maggots) are responsible for the rapid decomposition of a corpse's soft tissue. Maggots grow rapidly and pass through three stages. After reaching the third stage, the larvae crawl away from the corpse and burrow into the soil to find a safe place to enter their next life stage, the pupa. Later, as the corpse is drying, various species of beetles and other insects move in to complete the job.

Different phases of insect development on, under, and around the corpse are evidence of how long the body has been exposed. The insect's life cycle depends on time and temperature, but can be affected by relative humidity, daylight hours, and moisture. Insects are cold-blooded and, for each species, there is generally a threshold temperature below which no development takes place.

The entomologist will collect insect specimens in all developmental phases from on, under, and around the corpse as well as any that might be found at autopsy. If possible, live samples also should be collected and kept alive and if reared until they reach adult form, they will be more easily and accurately identifiable, giving the entomologist an opportunity to observe their behavior. Immature phases can be reared in an artificial environment that mimics the conditions where the body was found. The time interval for maturation may give an indication of the time that elapsed while the body was exposed.

An experienced forensic entomologist can use this information to estimate the duration of the postmortem interval or time since death. This interval will be given in a range with a maximum and minimum limit. The maximum limit is determined by the species of insects present and the weather "windows" available for activity of these species. This information can yield an estimate of the earliest time the body could have been exposed to insect activity. The minimum limit is estimated from the age of developing immature insects collected at the time of body discovery.

The accumulation of all of this scientific information, you sometimes can narrow your estimation of time since death to a fairly limited range, but unless someone witnessed the death, do not offer anything other than a range of time. Reporting a specific date and time without definite evidence moves your report into the realm of guesswork and calls your credibility into question.

Remember, guesswork does not stand up in court.

Eight Essential Environmental Categories of Information

If you are going to estimate the time since death for a decomposing body, there are certain categories of information that you must acquire if your estimate is to have any scientific validity and acceptability as evidence in court:

- 1. Season of year with hours of daylight and darkness
- 2. Temperature ranges, both daytime highs and nighttime lows for entire period
- 3. Humidity ranges for the entire period
- 4. Clouds, precipitation, snow cover
- 5. pH of soil for buried bodies
- 6. Plant growth around body
- 7. Scavengers common to area and den sites
- 8. Insects common to area at each season



The fact that new innovations are being made in all fields of science every day is not news; rather, it is a trend that continues to pick up speed and complexity. Keeping up with the flow of information in any single field is difficult for most people. Forensic investigation is an eclectic field that borrows techniques and procedures from many fields, thereby increasing the information burden dramatically. As each new technique becomes available, it seems to provide answers to old questions and promises to make our work easier. Yet, each new technique needs to be evaluated and understood so that it may be applied properly. For example, a carpenter would never use a circular saw to cut metal pipe and a surgeon does not use a desk stapler to sew up a patient. Each tool and technique has its proper use as well as its improper ones. The ability to tell the difference is what separates the professional from the amateur. So it is in forensic investigation. There are more techniques and specialists available today than ever before, and that very abundance offers a challenge.

This chapter discusses some of the innovations in forensic analysis and provides some suggestions about when they can and cannot be used properly.

Facial Reconstruction

Leading story on the 6 o'clock news—"A skeleton was recently found in a field near town. The skull and jaw were found intact. The coroner says no one locally is missing so the decision has been made to do a facial reconstruction to see what the person looked like. A local archaeologist and part-time art teacher have volunteered to do the reconstruction. Authorities are confident that they will soon identify the deceased."

Does this anecdote sound silly or familiar? Unfortunately, it is a little of both. This technique has become popular in recent years after being used in mystery shows and novels. Courses in facial reconstruction have been offered around the country by people of varying experience and knowledge. Facial reconstruction has been touted as the best hope of finding a quick answer to the identification of a skeletal remains. It is certainly true that at various times facial reconstruction has led to the identification of a remains or to the capture of a perpetrator; however, if the history and assumptions of facial reconstruction are examined, confidence in this technique may ebb considerably.

Facial reconstruction is a broad term used to describe a number of methods that have a common goal—trying to determine if a skull can be matched to a particular face. The concept sounds reasonable. A face gets much of its form from the underlying support of the skull. If one could somehow show that the form of the skull and the face, not to mention the shape and position of the teeth, were identical to a missing person, then the identity of the skull could be determined.

Facial reconstruction is a mixture of art and science. The science provides the measurements and the understanding of the relationship between the face and underlying skull. Through sculptural art, the scientific data is transformed into a lifelike face that is recognizable as a real human face that has meaning to the viewer. For many years, museums have used facial reconstructions to show visitors how ancient people and our prehuman ancestors looked. The famous fossil skull of Lucy (our 2.2-million-year-old ancestor), the Ice Man, and many other dry bones from the distant past have been brought to life through facial reconstruction. The results are educational, appealing, and haunting, but they are not forensic (Figure 48). In these cases the museum and artist are trying to convey a picture of life long ago, not trying to identify an individual and have their results stand up in court.

Although simple in concept, making direct facial reconstructions is more complicated than might be thought. Finding a way to do it consistently and accurately has eluded scientists for nearly a century. Different techniques have been tried, each one reflecting the state of thinking and technology of the time. Although facial reconstruction has some potential value, it also is fraught with dangerous pitfalls. This section discusses some of the major techniques that have been used and some of the problems that exist.

Direct Facial Reconstruction

Perhaps the oldest type of direct facial reconstruction involves the building of a face with clay or wax over the actual skull or a cast of the skull. Many anatomists and physical anthropologists of the nineteenth and early twentieth century have tried to describe and quantify the variability they saw in the human body. They were often interested in differences attributed to sex and race.



(A)

Figure 48 Facial reconstruction of the 4,000-year-old Ice Man. Facial reconstructions in museum exhibits can be very realistic and are very effective in creating a personality, but their use in forensic cases can be helpful *or* misleading. (Photo courtesy of J. Gurche.)



(B)

Figure 48 (continued)



Figure 49 Average thicknesses of skin, fat, and muscle over many standard anthropometric points of the skull are the basis for facial reconstruction. (Photo courtesy of R. Evenhouse.)

During this period, the new science of statistics was being used to systematize and standardize visual observations. These trends toward quantification and statistical interpretation converged in an early attempt to reconstruct faces on skulls (Figure 49). These scientists recognized that they needed to identify important points on the skull that give the face its shape. They also had to determine the thickness of soft tissues including skin, muscle, and fat over various parts of the skull. Recognizing that there were differences in tissue thicknesses between men and women, and theorizing that there might be differences between races, earlier scientists used medical school cadavers to gather data on tissue thicknesses in the various sex and race groups, for example, white males and females and black males and females.

Defining landmarks on the skull for measurement was a subject of great interest, hard work, and much debate. The result was the identification and definition of many of the measuring points that are still in use today. Learning how to measure a skull properly is one of the arcane but necessary skills that all forensic anthropologists still must learn. The difficulty is that skulls are, in fact, quite variable, much more than most people think. Finding the exact measuring point sometimes can be difficult (Figure 50). Once found, measuring the points precisely can be difficult. Errors of more than 3 or 4 mm are unacceptable for most measurements. However, assuming that the measurements are properly taken, there is still the problem of what they mean. As mentioned earlier, tissue thicknesses are based on research using cadavers.

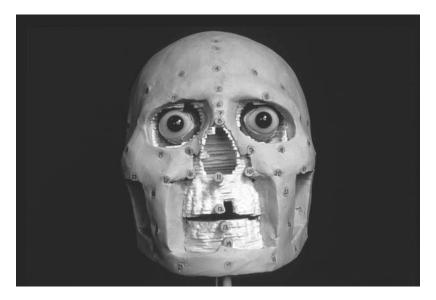

Figure 50 A partial reconstruction of an ancient Egyptian skull shows the anthropometric points that define tissue thicknesses. To move from this point to a recognizable face takes artistic skill as well as scientific knowledge. (Photo courtesy of R. Evenhouse.)

Obviously, one important problem is the extent to which one can assume that measurements taken on dead bodies are the same as those in living persons. The body is always in a state of change, before death and after; therefore, the extent to which death has changed tissue thicknesses to the point of statistical significance is debatable. The second concern is that although the cranial landmarks are all the same, individuals are different. Statistically creating an average has some value for describing populations or other groups, but it may not provide accurate information on how much fat and muscle and skin is over a particular point in the skull of a specific person. As if these concerns were not enough, there is the knotty problem of the samples themselves. Scientists today know we should not assume that a group of medical school cadavers is representative of the population as a whole. At the time these studies were done, most of the cadavers were indigents. Their diet, health, and other characteristics did not represent the population at large. Therefore, if the sample is not representative, the data derived from such a sample cannot be truly representative. The final concern is that medical and anthropological studies have demonstrated that the American population today is not biologically the same as the American population of 100 years ago. We tend to be taller, heavier, and better nourished; some might say over nourished. Therefore, it is quite likely that old data does not adequately describe our population today.



Figure 51 FORDISC is a software program that compares the measurements from one skull to those of many populations. The statistical comparison can aid in determining the sex and race of unidentified remains. (Photo by Rick Wicker/DMNH.)

With all of these problems, the question might be, "Why are we still using this technique?" There are a number of answers to this question. First, the concept is still a potentially useful one, but the data needs to be revised. To that end, a new database comprising modern cases is being developed at the University of Tennessee. Anthropologists from all over the United States send cranial measurements and other biological data from their forensic cases to the University of Tennessee to be added to the database (Figure 51). Not only is this information more contemporary, it may be more representative of the American population than the older cadaver data.

New medical imaging techniques also are being used to solve some of the old problems. Every day thousands of people undergo computed tomography (CT) scan, magnetic resonance imaging (MRI), or other sophisticated imaging procedure in hospitals and medical laboratories. The results are high-resolution images of the patient in life, not death. Measurements of tissue from these living patients are preferable to those from cadavers. The challenge has always been how to compare dry bone skulls with living human heads. Fortunately, medical imaging technology is now able to show both hard and soft tissues in such a way that comparison with dry skulls may be possible. A team at the Center for Human Simulation at the University of Colorado Health Sciences Center under the direction of Dr. Victor Spitzer and anthropologist Amy Schilling has demonstrated that CT technology can be used

to consistently and accurately measure soft tissue at specified landmarks on the skull (Schilling 1997, 1998). This project demonstrated that facial reconstruction can incorporate CT-based data and perhaps develop new and better standards for facial reconstruction.

Craniofacial Superimposition

Photographic superimposition in its simplest form includes creating a photographic image of the skull that can be superimposed on an antemortem photo of the person. Superimposition assumes that photographs accurately reflect the details of the face. Although using a camera solves some of the problems of direct cranial reconstruction, such as tissue thickness or the ability of the artist, new problems are created. One of the most critical is how to photograph the skull in the exact position and at the same distance as the antemortem photo. Within craniofacial superimposition, a number of different techniques have been proposed by investigators not only in the United States and Canada but also in Europe, China, and Australia.

One of the most famous examples of early attempts at craniofacial superimposition was the Buck Ruxton case in Scotland in 1935. Dr. Ruxton had done away with both his wife and female housekeeper. Because of his medical background, he knew that various parts of the body, such as fingerprints and ears, could be used to identify the body and thereby lead to the killer. Therefore, he dismembered both victims and further dissected soft tissue from bone. He then packaged the remains and deposited them in parcels across the landscape. As more bundles were found, the difficulty of identification superseded shock over this grisly case.

It became clear that two women had been the victims and that they were roughly the same age. Eventually, suspicion focused on Dr. Ruxton whose wife and housekeeper were mysteriously missing. Yet, there was no way to identify the dismembered remains as these two women.

With good antemortem photos of each victim available, John Glaister, Professor of Forensic Medicine at the University of Glasgow, decided to try to identify both women through photo superimposition. One of the principal difficulties in this technique is placing the skull at the same distance and in the position as the head in the picture. Fortunately for the case, Mrs. Ruxton had been photographed shortly before her death. The local town photographer was able to reconstruct the distances and angles in the antemortem photo by using the same gown and tiara in the postmortem photo. The match between ante and postmortem photos along with other evidence was good enough to identify Mrs. Ruxton and to convict Dr. Ruxton.

In more recent times, others have experimented with this technique. One of the most notable techniques was developed by Tadao Furue, forensic anthropologist at the U.S. Army Central Identification Laboratory (CIL), first in Japan and then in Hawaii. Furue used a system that included a large format camera, front surface mirror, and a beam splitter or partial mirror to create his superimpositions. This technique allowed him to use an original life photo to position the skull correctly. In this way, a transparency photo of the skull could be laid over the life photo to see if they matched. N.S. Klonaris and Furue used a variation of this technique to match a fragment of maxilla without teeth with an antemortem dental x-ray. In fact, forensic odontologists probably use this technique more than other specialists because the structure and position of teeth, the surrounding bone of the jaws, and odontological repairs provide a great variety of structure that can be compared between ante and postmortem images.

Video Superimposition

The introduction of video cameras and computers has taken photo superimposition a step farther. Instead of using mirrors and still cameras, two video cameras are used: one focuses on the skull, the other image is centered on the antemortem photo. As with still photos, the antemortem image is used to orient the skull. The difference is that a video mixer is used to superimpose the two images through the cameras.

Regardless of the specific techniques of facial reconstruction or craniofacial superimposition, the question remains, "How similar do the skull and photo have to be in order to match?" Most researchers agree that craniofacial superimposition is a good technique for excluding potential matches. If the ante and postmortem images do not fit, they probably represent two different people. However, is the technique so accurate that if two images match, they represent one and only one person? Unfortunately, a detailed evaluation and test of the various techniques has not been done systematically, so this question remains unanswered.

There are cases in which each of these techniques has been used successfully; yet, both can be misleading. Virtually all the investigators who have proposed one of these techniques say that it should never be used by itself to establish identity; other evidence is always required. The authors of this book cannot improve on that recommendation. Facial reconstruction or craniofacial superimposition may prove to be useful, but it should not be relied upon by itself to determine identity.

Footprint Impression Analysis

For more than a decade, the study of footprints and shoe prints has been associated with the name of Louise M. Robbins. Depending on your perspective, she was either a great scientist who added a powerful weapon to the forensic arsenal or she was a charlatan and a hired gun. In either case, she conducted a great deal of research on impressions left by bare and shod feet while causing considerable controversy along the way.

There is no question that feet and the shoes that cover them have many important identifying traits. There are both normal and abnormal differences in foot size and shape. Old injuries can affect the way people walk. The type of shoes also can affect foot shape. Podiatrists are well aware of the damage that pointed-toed, high-heeled "fashion" shoes have caused to women's feet. Similarly, tight, pointed-toed cowboy boots also change the natural shape of feet.

If a foot or shoe print is made in a soft material, such as wet sand, mud, paint, or blood, it may provide clues to who made the print. However, in forensic situations, prints are rarely clear, complete, or easy to read. A great deal of research is needed to understand the clues of foot and shoe prints. For example, a good shoe print may tell you that the shoe was of a particular brand, style, and size. However, does that description identify the wearer? The following fictional newscast provides an example.

Leading story on the 6 o'clock news—"At a grisly crime scene, police found shoe prints in the blood of the victim. Investigators say that they probably belong to the killer and were made as he fled the scene. The shoes have been identified as Nike running shoes, size 10. Police are now searching for the killer."

Assuming that the description of the brand and other details are correct, the investigator still has a huge task ahead. The shoe print was made by one shoe out of millions. The investigator must find characteristics of that print that separate the one shoe from all others of its type and size. The additional question for the investigator is: "Whose foot was in the shoe?" Although it is clear that a person's footprint may be unique, does that mean that the shoe print of that foot is unique? There is considerable disagreement on this point.

The best advice regarding foot and shoe prints is that they need to be recorded as accurately as possible. Clear, close-up photos with good lighting and a length scale are essential. Photos from different positions are important as well.

Osteon Counting

Osteon counting (an *osteon* is the microscopic bone unit of compact bone, consisting of the Haversian canal and surrounding lamellae) is a specialized technique for determining the age of a person. While a person is alive, the bones are alive as are the soft tissue organs of the body. Bone is made of specialized cells that grow, die, and are replaced. More than 30 years ago,

anthropologists discovered that looking at the ratio of different types of bone cells under the microscope might be useful in determining age (Figure 52). Research has continued into the microscopic changes that occur in bone. Osteon counting continues to be a useful tool in determining age, particularly in adults where other gross developmental changes have ceased. Osteon counting requires special equipment and training to take and read the samples. The forensic anthropologist is the best person to determine if this technique is appropriate or not.

Bitemark Analysis

Teeth have many characteristics that can be important in forensic cases, particularly in the identification of remains, skeletal or complete. The number and shape of the teeth, as well as their position, modification by dentists, and evidence of disease all provide useful individuating traits.

Over the past three decades, the study of the impressions of teeth left on bite victims has become a valuable forensic tool. The concept is simple: A bite mark should be characteristic of the teeth that made it. If a bite mark can be recorded through photography or as an impression, then it can be compared

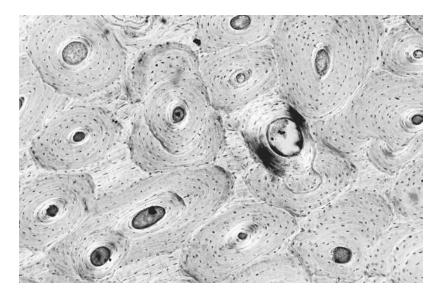

Figure 52 Osteons are bone cells that develop and change throughout life. The osteon-counting technique requires specialized training and equipment. It can be very useful if the remains is incomplete and lacks many of the bones used in other methods of age determination. (Photo courtesy of S. Stout.)

to an impression made by a potential assailant. Logically, the more unusual the dentition, the more significant the bite mark becomes in identification.

Bite marks can be left in virtually any medium that is soft enough to bite, yet stable enough to retain its shape. There are cases in which burglars have bitten into apples, cheese, or other foods which were then left at the crime scene. If recovered and preserved, such items can provide valuable evidence. Bite marks often have been found on the victims of sexual assault and child abuse and have been used to convict the perpetrators.

Bite mark analysis has become a sophisticated specialty, particularly within the odontology community. If such marks are found on a remains or some other material, the medicolegal officer should contact a forensic odontologist as soon as possible to see how to preserve and record the mark.

ABO Blood Typing

Determining the ABO blood group from a sample of fresh blood or from a dried stain is a common procedure. Along with other evidence, blood stain analysis may be used to place a person at a crime scene, or possibly to completely exclude that person. To a large extent, DNA extraction technology has superseded the reliance on the ABO blood system for identification. Normally, this kind of testing is totally within the purview of the crime scene laboratory.

A variation of blood testing, however, is related to forensic anthropology. Called the absorption-elution technique, these ABO blood group determinations have been conducted on samples of hair, bone, and fingernail with some success. Dr. Shoichi Yada used this technique on forensic cases and archaeological remains. His work demonstrated that even dry bone and small amounts of hair can yield ABO information. In the mid-1970s, Robert Pickering and others tested the absorption-elution technique and applied it to American remains from Southeast Asia with some success. The results showed that even hair as short as 2 cm could be used successfully (Figure 53).

Forensic toxicologists also can determine blood type from skeletal remains. Determining blood type is useful as a means of eliminating a large number of persons. If the skeletal remains are discovered to be from an individual with type O blood, then all people with type A, B, or AB blood are eliminated. However, blood typing, or paleoserology, sometimes yields false-positive or false-negative results, so it should not be relied on as the sole indicator of identification. For instance, certain plants can cause falsepositive results on remains that have been buried in the ground. Therefore, in addition to testing the human sample, it is necessary to also know about the plants in the immediate vicinity of the remains and possibly do an ABO test on the soil.



Figure 53 Small hair samples show a positive reaction with a specific blood antigen. (Photo courtesy of R. B. Pickering.)

Although this technique is still useful, in light of the rapid development of DNA studies, there are limits on its applicability. It probably should not be used on remains that have been buried in the ground for years unless the body has been protected from the soil. For example, a body in a heavy plastic bag or a coffin might yield accurate results. At the opposite end of the spectrum, a remains that is completely skeletal and has roots growing around and through the bones would not be a good case on which to use the absorptionelution technique. A remains that has decomposed on top of the ground or in a building may also yield reliable ABO results.

Forensic Toxicology

The ability of forensic toxicologists to determine trace amounts of drugs and other toxic elements in skeletal remains has been increased significantly through development of new methods of chemical analysis. Gas chromatography/mass spectrometry (GCMS) is the technique that currently yields the most accurate results. With these instruments, chemists are able to discover small amounts of abnormal chemicals in bone or other tissue and can do so by utilizing small amounts of any tissue.

Several toxic metals can poison human beings, which, if ingested 24 to 36 hours before death, will leave permanent traces in bones as well as in hair, nails, and skin. The presence of these metals can be found years later.

In Chapter 7 we mentioned the search for arsenic in the exhumed body of President Zachary Taylor 141 years after his death. No abnormal amount of arsenic was found, but had it been present, it would have been discovered.

Cadmium, copper, and lead can cause poisoning in humans, but exposure to these metals almost always occurs through industrial poisoning or is accidental. Mercury, which is present in some topical medications and in catalytic agents used in plastic manufacture, and thallium, which is present in insecticides and rodenticides, have been ingested accidentally as well as intentionally in suicides. Arsenic is the most notorious heavy metal. Homicide by arsenic poisoning has been known for years and made famous in the play, *Arsenic and Old Lace*.

Techniques for identification of all of these metals have been known for years and can be done in a variety of ways. The chemical analysis for heavy metals is simpler than for other things that may be important in forensic investigation. More recent developments now allow toxicologists to identify many other chemicals from skeletal remains and to approximate quantification. Joe Levisky, forensic toxicologist for El Paso County, Colorado, has identified tricyclic antidepressants, over-the-counter cold medications, methamphetamines, amphetamines, benzodiazapines, and heroin through its morphine base. Most have been found in remains less than 1 year old but could probably be identified in older remains. He has not identified cocaine, but others have found it in skeletal remains. Levisky recommends the femoral head and neck as the best skeletal site for recovery of drugs. The femoral head has a significant blood supply during life and in adults the marrow is about 50 percent fat; both of which contribute to the ability to recover drugs from bone. Other areas of cancellous bone, such as the humeral head, the sternum, and the pelvis, should yield similar results if tested.

¹⁴C Dating

We talked earlier about ¹⁴C dating of bones (Chapter 5, Question 3). Radiocarbon dating, based on the decay of ¹⁴C, now permits calculation of the post-mortem interval up to about 45,000 years. Few of us have to worry about prehistoric homicides, so this information is more useful for archaeologists than for death scene investigators.

DNA Testing

The most revolutionary advance in forensic techniques for the positive identification of individuals is based on DNA testing. DNA is the carrier of the genetic code in humans. It is contained in the genes that occupy a specific location on the chromosomes in the nucleus of each cell. The human genome (the complete set of chromosomes) contains about 3 billion base pairs of DNA. Each person inherits two copies of this genome in 23 pairs of chromosomes, one set from each parent, for a total of 46.

Trying to make sense, or more significant for us, trying to identify an individual from 3 billion base pairs of DNA would seem an impossible task, but it is possible. Recombinant DNA technology allows for the analysis of one DNA fragment at a time, providing an "index" for the human genome and making it possible to locate and isolate individual genes, segments of genes, or nucleotide sequences from the vast DNA library.

Put in its simplest terms, there are several special techniques that make DNA typing possible for forensic identification. Restriction fragment length polymorphism (RFLP) testing, which uses a combination of single locus probes that vary highly among individuals, produces a DNA print or profile. This analysis provides the ability to distinguish the genotype (the genetic constitution of a person) of virtually all individuals except identical twins. Combining that with polymerase chain reaction (PCR) testing yields a powerful tool for forensic analysis because identification can be made from minuscule samples of semen, blood, hair root, skin, and other tissues including bone marrow.

Just because this testing and identification is possible does not mean that the evidence will be accepted in court without question. Several problems may limit its acceptance. To begin with, the courts are sometimes reluctant to accept new technology. A more important question is the reliability of the evidence.

The chain of evidence must be meticulously documented and maintained so that there can be no question that evidence was possibly contaminated, mixed up, temporarily mislaid, or delayed in getting to the proper testing facility. That is our responsibility and our failure will compromise our case. The moral is: Keep very accurate records.

An Introduction to Forensic Science and DNA^{*}

9

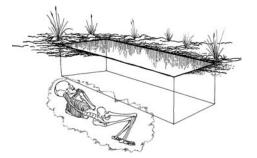

Heather Miller Coyle

Forensics Defined

Forensic science is a compilation of scientific and analytical methods "borrowed" from multiple disciplines and applied to matters of law. At the most simplistic level, forensic science is about performing reliable tests on evidence properly collected from crime scenes to aid in case resolution.¹ By collecting physical, chemical, or biological evidence, extensively documenting the evidence at both the scene and at the laboratory, and performing analyses using various laboratory tests, crime scene professionals are often able to assemble an amazingly detailed account of the crime (reconstruction).² Those individuals who perform crime scene reconstruction must know most aspects of crime scene and laboratory analyses to give a probable explanation of events. Although most people think of famous homicide cases when they consider forensic science, forensic science actually encompasses both criminal and civil casework.

The ability to associate items of evidence to a scene or person is based on a principle called "Locard's exchange principle," which states that when two objects come in contact, they exchange or transfer small amounts of information to each other.¹⁻⁴ Once this transfer is detected and the substance classified or individualized, the forensic scientist will have a clue to what may have occurred at the scene. Although there are many different subspecialties

^{*} This chapter is from *Nonhuman DNA Typing: Theory and Case Work Applications,* Boca Raton, FL: Taylor & Francies, 2007. With permission.

in forensic science (e.g., document examination, shooting reconstruction, fingerprints, firearms, serology, and more), this chapter presents a foundation for understanding typing not just from humans, but also from other biological organisms. DNA typing of other organisms, such as plants,⁵ animals, insects, bacteria, and viruses, plays an important role in forensic science,^{6,7} especially as we enter a time of increased bioterrorism and mass attacks on human civilization. To better prepare for such events, nonhuman DNA tests need to be identified, further developed for forensic science, and presented in courts of law.

Human identification tests are useful in ascertaining the identity of a body or the depositor of biological evidence. These tests include identification and individualization of a person by fingerprint ridge patterns or by analysis of DNA fragment patterns. The detailed analyses of fingerprint ridges and the patterns left by secretions from the sweat glands that line them provide valuable clues to the identity of the victim, witness, or the perpetrator of the crime. Everyone, including identical twins, can be uniquely identified by their fingerprints. Although identification by fingerprint analysis is infinitely useful, DNA-based identification techniques have also come to the forefront of forensic science in the past 10 years, especially for determining the depositor of biological stains, such as blood, saliva, semen, urine, and sweat from a wide variety of objects.^{2,8,9} Because of the increased use of DNA for human identification, numerous crimes from both new and "cold" cases have been solved.

The technology for using DNA to identify individuals (everyone except identical twins has a unique DNA profile) has evolved at a rapid pace and, to date, most forensic laboratories are performing DNA typing with the same core set of DNA markers. These common markers are provided in standardized commercial test kits and include 13 short tandem repeat tests combined into a single tube for high-throughput processing. The use of a core set of markers facilitates searching a national forensic DNA database to identify potential contributors of the biological evidence to the crime scene.

What Is DNA?

DNA, deoxyribonucleic acid, is a macromolecule found in the nucleus of all living cells and contains the genetic information that is required to "type" or identify an individual. Nuclear or "genomic" DNA is a double-stranded molecule organized into condensed packages called chromosomes. In humans, there are 23 pairs of chromosomes that house billions of base pair units of DNA. A large percentage of that DNA is conserved, or similar, in humans as it is required to code for the proteins that make us who we are. However, there are segments of DNA that are known to be different from person to person within any given population and those are called *hypervariable* regions. These segments of DNA that differ between individuals have been selected and optimized as markers for human identification.

Returning to the compressed units of DNA called chromosomes, one half of each chromosome pair is inherited maternally and the other is inherited paternally. This pattern of inheritance is used to establish parental and sibling relationships when identifying missing persons or accident victims. When a chromosome is untangled from the associated proteins (e.g., histones) that help hold its shape, it can be visualized as a twisted ladder in which the most basic unit is called a nucleotide. Nucleotides are linked together to form both the sides and rungs of the molecular ladder and each nucleotide can be broken down into three parts: a nucleotide base, a sugar, and a phosphate. The nucleotide bases create the rungs of the molecular ladder by forming chemical bonds. These bases—adenine (A), thymine (T), cytosine (C), and guanine (G)—always bind in a predictable fashion (i.e., complementary base pairing) such that A binds with T and G binds with C. The sequence of these nucleotide bases provides the critical information called the *genetic code* and individualizes each living organism.^{3,4}

Currently, most forensic laboratories are performing nuclear-DNAbased tests that analyze segments of variable DNA called *short tandem repeats*, abbreviated as STRs. These segments of DNA vary in length and are made up of a repeating series of four nucleotide base units. An example of this would be a repeating sequence of AGGT-AGGT-AGGT, which would be designated as a "3" for that segment of DNA for that individual's profile. The 13 segments or loci are tested and the band patterns that are generated are converted to numeric values for ease of comparing the evidentiary profile to the known reference profile.

Another form of DNA, mitochondrial DNA (mtDNA), can be found in subcellular organelles called mitochondria. The human mitochondrial genome is a circular molecule that consists of 16,569 nucleotides and is maternally inherited. Because the mtDNA molecule and all of its DNA information is passed from mother to daughters and sons, it can be used to associate family members that share a common maternal lineage. This is particularly useful for associated family members from missing person cases or mass disasters. mtDNA analysis is used if sample quantities are extremely limited, if a nuclear DNA test fails, if cell sources are ancient, or if the source does not contain nucleated cells (e.g., a hair shaft). Because all maternal relatives share the same mtDNA type, mtDNA analysis cannot be as discriminating as genomic DNA analysis, but this technique has the significant advantage of requiring less DNA than other testing methods. For mtDNA analysis, two regions that vary between individuals within populations are tested for differences in the sequence of the nucleotide bases. As with other types of DNA testing, a known reference sample is required to compare the DNA test result against the evidence.

Sex chromosomes (designated X, Y) are useful in forensics for establishing whether the depositor of the biological sample is male or female. Incorporated into most commercial kits are sex-specific DNA markers for this purpose; commercial kits are also available for DNA markers located exclusively on the male chromosome. These markers are called Y-STRs (Y chromosome STR) and are used to generate a male-specific profile. Y-STR typing is valuable for separating out the male component in male-female mixtures that commonly occurs in sexual assault casework (female epithelial cells and male sperm or epithelial cells). Due to the acidic vaginal environment, cells begin to degrade even before they can be collected for analysis. Although forensic DNA extraction procedures attempt to separate out the different cell types (epithelial and spermatozoan), it is not always possible to separate the DNA if the cells have broken open and their DNA contents have become mixed. Y-STR typing is a good option for separating the DNA profiles based on sex of the contributor and can establish if more than one male contributor is present in the DNA mixture. Y chromosome testing is used in sexual assault cases, paternity cases, mixed biological sample cases, and as a screening tool for sorting out the possible number of contributors to stains on a garment prior to additional nuclear DNA tests. Although there are many benefits to Y-STR tests, the genetic variation that exists in malespecific Y-STR populations with current DNA markers is not as great as with nuclear STR tests; therefore, some unrelated males will have the same Y-STR type.

Virtually all the forensic DNA tests available today use a molecular copying process called polymerase chain reaction (PCR), which can take a limited quantity of DNA sample (1 to 10 nanograms) and expand the amount to a detectable level to generate a DNA profile. This process involves the synthetic replication of DNA under controlled conditions using enzymatic reactions in a tube to mimic the replication of DNA when cells divide in the human body. During the copying process, fluorescent dyes are incorporated into each copy of DNA so that the DNA can be later visualized as a separate DNA fragment on a DNA sequencer, analogous to a colored bar code. The DNA fragments are separated by fragment size and molecular charge in a gel polymer matrix using electrophoresis on a DNA sequencer instrument and visualized as they pass by a laser. The laser excites the fluorescent dye on each fragment and a charge-coupled device (CCD) camera records the time and location of a band to later reconstruct a computerized image of the DNA profile. A CCD is an analog shift register, enabling analog signals (electric charges) to be transported through successive stages (capacitors) controlled by a clock signal. CCDs can be used as a form of memory or for delaying analog, sampled signals. Today, they are most widely used for serializing parallel analog signals, namely, in arrays of photoelectric light sensors. This use is so predominant that in common parlance, CCD is (erroneously) used as a synonym for a type of image sensor even though, strictly speaking, CCD refers solely to the way that the image signal is read out from the chip. Computer software then enables the DNA analyst to assign number values to the DNA fragments to generate the DNA profile that can be compared to the known reference sample. Regardless of whether the test is for DNA fragment length analysis (STR markers) or for DNA sequencing (mtDNA tests), the PCR process is used to first expand the sample so that sufficient quantity is available for testing.

Benefits and Limitations of DNA

Validation experiments have shown that nuclear DNA is the same in every somatic (nonreproductive) cell within an organism, which is useful in the sense that DNA test results can be appropriately compared from blood left at a crime scene to epithelial cells collected as the known reference sample. DNA profiles also cannot be altered by environmental factors so that one person's DNA profile could be changed to look like another person's. With the exception of identical twins who share identical DNA profiles, each person's DNA is unique and can be used as an identifier. On occasion, blood transfusions can result in mixtures of two DNA profiles because the DNA profiles of both the donor and recipient are detected. Although often times a DNA profile can be generated from forensic evidence, several factors affect the ability to obtain a complete DNA profile. Sometimes, a DNA profile is not possible to obtain. The first factor is sample quantity. On average, 1 nanogram of DNA is necessary to generate a good DNA profile, but sometimes much less (picograms) is sufficient for DNA typing. The quantity 1 nanogram is about the size of one to two grains of sugar compared to older styles of DNA testing, such as restriction fragment length polymorphism (RFLP), which used the equivalent of a teaspoon of sugar. Second, a sufficient sample quality is required, and high molecular weight DNA is good for generating full DNA profiles. The third consideration is sample purity. STR DNA typing methods are typically not as affected by dirt, grease, fabric dyes, and leather tannins as were some of the earlier DNA typing methods.^{3,4}

DNA Databases

There are three types of DNA databases (sometimes called databanks): reference population databases, convicted offender databases, and unsolved crime scene DNA databases (often referred to as *no-suspect cases*). Reference population databases are random samplings of various populations to determine if there are any differences in allele or DNA marker frequencies that would affect the prediction of how often one might expect to see a DNA profile (i.e., genotype) on a particular piece of evidence. A statistical evaluation of these databases can establish if there are common types or rare types in a population and can be used to give weight or meaning to a match between DNA from evidence and a known reference sample. Convicted offender databases are collections of DNA profiles that have been obtained by court order from felons who have been previously convicted of crimes, such as violent homicides or sexual offenses. Each state has its own legislation that dictates from whom DNA samples may be collected. Access to the DNA databases is limited to law enforcement and participating forensic laboratories, and the information contained within them is not for dissemination to the general public. Each sample has a coded letter designation as a reference to the sample and can be cross-referenced to DNA profiles obtained from probative evidence from unsolved crimes. The third type of DNA database is a collection of these nosuspect DNA profiles from crime scenes that can be searched to determine if any of the DNA profiles can be used to link different cases together. They also can be searched against previously convicted offender profiles and, thus, are useful in providing investigative leads and potentially solving cases.^{3,4}

As the field of forensic human DNA test methods expands into that for nonhuman DNA testing, the development of appropriate reference population databases will be essential for each new test method and the organism to be tested. To generate a relevant DNA database, some knowledge of the genetic history and reproductive strategies of the organism will be essential so that sampling issues can be addressed during the construction of the database and during later court testimony.⁵⁻⁷

The Future of Forensic DNA

As the human DNA typing methods for forensic individualization have become more uniform from laboratory to laboratory, the technology has finally stabilized. Initially, as methods were being developed, new DNA test methods were being introduced and implemented every few years. Now, almost all forensic testing laboratories in the United States use the Combined DNA Indexing System (CODIS) core loci, which has allowed for the construction of a federal DNA database of convicted offenders. Where does the field of forensic DNA typing go from here? As diverse as human beings are in regard to physical traits and cultural heritage, they still represent only one species. There are literally hundreds of thousands of other biological species that can be useful as potentially probative forensic evidence. The major classifications include plants, animals, bacteria, viruses, and insects. Along with the test methods for nonhuman DNA also will come the need for the construction of representative species databases for legal acceptance as the new technology becomes implemented and accepted into the courts.

References

- 1. Stuart, J.H., and Jon, N.J. Forensic Science: An Introduction to Scientific and Investigative Techniques. Boca Raton, FL: CRC Press, 2003.
- 2. Lee, H.C. Physical Evidence. Enfield, CT: Magnani and McCormic, 1995.
- 3. Butler, J. Forensic DNA Typing. San Diego, CA: Academic Press, 2001.
- 4. Inman, K. and Rudin, N. *An Introduction to Forensic DNA Analysis*. Boca Raton, FL: CRC Press, 1997.
- 5. Miller Coyle, H. Forensic Botany: Principles and Applications to Criminal Casework. Boca Raton, FL: CRC Press, 2005.
- 6. Day, A. Nonhuman DNA testing increases DNA's power to identify and convict criminals. *Silent Wit.* 6 (2001).
- 7. Jobin, R., Patterson, D.K., and Stang, C. Forensic DNA typing in several big game animals in the province of Alberta. *Can. Soc. Forens. Sci. J.* 36 (2003): 56.
- 8. DeForest, P.R., Gaensslen, R. E., and Lee, H.C. *Forensic Science: An Introduction to Criminalistics*. New York: McGraw-Hill, 1983.
- 9. Gaensslen, R.E. *Sourcebook in Forensic Serology, Immunology and Biochemistry.* Washington., D.C.: U.S. Government Printing Office, 1983.



There is a third question that must be answered after: "Who is this person and when did this person die?" That question is, "What was the cause of death?" Unfortunately, in many cases you will not learn the cause of death by examining the skeleton. Most of the time, people are killed by injury to the body's major organs. In partially skeletonized or severely traumatized remains, those organs will have decomposed to the point where that evidence has disappeared. Once in a while you get lucky—skeletal trauma is found that gives you clues to the cause of death. The only way to find those clues is to look at the entire skeleton for unusual discontinuities in the bones that usually result from some kind of skeletal trauma or pathology.

You have to be cautious, though, as not all skeletal trauma is related to your subject's demise. There are three distinct times when trauma may occur: antemortem, perimortem, and postmortem. If there is evidence of skeletal trauma, the first thing you have to determine is when that trauma occurred. That is often difficult, but there may be signs on the bones that help you make that determination.

Antemortem Trauma

Antemortem trauma seldom gives any clues to the cause of death, but evidence of it can make identification of your subject possible. Fractures occurring in adults during life, if displaced, almost always heal with some unique residual deformity that is apparent on x-ray (Figure 54). Spinal fractures leave distinctive deformities that also are visible on x-ray and can be used in identification (Figure 55). Fractures in children usually heal and remodel within a

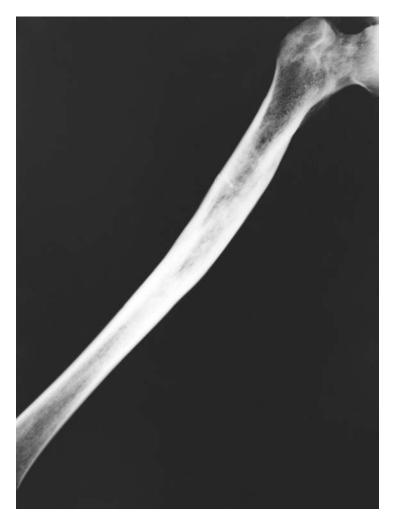

Figure 54 Although properly treated, this femur shows a slight curvature and thickening of the cortex (dense white areas of the shaft) that indicate an earlier fracture. (Photo courtesy of James Quale, MD, Swedish Medical Center.)

year to the point where no evidence of the fracture remains. However, recent fractures in children are evident for 6 to 12 months and may aid in identification. Multiple fractures in children and fractures occurring at different ages send up the red flag for child abuse.

A case from Chicago serves as a good example of how old fractures reveal life history. The skeleton of an older man with many healed fractures was found. An examination revealed that the man had old fractures of both

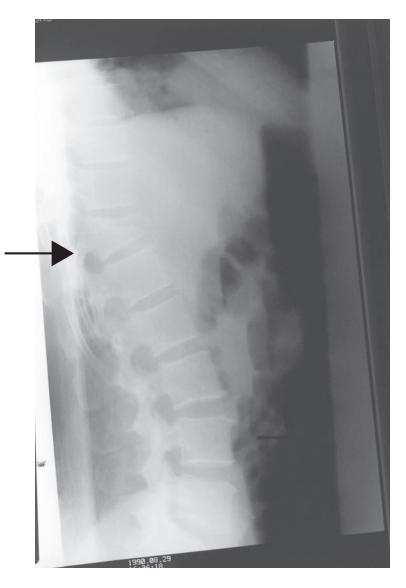

Figure 55 A lateral x-ray of the spine with compression fracture of the T-12 vertebra shows deformity and change in the alignment of the other vertebrae. (Photo courtesy of James Quale, MD, Swedish Medical Center.)

forearms, one ankle, and the skull. The fractures appeared to be of about the same age and probably resulted from a severe beating (Figure 56). Once the man was identified, it was discovered that he had led a rough life that involved some mean friends and heavy drinking. He suffered from poor

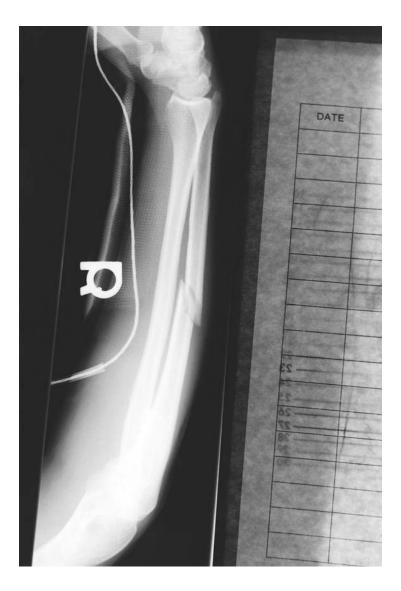

Figure 56 An x-ray of the forearm shows a parry fracture to the ulna. (Photo courtesy of Triena Harper, Jefferson County Coroner's Office.)

health as well. People with poor nutrition do not heal as quickly or as well as those who benefit from a good diet. In addition to the antemortem fractures, there was an additional perimortem fracture on the skull. The break showed no signs of healing and was a result of a subsequent beating that caused the man's death. Both kinds of fractures were present, but their time of occurrence was critical to the case. If fractures are treated surgically, implanted devices, such as pins, screws, bolts, nails, or plates, will have a distinctive appearance on x-ray. Prostheses used in joint replacements usually are too similar in appearance on x-ray and too common to be distinctive from each other. However, prosthesis designs change and, therefore, can indicate a range of time when the prosthesis was surgically implanted. Prostheses also are identified by a lot number that will give a time of manufacture, but because the lot size may be several hundred, this information may not be helpful (Figure 57). Also be sure to pick up all metal debris at the recovery site as it may be related to your case. Small screws or plates may be medical rather than industrial.

If postmortem x-rays of a victim are identical to x-rays of a known subject taken during life, then it is probable that the victim and the known subject are identical. However, it takes some care to make sure that postmortem x-rays are taken from the same position as antemortem x-rays. Working with a skilled radiologist is a must. It is not good enough that two radiographed prostheses look similar; they have to be identical.

Perimortem Trauma

Evidence of perimortem trauma can sometimes pinpoint the cause of death. Stab wounds occasionally damage bones, especially ribs. Large knives are often too wide to penetrate the chest without nicking adjacent ribs (Figure 58). The sharp edges of knives will raise a shaving of bone that looks like what you produce when you start whittling on a piece of wood. A hunting knife with a blunt edge may gouge a dent on one rib and cut the adjacent one. Figure 59A and Figure 59B show an unusual case of a stab wound to the side of the skull. The shape is characteristic of the knife's blade. The slight curling of bone rather than a clean break reveals that the wound was made around the time of death and not later.

A gunshot to the head may leave the bullet in the skull as evidence (Figure 60). Even if the bullet is gone, its signature of penetration and fracture will be present. Gunshots to the rest of the skeleton seldom leave a complete bullet as evidence unless it is lodged in a vertebra. Often, however, bullet fragments not apparent to the naked eye will show up on an x-ray (Figure 61). That is one of the reasons that all skeletal remains should be x-rayed.

Perimortem blunt trauma to the skull usually produces a depressed fracture with fracture lines radiating out from the point of impact. Figure 62 shows multiple skull fractures caused by massive blunt trauma. A blow to the head of a child often results in separation along suture lines rather than fracture and depression of the bone that was impacted. A blunt instrument, such as a hammer or the back of a machete blade, may leave a characteristic

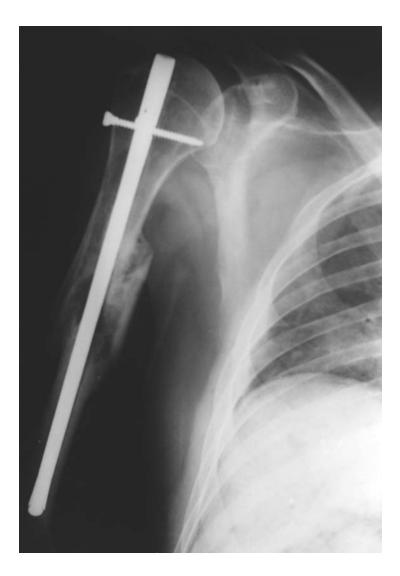

Figure 57 Healing of a severely fractured humerus is aided by an intramedullary rod and screw. Such appliances can be valuable clues in forensic investigations. (Photo courtesy of James Quale, MD, Swedish Medical Center.)

depression. X-rays are essential to make these determinations on flesh covered remains.

Dismembered remains may be scattered over a wide area. The perpetrator may have scattered the remains in an attempt to hide them, or scavengers may have carried them off. Unless the victim was killed by an animal, damage to the skeleton caused by animals is most likely the result of postmortem

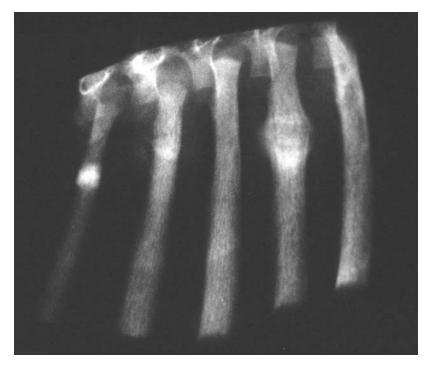

Figure 58 Stab wound to the ribs. (Photo courtesy of James Quale, MD, Swedish Medical Center.)

scavenging. Intentional dismemberment leaves clues that may indicate the type of cutting instrument used, such as a knife, ax, or saw. Figure 63 shows the neck vertebrae from a case in which dismemberment was suspected. After the vertebrae were cleaned and placed in their normal anatomical position, it was clear that the head had been severed and that the blow had been delivered from the rear.

Postmortem Trauma

Damage by animals presents a very different pattern and type of damage than does intentional dismemberment. Areas of destruction usually have more ragged edges. The actual impressions of teeth often can be seen. Different types of animals attack the body in different ways, therefore producing their own patterns of destruction. Small animals and birds may attack the corpse soon after death and begin with the most accessible of the soft tissue areas, such as the eyes, lips, or ears. Although much soft tissue may be lost, rarely are these kinds of carnivores able to do severe damage to the bones. However, even small animals may create small grooves or scratches on bone that might

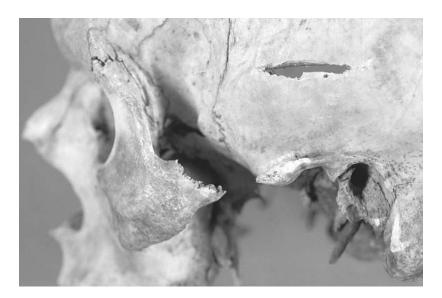

(A)



(B)

Figure 59 The exterior (A) and interior (B) view of a stab wound to the side of the skull. Note on the interior that the bone is bent as well as cut. (Photo courtesy of R. B. Pickering.)

be confused with cut marks. Larger animals, such as coyotes, dogs, and wolves, not to mention bears or mountain lions, are capable of consuming an entire body; however, that does not mean that all bony evidence will be

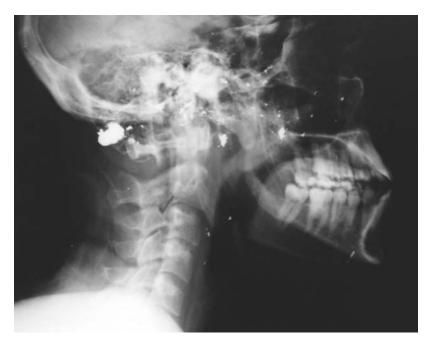

Figure 60 A lateral x-ray of the skull and cervical spine shows the debris path from a 9-mm bullet. (Photo courtesy of Triena Harper, Jefferson County Coroner's Office.)

destroyed. Sometimes they will pierce, break, and gnaw bones. Small bones, such as fingers or the thin bones on the shoulder blades may be very badly damaged and fragmented, and these small fragments are difficult to identify without proper training. Large bones may not be totally destroyed, but often the ends of long bones, the portions that are helpful for identifying the specific bone, are chewed away. Unfortunately, these are the choicest areas from the carnivores' perspective because they hold rich marrow. The results are shaft fragments that may look similar between species (Figure 64). A large carnivore that scavenges a human carcass also hunts wild prey. Therefore, commingling of human and nonhuman remains may complicate the identification process. These cases need an experienced anthropologist or osteologist to provide accurate identification.

Scavenging does not stop when the soft tissue is gone. Rodents may gnaw on bones (Figure 65) leaving characteristic parallel incisor marks. Although small rodents do not carry away large bones, they may feed on bone fragments that have been carried away by other scavengers. Birds scavenge hair from remains and may even carry away bones. Birds and packrats commonly carry away evidentiary materials, such as keys, jewelry, or other shiny objects.

Besides animal scavenging, postmortem trauma will generally be of two types: fractures that occur during recovery of the skeleton and incidental

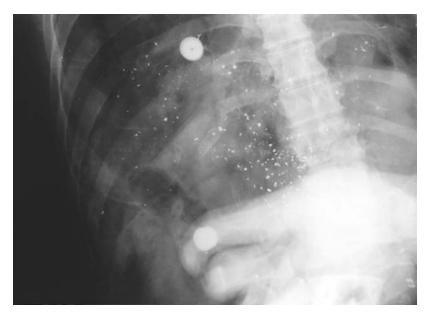

Figure 61 An anterior/posterior x-ray of the chest showing .30-06 bullet fragments that might be missed without a radiograph. (Photo courtesy of Triena Harper, Jefferson County Coroner's Office.)

fractures unrelated to the case. Old bones are brittle. Fractures that occur long after death may cause the bones to shatter. Bones that have been exposed to the elements for many weeks are usually stained a light brown. If the bones have been broken during recovery, the fracture ends will be clean and lighter in color than the surrounding bone. If the fractures occurred at the time of death, the fracture ends will be the same color as the surrounding bone, and there is likely to be soil contamination in the fracture ends. In both instances the edges of the breaks will be sharp and irregular (Figure 66). Fractures that occurred during life and had some time to begin the healing process will be rounded, showing evidence of healing. You will need an expert, either a forensic pathologist or anthropologist, to make the determination of when the fracture occurred.

Postmortem fractures can also occur in buried skeletons and they have a characteristic appearance. A common example is remains from old wooden coffins that by accident or design become exposed. As the coffin disintegrates, heavy earth pressure is exerted on the skeleton, particularly the hollow skull. The result may be a deformed skull or one that has fracture lines along the sides of the cranial vault (Figure 67). When this occurs, it looks as if part of the skull has been caved into the cranial cavity and the cavity is at least partially filled with dirt.

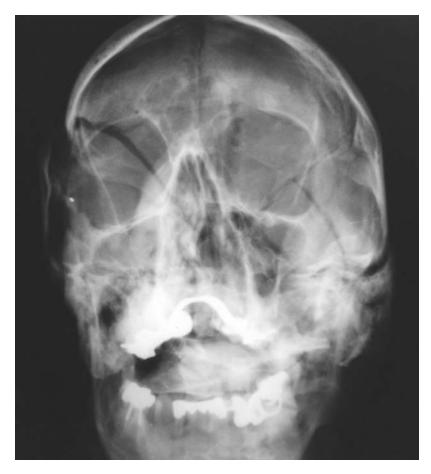

Figure 62 Multiple fractures to the skull show up as dark lines between the lighter colored bone. This particular injury resulted from massive blunt force. (Photo courtesy of Triena Harper, Jefferson County Coroner's Office.)

Pseudotrauma

Not all trauma is real. During the inventory of skeletal remains at the Denver Museum of Natural History that was made in compliance with NAGPRA, a skull with a puncture wound and an associated projectile point was examined (Figure 68). On initial inspection, it appeared that this man had been killed by a head wound when shot with an arrow. Closer examination, however, revealed that this was pseudotrauma—someone had drilled this puncture wound in the skull to fit the projectile point making it appear to be a real wound. Again, it may take an expert to make the determination between real and pseudotrauma.



Figure 63 These neck vertebrae show that the head had been severed by a sharp instrument and also indicate the direction from which the blow came. (Photo courtesy of R. B. Pickering.)



Figure 64 These bones were picked up by investigators at the recovery site. All had been gnawed by large carnivores. Only the bone in the middle is human. (Photo courtesy of R. B. Pickering.)



Figure 65 Pairs of small cuts result from rodent gnawing on this bone. The lighter color compared to the darker color of the adjacent bone means that the gnawing was recent. (Photo courtesy of R. B. Pickering.)

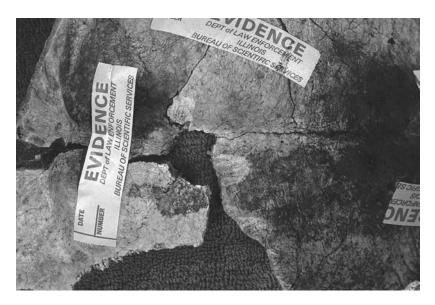

Figure 66 Bone fragments from the same skull may show different colors depending on preservation conditions. (Photo courtesy of R. B. Pickering.)

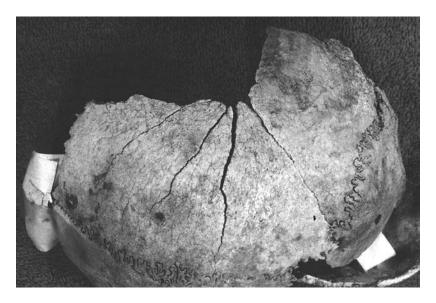

Figure 67 The fracture pattern on this skull indicates slow but heavy pressure. It is postmortem trauma rather than perimortem. This skull was recovered from a grave in an old cemetery. (Photo courtesy of R. B. Pickering.)

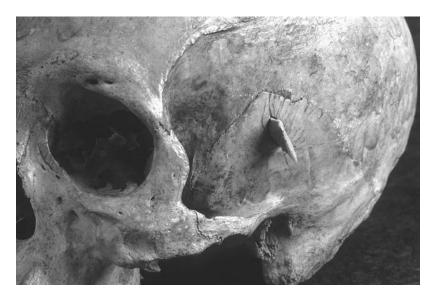

Figure 68 A case of pseudotrauma in which a chert projectile point was inserted into the skull after death. (Photo courtesy of Rick Wicker/ DMNH.)

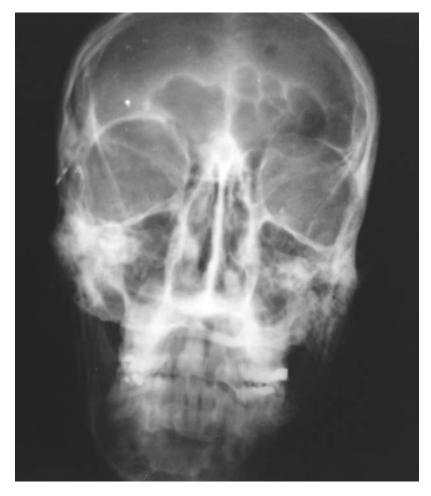

Figure 69 Anterior x-rays of the skull show the frontal sinus pattern which may be useful in comparing ante and postmortem radiographs. (Photo courtesy of Triena Harper, Jefferson County Coroner's Office.)

Pathologic Changes in Bone

Trauma is not the only thing that leaves x-ray evidence of bony change that can lead to a positive identification. The importance of dental x-rays in forensic cases is well known to most investigators. Skull films also have been used to make identifications. Frontal sinuses that are present in everyone's skull are diagnostic (Figure 69). The problem is that only a small minority of the population has had skull films taken during life that can be used for comparison.

Many diseases suffered during life leave telltale changes, many of them distinctive, on the skeleton. Pathology changes the normal to the abnormal and idiosyncratic. Identifying the abnormal helps separate the John Doe

skeleton from all others. Congenital skeletal and developmental anomalies also may be useful. An archaeological case provides an excellent example. Careful examination of three different skeletons led to an almost certain conclusion that the three were genetically related. How could the anthropologist be so confident in his finding? Each of the three shared a common developmental anomaly-they all had two neck vertebrae that were fused together (Figure 70). A forensic anthropologist who examines skeletal remains will be familiar with the conditions that leave such skeletal evidence. If a particular disease is suspected, the anthropologist may have to recruit another member for your investigative team—a physician who treats this disease in living people. Together these experts will be able tell you how a particular disease affected a person's life and how the affected person would look while alive. If you know that you are looking for a person with a particular appearance, your investigation is narrowed. If you also know that a disease process significantly affected a person's behavior or physical life, you can assume that they have had significant medical care and that x-rays are probably available for comparison.

There is a long list of conditions that affect the skeleton, but some of the common ones and their distinguishing features are included here to stimulate your thinking about conditions that might help lead you to a positive identification.

One of these is arthritis, which alters the appearance of joints. Changes in extremity joints are much less distinctive than the changes that occur in the spine and, therefore, are too similar in appearance to make identification possible. Comparison of pre and postmortem x-rays of the spine, however, can make definitive identification. Virtually everyone over the age of 50 has some degenerative disease in the spine and 80 percent of the population will have back pain sometime in their life. Many will have had back x-rays.

Although it is true that the presence or absence of arthritic change can be a valuable trait for comparison with antemortem x-rays, that pattern of the arthritic change of the skeleton also can be useful when trying to determine the identity of the deceased. Arthritis tends to affect those joints that are used and abused the most. Therefore, the pattern of arthritis is an indicator of the type of activity of the person during life. Whether football player or ballerina, computer operator or jogger, the evidence of habitual activity or long-term physically strenuous habits will be evidenced by some degenerative changes in the joints. Schmorl's nodules also are related to intense physical activity. They are protrusions of intervertebral disk material into the bones of adjacent vertebra. They are commonly found when examining skeletal remains and are seen on x-ray, but are not distinctive enough to be useful in identification. An anthropologist knows how to identify each of these kinds of bony changes and to discern any pattern that might be there.

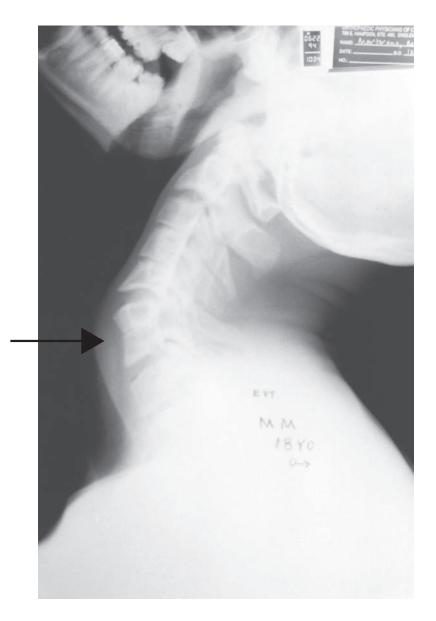

Figure 70 This lateral x-ray of the cervical spine shows congenitally fused sixth and seventh vertebrae. This kind of rare condition can help in determining identity. (Photo courtesy of James Quale, MD, Swedish Medical Center.)

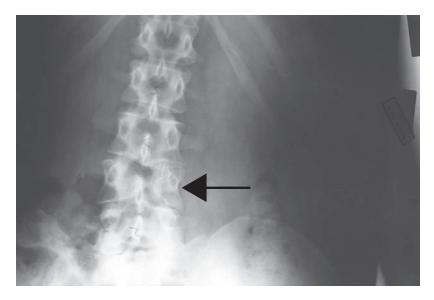

Figure 71 An anterior-posterior X-ray of the lumbar spine shows an unusual condition, "butterfly vertebra," of L-4. This anomaly is congenital. (Photo courtesy of James Quale, MD, Swedish Medical Center.)

Many congenital anomalies (Figure 71) such as fused vertebra or hemivertebra will cause alterations in a person's appearance such as a short neck or lateral curvature of the spine (scoliosis) that is apparent in infancy or early childhood. Idiopathic scoliosis is a developmental problem that appears at about the age of puberty (Figure 72). These abnormal curvatures will have been easily seen during life and these people will likely have had many X-rays.

Cervical ribs (extra ribs arising from cervical vertebra) (Figure 73) and bifurcated ribs (Figure 74) are distinctive, but seldom cause symptoms. Cervical ribs are always seen on chest X-rays, so if you can find a chest X-ray of a suspected victim you can make an identification.

Kyphosis or humpback can be caused by many things but is most common in older women who are osteoporotic and have had vertebral compression fractures. Most people with significant deformity will have had multiple episodes of medical care and distinctive X-rays.

Ankylosing spondylitis, more common in young males than females, starts with low back pain. As it progresses, ligaments in the spine become ossified and a poker spine is the result. In a few cases the spine is erect, but in most cases the spine has a severe flexion deformity. The deformity, as well as X-rays of the spine, is unique in each person.

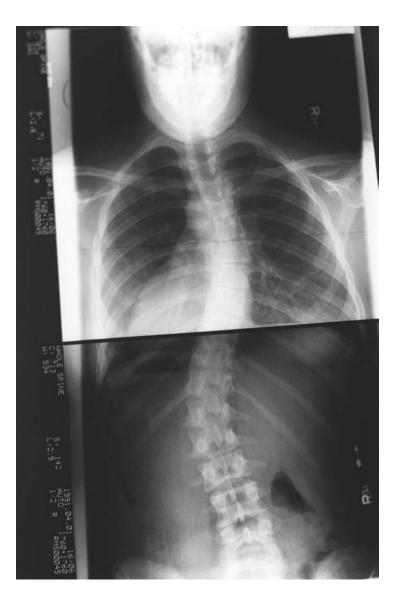

Figure 72 Idiopathic scoliosis of the spine presents an exaggerated curve from side to side. In its severe form, this condition can be seen easily in life. (Photo courtesy of James Quale, MD, Swedish Medical Center.)

Infections of the spine, bacterial or tubercular, destroy disk spaces and the vertebral bodies. Each infection is unique and leaves distinctive x-ray changes (Figure 75). People who have had spinal infections will have been

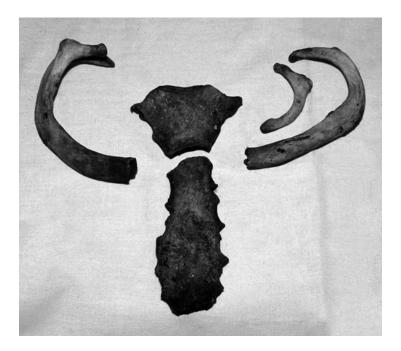

Figure 73 A cervical rib is an anomaly that should be visible on chest x-rays. The forensic anthropologist needs to determine if an extra rib found with a skeleton is a cervical rib or whether it represents a second individual. (Photo courtesy of R. B. Pickering.)

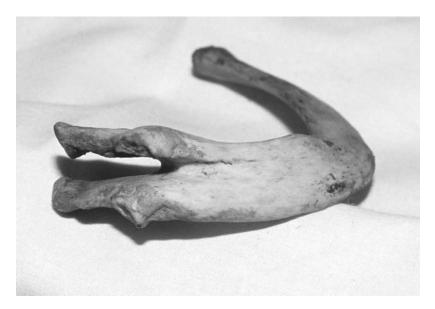

Figure 74 Bifurcated ribs also should be easily identifiable on chest x-rays. (Photo courtesy of R. B. Pickering.)

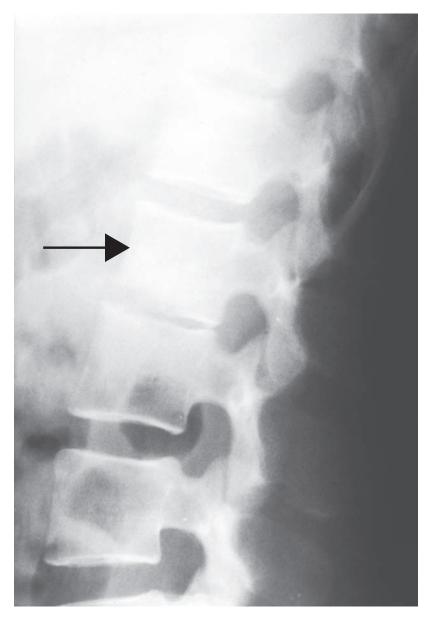

Figure 75 A lateral x-ray of the spine shows a disk space infection and osteomyelitis of the inferior portion of L-2 vertebral body. (Photo courtesy of James Quale, MD, Swedish Medical Center.)

hospitalized for extended periods of time during their treatment and have many X-rays on file.

Osteomyelitis (bacterial infections) of bones of the extremities also leaves distinctive marks (Figure 76). During active phases of the infections

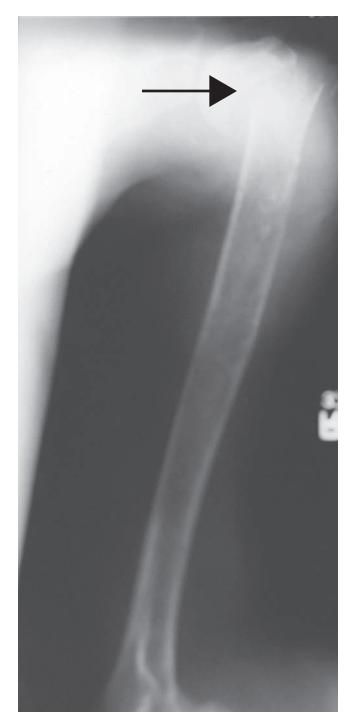

Figure 76 An x-ray of the humerus shows osteomyelitis with a fractured head. (Photo courtesy of James Quale, MD, Swedish Medical Center.)

draining wounds will be present and, even if healing is attained, permanent bony deformity with permanent x-ray changes will persist.

Bone spurs usually occur near epiphyses of long bones. These bony prominences can be felt near the joints and are evident on x-rays. Bone cysts look distinctive on x-rays but may not cause any symptoms unless the bone fractures, a common occurrence because the cyst weakens the bone (Figure 77). The appearance of both spurs and cysts in bones may be unique enough to aid in identification.

Primary malignant tumors in bones are almost universally fatal. Treatment of these tumors is usually by amputation. Each amputation is unique. Metastatic cancer to bone leaves holes in the bones, visible on x-ray, that differ for each person.

Metabolic diseases, such as gout or rickets, produce bone changes that may not show x-ray changes different enough to aid in identification. Many other disease processes will leave their mark on the skeleton, but are rare and often not helpful.

In summary, congenital abnormalities and disease processes that affect bones during life can leave permanent changes on the skeleton that can aid in narrowing an investigation for the possible identity of victims. If you find significant deformities on skeletal remains, it is probable that this person had significant problems during life and that someone, either family or a medical specialist, is going to know about those problems. If you are lucky, someone will have recorded these problems on medical records and with x-rays.

If the skeletal remains you are investigating has significant bony abnormalities, you have made a positive first step in identifying your subject. Get your forensic anthropologist and physician together to tell you how these bony changes would have affected your subject during life. You want to know how this person looked during life and what any acquaintances would have seen. If they tell you that your subject had a severely deformed spine, you have specific questions to ask during your investigation.

Follow-Up Steps for Skeletal Abnormalities

- 1. Document all evidence of skeletal abnormalities with good photographs.
- 2. X-ray all skeletal remains to look for evidence of trauma or disease.
- 3. Separate ante, peri, and postmortem trauma.
- 4. Use your outside experts to tell you what effect skeletal changes would have on a person during life.
- 5. Use this information to narrow your field of investigation.

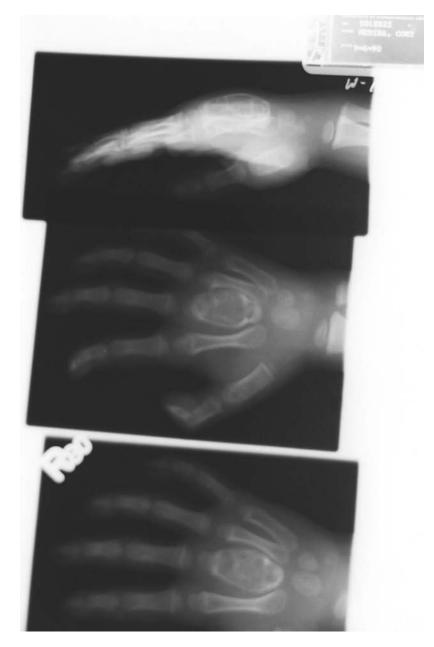

Figure 77 This dramatic set of x-rays presents a bone cyst on the third metacarpal of the hand. (Photo courtesy of James Quale, MD, Swedish Medical Center.)

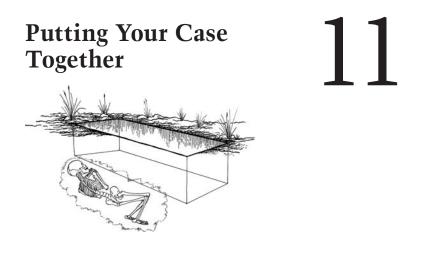

Let's go back to our original case, the body found by John Brown (Chapter 2). You have gathered all of the information, now what are you going to do with it? The district attorney (DA), as well as the press, is anxious to have some answers. Who was this person? When did death occur? Was it homicide? What's your evidence and can it stand up in court? Should the DA be considering charges against somebody?

You have found some answers. This is a case of complete skeletal remains found in the woods. You know these are not ancient remains because your subject was wearing jeans and 2001 coins were found with the body. Your subject must have died during or after 2001.

The consulting forensic anthropologist made a complete inventory of the remains at the scene before the skeleton was removed and found that all the bones were present. After thorough evaluation in the lab, your anthropologist told you that the subject was an adult Caucasian male, aged 20 to 30, and 5'8" to 5'10" tall. X-rays of your subject's right ankle showed that he fractured this ankle sometime as an adult. There is a screw in the medial malleolus. The x-ray of this ankle could lead to a probable identification if antemortem x-rays can be found for comparison. Rodents have done minimal damage to the bones, but there is evidence of gnawing. There is no carnivore damage.

The consulting forensic odontologist told you that all four third molars had been pulled many years previous to the death of your subject and that there are amalgam fillings in the upper right first molar and the lower left second molar. He x-rayed the teeth and will be able to make a positive identification if x-rays are located for comparison. Completed root formation of the teeth indicates that this subject was more than 25 years old.

The forensic anthropologist found more than just the coins and jeans material during the scene investigation. Two bullets, which your ballistic expert identified as .30-30 caliber, were discovered under the skeletal remains

when the ground was screened. There was a comminuted fracture of the left fifth rib posteriorly with some bullet fragments that can be seen on x-rays of the subject. Close evaluation of this fracture in the rib indicates that this was caused by a bullet entering posteriorly. Exit of the bullet must have been anteriorly through the costal cartilage, which is no longer present. This discovery of bullets with fragments in the rib raises the suspicion that your subject died from gunshot wounds.

Because no insect fragments were found around the completely skeletonized human remains, no entomologist was called. If soft tissue had been found on the skeleton, an entomologist could have provided additional information about time of death.

A botanist from the local university examined the remains before removal and told you that death had to have occurred more than two years previously, based on plant growth in and around the skeleton.

At this point you know that a 5'8" to 5'10" adult Caucasian male aged 25 to 30 died more than 2 and less than 13 years ago. Other information you learned from your investigation opens some avenues for speculation. The scene where your subject was found is important. The scene is in a forested area at an elevation of 2,200 feet, 10 miles southwest of the nearest town. An old farm road runs through the area and the body was found 50 yards from this road. Several farms surround this forested area and the nearest buildings are one quarter mile northwest of the site where the subject was discovered.

The local wildlife officer told you that bird hunting is common in the area. Bird hunting is almost universally done with shotguns, not rifles. Deer are rarely found in this area so large-caliber rifle hunting would be unlikely. With homes near the area, target shooting with large-caliber rifles would be unwelcome and would draw attention. Officers from your department have interviewed nearby residents who have no recollection of frequent gunfire in the area.

Your forensic anthropologist has given you one additional piece of information. When discovered, your subject was lying face down with his legs extended and his arms straight at his side. If your subject was killed by gunshot wounds, it was probably intentional, not accidental. Your subject must have been shot at the scene while lying prone. It is probable that .30-30 bullets would have passed through his body. If he was standing or was shot elsewhere, these bullets would not have been found directly under the skeletal remains. This evidence points to homicide.

With this information in hand, your search of missing persons records on the NCIC computer turns up 50 undiscovered Caucasian male subjects, age 25 to 30, who disappeared in this country over the past 13 years. As five of them disappeared in your state, you requested their records as the first step. Review of the dental records by the odontologist and x-rays by the forensic anthropologist and a radiologist produce a match with a 27-year-old male who was reported missing 6 years ago in a city 20 miles away.

Your final report to the district attorney identifies your subject as Eustace Hinklemuff whose last known address was 1234 Main Street, Gotham Center. His long criminal record identifies him as a drug dealer with multiple arrests. It is your opinion that his death was due to homicide by an unknown assailant or assailants at the location where his remains was discovered.

Further investigation of the missing person case and narcotic division records in the Gotham Center Police Department produces information that your victim had been involved in a dispute with two known drug dealers who were attempting to take over the territory controlled by your victim. These two people were arrested.

Because your investigation was thoroughly documented, your evidence and identification confirmed by your expert's testimony was completely accepted at the trial. After additional testimony by associates of the victim and the accused, the jury began deliberation.

This scenario illustrates the way in which a forensic anthropologist can help you in solving a complex case that involves skeletal remains. In this case, the consulting forensic anthropologist provided essential information that led to the solution of a homicide.

Closing the Case, Closing the Book

Every death investigation raises three questions: Who is this person? When did this person die? What caused this person's death? Most of the time, these answers are clear and straightforward. But even in apparently obvious situations, the investigation can rarely be completed by a single person; additional experts are usually needed to give final answers to these three questions.

In a witnessed death, at least some of the questions have readily apparent answers. Because the death is observed, the time can be documented, and most of the time identification can be made by the witnesses. In cases where the person is unknown to the witnesses, identification usually can be made from personal effects, such as driver's license or similar forms.

The cause in sudden, unexpected deaths requires investigation by a pathologist. A forensic pathologist, trained to identify causes of death due to violence, will be best able to give answers in situations where criminal activity is suspected. Even in deaths due to motor vehicle accidents, an autopsy is indicated. Was the person alive or dead before the accident? Was the accident caused by a heart attack or stroke? Was the accident due to drug or alcohol intoxication?

In unwitnessed deaths, the problem becomes more complicated. Identification usually can still be made from personal effects, such as ID cards with photos. When no personal effects are found, fingerprinting of the deceased often can lead to identification. Visual identification by associates of the deceased is possible as long as the death is recent and decomposition has not advanced.

Time of death is more uncertain. The only thing known with certainty is that death occurred between the time the person was last seen alive and the time the body was discovered. The condition of the body may help the coroner or medical examiner narrow the time further.

Cause of death determination absolutely depends on a forensic autopsy. These deaths are homicides until proven otherwise. Even apparent motor vehicle accidents can mask homicides or suicides.

In deaths involving a badly decomposed body or skeletal remains, the degree of difficulty increases geometrically. With loss of facial features and finger skin for fingerprints, identification will be possible only with skilled technical assistance. Even if ID cards are present with the body, corroboration that this material belongs to the deceased is necessary.

A forensic odontologist can furnish that positive corroboration if antemortem dental x-rays are available for comparison with the x-rays made at autopsy. If no films for comparison are available, then other expertise will be required, but chances of absolute identification diminish.

A forensic pathologist's examination of a decomposed body may yield little information if the internal organs are gone. In most cases, the pathologist will ask a forensic anthropologist to perform an additional examination.

If the only thing remaining of the body is the skeleton, then examination by a forensic anthropologist is your only chance of finding answers to the three questions listed above. There are two ways to seek answers from a forensic anthropologist. One way is by recruiting a bunch of people to go out to the scene and gather up all the bones they can find. You may end up with the jawbone of an ass and a rabbit's femur that someone thought was a metatarsal or you may miss some of the essential bones from your skeleton. Once this is done, you can box up everything you find and send it to an expert somewhere. This expert will be able to reconstruct the skeleton, and if enough bones are present, the expert should be able to give you an indication of the race, sex, age, and stature of the deceased.

That is often the way it had to be done in the past. Today, there is a better way. Instead of picking up the remains yourself, you can get a forensic anthropologist to accompany you to the scene to recover the skeletal remains. There are enough qualified forensic anthropologists across the country that you should be able to locate one in your region. That, of course, requires some planning. You need to identify and establish a relationship with a qualified forensic anthropologist before the need for one arises. All members or fellows of the American Academy of Forensic Sciences are listed in the AAFS Directory. What can you expect from a forensic anthropologist at the scene? You can expect two things: one, finding all the bones from the skeletal remains, and two, reconstructing the context at the site. This is particularly important if the remains are scattered or burned. Your forensic anthropologist also will be able to tell whether more than one body is present. That information would be nice to know before you ship the bones off because it will change your investigation. More than that, the positioning of the remains may yield valuable clues to the circumstances of death.

Let's go back to our scenario of the body found by John Brown. An expert to whom you sent a box of bones would not immediately know that the remains were lying face down when found. If you sent adequate photos of the scene along with the bones, the expert could figure that out, but that important clue would be immediately known by your forensic anthropologist at the scene. The finding of posterior rib fractures on the remains caused by gunshot injuries would lead the forensic anthropologist at the scene to search for bullets, which were ultimately found under the remains indicating that death occurred at that site. The expert looking at your box of bones would know that there was a gunshot injury, but the chance of finding the bullets under the remains would have been lost.

A laboratory examination by a forensic anthropologist will be directed toward identifying biological characteristics, such as race/ethnicity, sex, age, and stature of the deceased person. The ability to make these determinations depends on the completeness of the remains; the more complete the remains, the more certain the determination. By working at the scene, a forensic anthropologist can tell you immediately if the remains is complete and can help you find scattered remains if not. A local wildlife officer can be an additional resource in finding scattered remains. This person should be asked to come to the scene before the bones are picked up because the pattern of scatter may point to a predator that carried the missing bones. The wildlife officer will be of help in this instance as the officer will usually understand the habits of each predator in the area.

Knowing the race/ethnicity, sex, age, and stature of the deceased person does not mean that you have identified that person. The forensic anthropologist will find any individual skeletal anomalies or pathology that can help make the identification assuming that antemortem medical records can be found and matched with the postmortem findings.

Time of death in decomposed and fully skeletonized remains is frequently difficult to determine. A forensic anthropologist can help determine a range of time by finding artifacts that give information about when the deceased was still alive. Additional experts, such as an entomologist and botanist, also can provide a range of time that the remains were present at the site by studying the insect infestation and plant growth around the remains. If you can identify the skeletal remains, you can narrow the range for time of death to the period between the time the person was last seen alive and the time when the remains was discovered.

The cause of death in decomposing and skeletonized remains is usually difficult to determine. If you are lucky and enough soft tissue is present on decomposing skeletal remains, a forensic pathologist may discover the cause. In fully skeletonized remains, a forensic anthropologist may find subtle changes on the bones that identify the kind of trauma that caused the death. A forensic toxicologist may discover poisons or drugs that produced death. In many cases, the cause will never be discovered.

There are some important steps you can take to facilitate your investigation of decomposing and skeletonized remains. The following are major points of emphasis made in this book.

- 1. Investigation of semiskeletal or skeletal remains requires a team approach. You cannot do the investigation by yourself.
- 2. Make certain that you do a complete investigation.
- 3. Do not move the body before your investigation is complete.
- 4. A qualified forensic anthropologist is your best resource for identifying skeletal remains.
- 5. Bring whatever expertise you need to the scene.
- 6. Identify the experts you may need for a skeletal recovery as part of your preplanning.
- 7. Establish ground rules with your experts on how they will help you before the investigation begins.
- 8. Plan in advance for what basic equipment will be needed.
- 9. Photograph and videotape every phase of the investigation.
- 10. Keep meticulous records. Your testimony in court will only be as good as your records. Memory is fallible.

Your office may already have all of the appropriate procedures and forms for recording data in place. You may regularly attend training sessions to continually improve your skills and keep your processes up to date. The authors strongly encourage you to join the appropriate local, regional, and national organizations that set the standards for forensic investigation and can help you improve your skills.

The report forms presented in the appendices are suggestions for your use. The important point is to be prepared and have report forms ready to use the next time you must investigate a case of human remains. The principal reason to have prepared forms is to help you make certain that you have covered every facet of the case during your investigation. It is easy to forget things in the heat of the moment. If you have a form asking about each step in the case, you are forced to answer that question and your investigation is more likely to be complete. Standardized forms allow agencies to transfer information back and forth in a manner that minimizes the chances of misinterpretation. In addition, you will have recorded that information and it will be available for your review and testimony if the case goes to trial. The value of your testimony will be based solely on what you can document with your records.

Appendix: Report Forms

- Humans Remains Investigation: Cover Sheet
- Humans Remains Investigation: Forensic Anthropology Summary
- Humans Remains Investigation: General Information
- Humans Remains Investigation: Contextual Description
- Humans Remains Investigation: Recovery Area
- Humans Remains Investigation: General Description of Remains
- Humans Remains Investigation: Inventory
- Humans Remains Investigation: Photo and Video Inventory

Human Remains Investigation: Cover Sheet

This report provides a summary of your investigation. It identifies the case jurisdiction, the lead investigator, when and who reported the remains, where it was located, who worked on the case from other agencies, the identification of the remains, and its final disposition.

A key feature is the assigned case number. This should be assigned by the jurisdiction in which the case is located. It must be the same number for every report form and for every agency assisting in the investigation. If different agencies use different numbers, the chances for confusion and loss of clues and data increase.

| HUMAN REMAINS INVESTIGATION: | COVER SHEET |
|--|-------------|
| JURISDICTION: | |
| CASE NUMBER: | |
| INVESTIGATOR IN CHARGE: | PHONE: |
| DATE OF INITIAL REPORT: | |
| REPORTING PARTY: | |
| LOCATION OF REMAINS: | |
| AGENCIES INVOLVED/INVESTIGATOR/PHONE NUMBER | |
| Sheriff's office: | |
| Police department: | |
| District attorney's office: | |
| State agency: | |
| Federal agency: | |
| Other: | |
| CONSULTANTS/PHONE NUMBER | |
| Forensic anthropologist: | |
| Forensic pathologist: | |
| Forensic odontologist: | |
| Entomologist: | |
| Botanist: | |
| Other: | |
| IDENTIFICATION OF REMAINS | |
| Subject: | |
| By: | Date: |
| Method: | |
| FINAL DISPOSITION: | |

Human Remains Investigation: Forensic Anthropology Summary

This is the summary that you want your forensic anthropology consultant to provide. This report identifies specific physical information about your subject and allows you to compare it to information about a suspected victim.

Using our example of the body found by John Brown, you can compare what the anthropologist tells you about the remains with the information you have about a missing subject. This information should assist you in making a positive identification of the remains.

| SUBJECT INFORMATION | SUSPECTED VICTIM |
|---------------------------------|---------------------------------|
| SUBJECT NUMBER: 1 | SUBJECT NUMBER: 1 |
| RACE/ETHNICITY: Caucasian | RACE/ETHNICITY: Caucasian |
| SEX: Male | SEX: Male |
| AGE: 25–30 | AGE: 27 |
| STATURE: 5´8″–5´10″ | STATURE: 5´8″ |
| INDIVIDUAL CHARACTERISTICS: | INDIVIDUAL CHARACTERISTICS: |
| all third molars absent | all third molars absent |
| right upper first molar filling | right upper first molar filling |
| left lower third molar filling | left lower third molar filling |
| old right ankle fracture | old right ankle fracture |
| with malleolar screw | with malleolar screw |

Human Remains Investigation: Forensic Anthropology Summary

Human Remains Investigation: General Information

This form inventories the personal effects and artifacts from the scene of the discovered remains and identifies the repository of the remains, personal effects, and artifacts. We have all had experience with relatives claiming that the victim's \$10,000 diamond ring is missing. A record of the inventory of all personal effects found at the scene protects you from spurious claims. Specific identification of the repository of these effects is important when you are trying to locate them two years after the fact.

| HUMAN REMAINS INVESTIGATION: GENERAL INFORMATION | | |
|--|--------|--|
| JURISDICTION: | | |
| CASE NUMBER: | | |
| INVESTIGATOR IN CHARGE: | PHONE: | |
| THIS REPORT COMPLETED BY: | DATE: | |
| DATE REMAINS REPORTED: | | |
| DATE REMAINS RECOVERED: | | |
| IDENTIFICATION OF REMAINS IF KNOWN: | | |
| REPOSITORY OF REMAINS: | | |
| INVENTORY OF CLOTHING: | BY: | |
| | | |
| REPOSITORY OF CLOTHING: | | |
| INVENTORY OF PERSONAL EFFECTS: | BY: | |
| | | |
| | | |
| REPOSITORY OF PERSONAL EFFECTS: | | |
| | | |
| INVENTORY OF ADDITIONAL ARTIFACTS FROM SITE: | BY: | |
| | | |
| REPOSITORY OF ARTIFACTS: | | |

Human Remains Investigation: Contextual Description

This form identifies the site of and access to the discovered remains. The altitude, microenvironment, and vegetation zone are important features that may assist in determining how long the remains have been at the site.

| HUMAN REMAINS INVESTIGATION: CONTEXTUAL DESCRIPTION | | |
|---|--------|--|
| JURISDICTION: | | |
| CASE NUMBER: | | |
| INVESTIGATOR IN CHARGE: | PHONE: | |
| SEARCH AREA: | | |
| LOCATION OF REMAINS: | | |
| ACCESS TO AREA: | | |
| ALTITUDE: | | |
| MICROENVIRONMENT: | | |
| VEGETATION ZONE: (circle one) | | |
| Forest | Swamp | |
| Grassland | City | |
| Cleared Land | | |
| NEARBY ARCHITECTURAL FEATURES: | | |
| ANIMAL ACTIVITY: | | |
| NOTES: | | |
| | | |
| | | |
| | | |
| | | |
| | | |
| | | |
| | | |

Human Remains Investigation: Recovery Area

This form records information about the specific recovery area and identifies consultants who may have taken samples from the site.

Evidence of postmortem animal and human disturbance helps separate changes that occurred after deposition of the remains from things that happened at the time of death, which may help determine the cause and manner of death.

| HUMAN REMAINS INVESTIGATION: RECOVERY AREA | | |
|---|--------|--|
| JURISDICTION: | | |
| CASE NUMBER: | | |
| INVESTIGATOR IN CHARGE: | PHONE: | |
| DATE OF RECOVERY: | | |
| RECOVERY BY: | | |
| LOCATION OR RECOVERY AREA: | | |
| ALTITUDE: | | |
| MICROENVIRONMENT: | | |
| EXPOSURE TO SUNLIGHT: | | |
| TEMPERATURE RANGE FOR AREA: | | |
| GROUND COVER: | | |
| SURROUNDING VEGETATION: | | |
| SOIL SAMPLE: | | |
| Taken by: | Phone: | |
| Laboratory: | | |
| INSECT SAMPLES: | | |
| Live | Dead | |
| | Dead | |
| Taken by: | Phone: | |
| Laboratory: | | |
| EVIDENCE OF POSTMORTEM ANIMAL OR HUMAN DISTURBANCE: | | |
| EVIDENCE OF PERIMORTEM HUMAN DISTURBANCE: | | |

Human Remains Investigation: General Description of Remains

This report is important for two reasons. If completely filled out, it makes certain that the remains and its disposition at the site are fully described. This record may be essential for your testimony in court later. Your forensic anthropologist should fill this out at the scene.

If for some reason you have failed to ask a forensic anthropologist to help you recover the remains and you suddenly appear with a bag of bones, this information will help the anthropologist who performs the laboratory investigation on those remains. You will have a second-class investigation, but it is better than presenting no information at all.

HUMAN REMAINS INVESTIGATION: GENERAL DESCRIPTION OF REMAINS

| JURISDICTION: | | |
|------------------------------------|-----------------------------|------------|
| CASE NUMBER: | | |
| INVESTIGATOR IN CHARGE: | PHONE | : |
| DATE OF RECOVERY: | | |
| PROBABLE NUMBER OF REMAINS: (| circle one) | |
| Single | | |
| Multiple number | | |
| Indeterminant commingled remains | | |
| MODE OF DISPOSITION OF REMAIN | S (circle one) | |
| On surface | | |
| Exposed | | |
| Covered with | | |
| In vehicle | In building | |
| Buried (depth) | | |
| Partially buried | | |
| Was disposition: (circle one) | | |
| Accidental | Intentional | Unknown |
| Evidence of restraint: | | |
| INTEGRITY OF REMAINS: (circle one) | | |
| Complete body | Partially skeletal | Skeletal |
| Description: | | |
| COMPLETENESS OF REMAINS: (circle | e one) | |
| Complete and intact | Complete but disarticulated | Incomplete |

| HUMAN REMAINS INVESTIGATION: | | |
|--------------------------------|--|--|
| GENERAL DESCRIPTION OF REMAINS | | |

| JURISDICTION: | | | | |
|---------------------------------------|---------------------------------|-------------------|--|--|
| CASE NUMBER: | | | | |
| DEGREE OF DECOMPOSITION: (circle one) | | | | |
| No/minimal decomposition | | | | |
| Bloating/discoloration | | | | |
| Major soft tissue decom | Major soft tissue decomposition | | | |
| Remains mostly skeletor | nized | | | |
| Remains completely ske | letonized | | | |
| Skeletal deterioration | | | | |
| EVIDENCE OF CREMATI | ON: (circle one) | | | |
| LOCATION: In situ | | Other location | | |
| EVIDENCE: Burned soil or | vegetation | Accelerant | | |
| SAMPLES TAKEN: | | | | |
| By: | | Phone: | | |
| Laboratory: | | | | |
| BODY ORIENTATION (ax | tis of body): | | | |
| BODY POSITION (e.g., pro | one, supine, flexed on side — 1 | right/left) | | |
| LIMB ORIENTATION: STRAIGHT DEC | | DEGREE OF FLEXION | | |
| Head | | | | |
| Right arm | | | | |
| Left arm | | | | |
| Right leg | | | | |
| Left leg | | | | |
| Hand position: | right | | | |
| | left | | | |
| NOTE | | | | |
| NOTES: | | | | |
| | | | | |
| | | | | |
| | | | | |
| | | | | |
| | | | | |
| | | | | |
| | | | | |

Human Remains Investigation: Inventory

Everything should be inventoried: the remains, the clothing, the personal effects, and any other items found at the scene. The persons doing the inventory should be identified. In most cases, it is wise to have two people doing the inventory, particularly if there are valuable items involved. Every inventoried item should be identified by number and recorded on separate sheets for remains, clothing, personal effects, and other items.

| HUMAN REMAINS INVESTIGATION: INVENTORY | | | |
|---|------------------|--|--|
| JURISDICTION: | | | |
| CASE NUMBER: | | | |
| BY: | DATE: | | |
| LABEL EVERY ITEM WITH APPROPRIATE IDENTIFICATION TAGS | | | |
| Number | Description | | |
| | | | |
| | Remains | | |
| | Clothing | | |
| | Personal effects | | |
| | Other items | | |
| | | | |

Human Remains Investigation: Photo and Video Inventory

Photograph and videotape as much of your investigation as you can. Make sure that you make a record of everything that you do photograph. This can form a permanent record of your investigation that may be invaluable at a trial as it documents what you have done.

| HUMAN REMAINS INVESTIGATION: PHOTO AND VIDEO INVENTORY | | | | |
|--|-------------|------|--------|----|
| JURISDICTION | I: | | | |
| CASE NUMBER | | | | |
| INVESTIGATO | | | | |
| PHOTOGRAPH | IS | | PHONE: | |
| Number | Description | Date | Time | Ву |
| | | | | |
| | | | | |
| | | | | |
| | | | | |
| VIDEOS | | | | |
| Number | Description | Date | Time | By |
| | | | | |
| | | | | |
| | | | | |
| | | | | |
| | | | | |
| | | | | |
| | | | | |
| | | | | |
| | | | | |
| | | | | |
| | | | | |
| | | | | |
| | | | | |
| | | | | |
| | | | | |
| | | | - | |

Glossary

Although not all of these terms appear in this book, they may appear in medical reports that you receive. Having these definitions will help you understand these reports.

acetabulum: pelvic socket for the head of the femur (hip socket) **acromion** part of the scapular bone that forms the point of the shoulder adipocere brown, waxlike substance composed of fatty acids and calcium soaps produced by the terminal decomposition of a body **anomaly** deviation from normal; something contrary to the general rule or to what is expected antemortem before death anterior before or in front of **anthropology** the study of humans and their cultures apophysis a projection from bone without an independent center of ossification **archaeology** study of extinct human civilizations arthritis inflammation of a joint, usually accompanied by pain, swelling, and changes in structure artifact anything artificially produced; a simple manmade object astragalus old term for talus; ball of ankle joint **biological** pertaining to the science of life and living things biological degradation breakdown of organic materials into simple chemicals by biochemical processes calcaneus (os calcis) heel bone **calvarium** dome-like superior portion of the cranium carpus (carpal bones) the eight bones of the wrist joint caudal toward the tail, in a posterior direction **cervical** in the region of the neck clavicle collar bone **coccvx** tail bone **comminuted** broken in more than two pieces condyle a rounded protuberance at the end of a bone forming a portion of the joint **congenital** present at birth coracoid process process on upper anterior surface of scapula **coronal plane** plane dividing the body into front and back portions

- corpus principal part of any organ; any mass or body
- costal pertaining to a rib
- cranium the portion of the skull that encloses the brain
- **crest** a ridge or elongated prominence on a bone
- cuboid one of the tarsal bones
- degenerative deterioration of an organ or structure such as a joint
- dentition the type, number, and arrangement of teeth in the dental arch
- diaphysis the shaft or middle part of a long cylindrical bone
- digit a finger or toe
- distal farthest from the center; anatomically—of the lower end of any structure
- **DNA** deoxyribonucleic acid; chemical basis of heredity, the carrier of genetic information
- ectocranial outside of the cranium
- entomology the study of insects
- epiphysis the center of bone growth at the end of long bones, separated from the rest of the bone in early life by cartilage
- **ethmoid bone** bone that forms the roof of the nasal fossa and part of the floor of the anterior fossa of the skull
- **external** on the outside of the body
- femur thigh bone
- **åbula** the smaller of the two lower leg bones
- fontanel the soft spot lying between the cranial bones of a fetus
- foramen a hole in a bone for the passage of vessels or nerves
- forensic pertaining to the law, legal
- fossa a furrow or shallow depression
- fracture a broken or cracked bone
- frontal anterior
- frontal bone forehead bone
- genu pertaining to the knee
- head proximal end of any bone; the skull
- hematoma a mass of blood (usually clotted) in an organ, tissue, or space
- hemivertebra congenital absence of half a vertebra
- humerus upper arm bone
- **hyoid bone** horseshoe-shaped bone lying at the base of the tongue consisting of a left wing, body, and right wing
- idiopathic condition without recognizable cause
- ilium one of the three bones that make up the innominate bone; the superior and widest part
- inferior beneath, lower, below
- **innominate bone** the bony portion of the pelvis that consists of the three fused bones, the ilium, ischium, and pubis
- internal within the body

intervertebral disk broad or flattened disk of fibrocartilage between the bodies of the vertebrae **intracranial** inside the cranium ischium lower portion of the innominate bone kyphosis exaggeration of the normal posterior curve of the spine; hunchback **lip** a liplike structure forming the border of an opening or groove **lumbar** the lower back between the thorax and pelvis mandible lower jaw manubrium upper portion of the sternum or breastbone mastoid prominent process of the temporal bone located just behind the ear maxilla upper jaw bone medial toward the middle medicolegal related to medical jurisprudence or forensic medicine metacarpals bones of the hand metaphysis portion of bone between the diaphysis and epiphysis metastatic secondary growth of a malignancy in a new location metatarsal bones of the forefoot morphology science of structure and form without regard to function **nasal** pertaining to the nose navicular bone in the wrist and mid-foot obturator foramen opening on each side of the front of the pelvis occipital bone bone in the back part of the skull occiput the back part of the skull odontologist a dentist or dental surgeon **olecranon** point of the elbow; proximal end of the ulna orbit the bony cavity that contains and protects the eyeball ossidcation formation of bone **osteology** the science of structure and function of bone osteomyelitis infection in bone palate the roof of the mouth including both the bony hard palate and the soft palate parietal bone one of the two bones that together form the roof and sides of the skull **pathology** study of the nature and cause of disease **pelvic inlet** upper pelvic entrance pelvis the bony structure formed by the innominate bones, sacrum, and coccyx **perimortem** at or around the time of death periosteum the fibrous sleeve that surrounds bone phalanges bones of a finger or toe posterior toward the rear

- postmortem after death
- process a projection or outgrowth of bone
- prosthesis replacement of a missing part by an artificial substitute
- proximal nearest the point of attachment, center of the body, or point of reference
- **pseudo** prefix meaning false
- **pubis** anterior part of the innominate bone
- radius the outer and shorter forearm bone
- sacroiliac joint joint between the innominate bone and the sacrum
- sacrum triangular bone at the base of the spine normally made up of five fused vertebra
- sagittal plane anterior-posterior plane that divides the body into right and left halves
- scapula shoulder blade
- sciatic notch posterior indentation of innominate bone that separates the ilium and ischium
- scoliosis lateral curvature of the spine
- sinus a natural cavity within a bone
- skull the bony framework of the head, composed of 8 cranial bones, 14 facial bones, and the teeth
- spine a sharp process of bone; the spinal column consists of 33 vertebrae: 7 cervical, 12 thoracic, 5 lumbar, 5 sacral, and 4 coccygeal
- sternum the breastbone
- superácial confined to the surface
- superior situated above something else; higher than
- supraorbital above the orbit
- talus the ankle bone articulating with the tibia, fibula, calcaneus, and navicular
- tarsal bones the seven bones that make up the mid- and hind-foot
- temporal bone a bone on both sides of the skull
- **thorax** the rib cage and chest cavity
- tibia the shin bone
- trochanter either of two bony processes below the neck of the femur
- tubercle a small rounded elevation on a bone
- tuberosity an elevated round process on a bone
- **ulna** the inner, longer forearm bone
- **ventral** pertaining to the anterior or front portion of the body
- vertebra any one of the 33 bony segments of the spinal column
- **vertex** the top of the head
- xiphoid process the lowest portion of the sternum
- zygomatic bone cheekbone, the bone on either side of the face below the eye

Bibliography

- American Academy of Orthopaedic Surgeons, Orthopaedic Knowledge Update-I. Chicago: American Academy of Orthopaedic Surgeons, 1984.
- Bass, W. M. Time interval since death. In *Human Identification*, ed. T.A. Rathbun and J.E. Buikstra. Springfield, IL: Charles C Thomas, 1984, 136–47.
- Brady, W. J. Outline of Death Investigation, Oregon State Medical Examiners Office, 1982, 41.
- Catts, E.P., and Haskell, N.H. *Entomology and Death: A Procedural Guide*. Clemson, SC: Joyce's Print Shop, 1990, chap. 8.
- Coyle, J. M. Nonhuman DNA Typing: à eory and Casework Applications. New York: Taylor & Francis, 2007.
- Dwight, T. The identification of human skeleton. A medicolegal study (prize essay). Boston: Massachusetts Medical Society, 1878.
- Farley, M.A., and Harrington, J.J., eds. *Forensic DNA Technology*. Chelsea, MI: Lewis Publishers, 1991, chap. 3.
- Gill, G.W. Craniofacial criteria in the skeletal attribution of race. In *Forensic Osteology*, 2nd ed., ed. K.J. Reichs. Springfield, IL: Charles C Thomas, 1998, 293–317.
- Goldstein, J.L. and Brown, M.S. *Harrison's Principles of Internal Medicine*, 12th ed. New York: McGraw-Hill, 1991, 22.
- Iscan, M.Y., and Kennedy, K.A.R. *Reconstruction of Life from the Skeleton*. New York: Alan R. Liss, 1989, 238–53.
- Kerley, E. Recent developments in forensic anthropology. Yearbook of Physical Anthropology 21 (1978): 160–73.
- Klonaris, N.S. and Furue, T. Photographic superimposition in dental identification. Is a picture worth a thousand words? *Journal of Forensic Sciences* 25, 4 (1980): 859–65.
- Krogman, W.M. A guide to the identification of human skeletal material. *FBI Law Enforcement Bulletin* 8, 8 (1939): 331.
- Krogman, W.M. ά *e Human Skeleton in Forensic Medicine*. Springfield, IL: Charles C Thomas, 1962.
- Krogman, W.M. & *e Human Skeleton in Forensic Medicine*, 2nd ed. Springfield, IL: Charles C Thomas, 1973, 129, 155, 190.
- Leske, G.S., Repa, L.W., and Leske, M.C. Dental public health. In *Public Health and Preventive Medicine*, 11th ed., ed. J.M. Last. New York: Appleton-Century-Crofts, 1980, 1460.
- Levisky, J., MD. Personal communication, 1995.
- Loerzel, R. Alchemy of Bones: Chicago's Luetgert Murder Case of 1897. Urbana, IL: University of Illinois Press, 2003.
- Maples, W.R. and Browning, M. *Dead Men Do Tell Tales*. New York: Doubleday, 1994, 233–36.

- Maxcy-Rosenau, X.X. Dental public health. *Public Health and Preventive Medicine*, 11th ed., ed. J. M. Last. New York: Appleton-Century-Crofts, 1980, chap. 43.
- McKern, T.W., and Stewart, T.D. Skeletal age changes in young American males. Environmental Protection Research Division (Quartermaster Research and Development Center, U.S. Army, Natick, MA), Technical Report EP-45, 1957.
- Pickering, R.B., and Frohman E.M. Determining the ABO blood group of hair and fingernail specimens through the absorption-elution technique. Paper presented at the annual meeting of the American Academy of Forensic Sciences, 1977.
- Rethers, H.F. *History of the American Graves Registration Service*, *Q. M. C. in Europe*, Volume I, Office of the Quartermaster General, n.d.
- Schilling, A.L. A test of the accuracy of facial tissue thickness measurements taken from computed tomography. Master's thesis, Department of Anthropology, University of Tennessee, 1997.
- Schilling, A.L. A test of facial tissue thickness measurements taken from computed tomography. Paper presented at annual meeting of the American Academy of Forensic Sciences, February 9–14, 1998, San Francisco.
- Snow, D.G. Forensic anthropology. *Anthropology beyond the University*, ed. A. Redfield. *Southern Anthropological Society Proceedings* 7 (n.d.): 417.
- Steele, D.G. Estimation of stature from fragments of long limb bones. In *Personal Identification in Mass Disasters*, ed. T.D. Stewart. Washington, D.C.: National Museum of Natural History, 1970, 8597.
- Stewart, T.D. *Essentials of Forensic Anthropology*. Springfield, IL: Charles C Thomas Press, 1979.
- Thomson, H. Murder at Harvard. Boston: Houghton-Mifflin, 1971.
- Wuehrmann, A.H., and Manson-Hing, L.R. *Dental Radiology*, 2nd ed. St. Louis: C.V. Mosby, 1969, 258.

Index

Α

AAFS, see American Academy of Forensic Sciences (AAFS) ABFA, see American Board of Forensic Anthropology (ABFA) Abnormalities follow-up steps, 167 identification of, 21 ABO blood typing, 132–133 Accidental death, 9-10 Accuracy age in children, 90 ancestry assessment, 109-110 Acetaculum, 189 Acromion, 189 Adipocere, 189 African Americans, 105, see also Race/ ethnicity/ancestry Age burned remains report, 40, 41 complete adult skeleton report, 37 complicating factors, 61-62 expectations, forensic anthropologists, 173 flight of orphans, 25 key questions, 90-96 nearly complete remains report, 42, 43 photography, 31 pillar of skeletal identification, 103 radiograph examination, 21 soil disturbances, 47 specific group focus, 18 Algor mortis, 114 Amateurs, collecting remains, 55-56 American Academy of Forensic Sciences (AAFS), 5, 26 American Board of Forensic Anthropology (ABFA), 5 American Revolution, 1 Ancestry, see Race/ethnicity/ancestry Animals bones comparison, 74-75

confused with children's bones, 75 disturbance by, 55-56 DNA databases, 142 field recovery, 67 perimortem trauma, 150-151 postmortem trauma, 150-153 recovery site approach, 7, 50-53 soil disturbances, 49-50 time since death, 117, 119 Ankylosing spondylitis, 162 Anomaly, 189 Antemortem and antemortem trauma burned remains report, 40, 41 complete adult skeleton report, 37, 38-39 defined, 189 fundamentals, 145-149 nearly complete remains report, 43 Anterior, 189 Anthropology, 189 Apophysis, 189 Appearance of bones, 116 Archaeology, 27, 189 Arsenic, 134 Arthritis age indicator, 96 cultural affiliation, 106 defined, 189 pathologic bone changes, 160 Artifacts agreement with remains, 78 ancient or modern remains, 77-78 cultural affiliation, 106 defined, 189 ground rules establishment, 29-30 recovery site approach, 7 recovery site scenario, 9, 11 soil conditions, 49 wedding ring, 3 Astragalus, 189 Australoid peoples, 104 Autopsy cause of death determination, 172 recovery site scenario, 8, 9

B

Bacteria DNA databases, 142 infections, 165, 167 Barbecue pit, remains in, 66 Battle of Bunker Hill, 1–2 Benefits, DNA, 141 Bias, information sharing, 29-30 Bibliography, 193–194 Bifurcated ribs, 162 Biological, 189 Biological characteristics, 31, see also Unusual biological characteristics Biological degradation, 189 Biological stains, 138, 140 Bioterrorism, 138 Birds and bird nests postmortem trauma, 151-153 recovery site scenario, 11 soil disturbances, 49-50 time since death, 117 Bitemark analysis, 131-132, see also Dental work; Teeth Black, as racial label, 104, 107, see also Race/ ethnicity/ancestry Blood typing (ABO), 132-133 Blow direction, 21 Blunt trauma, perimortem, 149 Body considerations, 115-116 Bolts (medical devices), 149 Bones bone-by-bone inventory, 23 confirmation, 71-73 cysts, 167 forensic anthropologist training, 18 good recovery, 57 inventory, 81 recovery site scenario, 11 spurs, 167 Boots footprint impression analysis, 130 recovery site scenario, 11 soil conditions, 49 Brittle bones, 154 Brown, John (example character), 8, 12, 179 Brown, John (example characters), 169 Build, complete adult skeleton report, 37, 39 - 40Bullets perimortem trauma, 149 recovery site scenario, 12

Buried vs. exposed bodies, 116 Burned remains, see also Trauma commingling, 25 confusion between human and animal bones, 75 difficulty of, 7 examination, scenarios requiring, 18 Bush, George H. W. (President), 80

С

Cadavers tissue thicknesses, 125-126 training, as credential, 28 Cadmium, 134 Calcaneus (os calsis), 189 Calvarium, 189 Carbon dating, see Radiocarbon dating Carnivores, 50, 151-153, see also Animals Carpal bones (carpus), 189 Carpus (carpal bones), 189 Case number, 67-68 Case questions age, 90-96 bone confirmation, 71-73 bones inventory, 81 commingling, 81-82 confirming human bone, 74-75 fundamentals, xii, 71, 101 individual characteristics, 99-101 race/ethnicity/culture, 82-84 sex, 84-90 stature, 97-99 time since death, 75-80 Case reconstruction, xiii, 169-175 Case report, see Reports Case samples, 169-175 Caskets, 54-55, see also Coffins Casting remains, 31, 33 Caucasoid peoples, 82-83, 104 Caudal, 189 Cause of death autopsy, 172 expectations, forensic anthropologists, 174 ¹⁴C dating, see Radiocarbon dating Center for Human Simulation, 127 Central Identification Laboratory (CIL), Thailand/Hawaii commingling of bones, 82 craniofacial superimposition, 128-129 flight of orphans, 25

forensic anthropologist location concentration, 26 historical developments, 3-4 Cervical, 189 Cervical ribs, 162 Chain of evidence, 45, 135 Changes, natural and intentional confusion, 57 forensic anthropologist training, 18 soil disturbances, 47 Charge-coupled device (CCD) cameras, 140 - 141Childbirth, 95 Children maxilla, 91 Children and child abuse age accuracy, 90 antemortem trauma, 145-146 bitemark analysis, 132 bones, confusion, 75 clues to sex, 85 complicating factors, 62 fractures, 145-146 mandible, 91 perimortem trauma, 149 Chromosomes, 139-140, see also DNA (deoxyribonucleic acid) Civilian air crashes, 25 Civil War, 1 Clavicle, 189 Clothing clues to sex, 84-85 reconstruction of context, 56 recovery site scenario, 11 Clouds, 119 Coccyx, 189 Coffins, see also Caskets blood typing (ABO), 133 embalming, 75 postmortem trauma, 154 preservation of body, 75 swapping mummies in, 86 Coins, 12 Cold water, 63, 117 Colorado Bureau of Investigation, 65 Color of bones, 116 Combined DNA Indexing System (CODIS), 142 Commented, 189 Commingling remains complicating factors, 61-62 flight of orphans, 25

key questions, 81-82 Conclusions, tentative or unsubstantiated, 35-36 Condyle, 189 Confirming human bone, 74-75 Congenital, 189 Congenital anomalies, 160-162 Context of case ground rules establishment, 30 reconstruction, 54-56 Contextual Description form, 182 Convicted offender databases, 141-142 Copper, 134 Coracoid process, 189 Coronal plane, 189 Corpus, 190 Costal, 190 Court and court testimony bias, 30 DNA testing, 135 hyoid inadmissibility, 23, 25, 81 photography, 31 value based on records, 175 Cover Sheet form, 178 Coyle, Heather Miller, 137-142 Craniofacial superimposition, 128-129 Craniofacial superimposition technique, 5 Cranium, 190 Credentials, forensic anthropologists, 26 - 29Crest, 190 CT scanning technology, 127-128 Cuboid, 190 Cultural affiliation, 105 Cultural anthropology, 27 Cutting instrument forensic anthropologist training, 21 perimortem trauma, 151

D

Darkness/daylight hours, 119 Databases DNA, 141–142 skull measurements, 108 Daylight/darkness hours, 119 Decomposing remains commingling, 25 degree of difficulty identifying, 172 examination, scenarios requiring, 18 expectations, forensic anthropologists, 173

improper recovery site approach, 8 - 10proper recovery site approach, 10 - 12steps to facilitate investigation, 174 Degenerative, 190 Dental work, see also Bitemark analysis; Teeth age indicator, 91 burned remains report, 40, 41 cultural affiliation, 106 forensic anthropologist training, 21 human remains determination, 74 individual characteristics, 99 pathologic bone changes, 159 photography, 31 Revere, Paul, 1 specific group focus, 18 time since death, 79 Dentition, 190 Deoxyribonucleic acid, see DNA Destruction of remains, 61 Diaphysis, 190 Dickens, Charles, 2 Digit, 190 Direct facial reconstruction, 122-128 Direction of blows, see Blow direction Dirt, see Soil and soil disturbances Diseases, 159-167 Dismemberment estimation of stature, 7 examination, scenarios requiring, 18 flight of orphans, 25 perimortem trauma, 150 Disposition of body, burned remains report, 41, 42 Distal, 190 DNA (deoxyribonucleic acid) benefits, 141 databases, 141-142 defined, 138-141, 190 forensics, 137-138 fundamentals, xiii future trends, 142 limitations, 141 sex determination, 90 testing, 134-135 Doe, John (example), 159 Dogs, 50-53, see also Animals Dorsey, George A., 2–3 Drugs, 174 Dwight, Thomas, 1-2

E

East Asian racial label describing remains, 104 racial traits, 107 Ectocranial, 190 Education, 26-28 Embalming, 75, 115 Entomology, 117-118, 190 Environmental categories, 118-119 Epiphysis, 190 Equipment field recovery, 66 ground rules establishment, 30 minimum list, 30-31 supplying, ground rules establishment, 29 Ethmoid bone, 190 Ethnicity, 105, see also Race/ethnicity/ ancestry Examination, 18, 23 Excavation case report, 68 field recovery, 67 method, 57-59 supervision, as credential, 27 Expectations forensic anthropologist, 173 ground rules establishment, 29 Expert witness testimony, 3, see also Court and court testimony Explosions, 25, 99-101 Exposed vs. buried bodies, 116 External, 190 Extraneous people, scene investigation, 10 - 11Extra ribs, 162 Eye color, 7 Eyeglasses, 49

F

Facial features, 7, 172, *see also* Skull Facial reconstruction, 121–129 *FBI Law Enforcement Bulletin*, 3 Fee structure, 29, 33–34 Feet, *see* Footprint impression analysis Femur bowing, 76–77 defined, 190 Fibula, 190 Fibula, 190 Field Museum of National History, 2

Fingerprints decomposing remains, 7 degree of difficulty identifying, 172 identification and individualization, 138 Finger skin, 172 Follow-up steps, skeletal abnormalities, 167 Fontanel, 190 Footprint impression analysis, 129-130 Foramen, 190 FORDISC software program, 108, 127 Forensic anthropologists contributions to cases, 23, 27 insufficient training, 26 Forensic anthropologists, selection anthropology, 17 archaeologists, 17 case reports, 35-44 credentials, 26-29 faulty assumptions, 16 forensic anthropologists, 16-17 fundamentals, xii ground rules, 29-34 interviewing, 26-29 misunderstanding scenario, 15-16 physical anthropologists, 17 public interest and misconceptions, 16 skill and ability, 17-26 Forensic Anthropology Summary form, 179 - 180Forensic entomologists, 23 Forensic odontologists ancient or modern remains, 78 bitemark analysis, 131-132 corroboration, 172 craniofacial superimposition, 128-129 defined, 191 skeletonized remains, 25 Forensic pathologists, 23 Forensic radiologists, 23 Forensics defined, 190 DNA, 137-138 Forensic toxicology expectations from, 174 techniques, special, 133-134 Forms, see Reports Fossa, 190 Fractures antemortem trauma, 145-148 defined, 190 forensic anthropologist training, 21 individual characteristics, 99

perimortem trauma, 149 postmortem trauma, 153–154 Frontal, 190 Frontal bone, 190 Frontal sinuses, 159 Furue, Tadao, 5, 128–129 Future developments DNA, 142 photography, 31

G

Gander Mountain plane crash, 5 Gas chromotography/mass spectrometry (GCMS), 133 GCMS, see Gas chromotography/mass spectrometry (GCMS) General Description of Remains form, 184 - 185General Information form, 181 Genu, 190 Geographical races, 104 Geographic regions of experience, as credential, 28 Gill, George W., 103-111 Glaister, John, 128 Glossary, 189-192 Gotham Center case sample, 169-175 Gout, 167 Greasy bones, 77, 116 Ground cover, 30 Ground rules establishment, 29-34 Gunshots, see Bullets

Η

Hair color, 7, 21 Handedness burned remains report, 40, 41 complete adult skeleton report, 37, 38 individual characteristics, 101 Head, 190 Heavy toxic metals, 133-134 Height, see also Stature burned remains report, 40, 41 complete adult skeleton report, 37, 38 forensic anthropologist training, 21 Hematoma, 190 Hemivertebra, 190 Hinklemuff, Eustace (example character), 171 Hispanics, 105, 109-110

Historical developments, xii, 1–5 Homicide until proven otherwise, 9 Human Remains Investigation forms Contextual Description, 182 Cover Sheet, 178 Forensic Anthropology Summary, 179-180 General Description of Remains, 184-185 General Information, 181 Inventories, 186-187 Photo Inventory, 187 Recovery Area, 183 Video Inventory, 187 Humerus, 190 Humidity, 119 Humpback/hunchback, see Kyphosis Hyoid bone bone-by-bone inventory, 23, 25 defined, 190 missing bones, 81 Hypervariable regions, 138

I

Ice Man, 123 Identical twins, 138, 141 Identification mandible, 66 materials, corroboration, 172 nearly complete remains report, 43 pillars of skeletal, 103 video superimposition, sole unreliability, 129 Idiopathic, 190 Idiopathic scoliosis, 162 Ilium, 190 Illness, individual characteristics, 101 Imaging techniques, 127–128 Implanted medical devices, 99, 149 Improper recovery site method, 8-10 Individual characteristics, 99-101 Infants, see also Children age accuracy, 90 complicating factors, 62 Infections, bone and spine, 101, 163, 165 Inferior, 190 Information sharing, 29-30 Injuries, past cultural affiliation, 106 footprint impression analysis, 130 forensic anthropologist training, 21

Innominate bone, 190 Insects ancient or modern remains, 78 DNA databases, 142 time since death, 117-119 Internal, 190 Internal organs, 172 Intervertebral disk, 191 Interviewing forensic anthropologists, 26 - 29Intracranial, 191 Inventory, case report, 68 Inventory forms, 186-187 Ischium, 191 "Is it bone?", 71-73 "Is it human?", 74-75 "Is it modern?", 75-80 Island of Yap, 47, 49, 116 "Is there more than one person present?", 81-82

J

Jewelry clues to sex, 85 postmortem trauma, 153 recovery site scenario, 11 Jewish Americans, 105 Job interview, *see* Interviewing forensic anthropologists Joints, past injury, 21

K

Kentucky, 26 Kerley, Ellis, 4-5 Key questions age, 90-96 bone confirmation, 71-73 bones inventory, 81 commingling, 81-82 confirming human bone, 74-75 fundamentals, xii, 71, 101 individual characteristics, 99-101 race/ethnicity/culture, 82-84 sex, 84-90 stature, 97-99 time since death, 75-80 Keys, 153 Klonaris, N.S., 129 Knife wounds, 149 Korean War, 4

Krogman, Wilton Marion, 3, 5 Kyphosis, 162, 191

L

Laboratory director, as credential, 28 Lead, 134 Length scale, 129-130 Letter of agreement, 31-32 Levisky, Joe, 134 Limitations, DNA, 141 Lip, 191 Livor mortis, 114 Local races (subdivisions), 104 Locard's exchange principle, 137 Location of remains, 56 Loerzel studies, 3 Lucy (fossil skull), 122 Luetgert, Adolph, 3 Luetgert, Louise, 3 Lumbar, 191

Μ

Magnetic resonance imaging (MRI), 127 Major races, 104 Malignant tumors, bones, 167 Mandible animal scattering, 53 children, 91 defined, 191 sexual differences, 88 victim identification, 66 Wenu-hotep, 86 Manubrium, 191 Maps case report, 68 recovery site scenario, 11 Mass/size of body, 115 Mastoid case report example, 37 defined, 191 sexual characteristics, 88, 90 Material, 56 Maternal lineage, 139 Maxilla case report examples, 38, 39 children, 91 craniofacial superimposition, 129 defined, 191 growth chronology, 94

lack of dental identification, 99 McKern, Thomas W., 4 Media designated person, 46 misconceptions due to, xi, 16 news, 31 Medial, 191 Medical conditions, 18 Medical devices, 99, 149 Medicolegal, 191 Mercury, 134 Mesoamerican Indian, 105 Metabolic diseases, bones, 167 Metacarpals, 191 Metaphysis, 191 Metastatic bone cancer, 167 Metatarsal confused with animal, 172 deer, 34 defined, 191 Microenvironment, 116-118 Military air crashes, 25 Minor distinctions, 104 Mitochondrial DNA (mtDNA), 139 Modification, case reports, 35 Mongoloid peoples, 82-83, 104 Morphology, 191 MRI, see Magnetic resonance imaging (MRI) MtDNA (mitochondrial DNA), 139 Multiple bodies, see Commingling remains Mummies, swapping coffins, 86 Museum collections, as credential, 28

Ν

NAGPRA, see Native American Graves Protection and Repatriation Act (NAGPRA) Nails (medical devices), 149 Nasal, 191 Native American describing remains, 104 remains, 79-80 skull features, 106-107, 110 Native American Graves Protection and Repatriation Act (NAGPRA), 80, 155 Navicular, 191 Negroid peoples, 82-83, 104 Nonhuman DNA, databases, 142 Normal, identification of, 21

Nucleotides, 139, *see also* DNA (deoxyribonucleic acid) Numbering system, 67–68

0

Obturator foramen, 191 Occipital bone, 191 Occiput, 191 Odontologists, *see* Forensic odontologists Odors, 23 Olecranon, 191 Orbit, 191 Os calsis (calcaneus), 189 Ossification, 191 Osteology, 28, 191 Osteomyelitis, 165, 167, 191 Osteon counting, 4, 130–131

P

Palate, 191 Paleoserology, 132-133 Parietal bone, 191 Parkman, George, 2 Paternity cases, 140 Pathologic bone changes, 159-167 Pathology, see also Trauma burned remains report, 40, 41 complete adult skeleton report, 37, 39-40 defined, 191 nearly complete remains report, 43 PCR, see Polymerase chain reaction (PCR) testing Pelvic inlet, 191 Pelvis clues to sex, 85, 89 defined, 191 Perimortem, 191 Perimortem trauma burned remains report, 40, 42 complete adult skeleton report, 37, 39 fractures, 148 fundamentals, 149-151 nearly complete remains report, 43-44 Periosteum, 191 Permission, keeping physical remains, 31, 33 Personal effects clues to sex, 85 cultural affiliation, 106 good recovery, 57

ground rules establishment, 29-30 recovery site approach, 7 recovery site scenario, 9 Personnel, list and roles, 68 Phalanges, 191 Phases of activity, 18 pH factor, 119 Photographic superimposition, 128 Photography case report, 68 footprint impression analysis, 129-130 ground rules establishment, 29, 31 reconstruction of context, 56 recovery site scenario, 11 Photo Inventory form, 187 Physical anthropologist experience, as credential, 28 historical expert testimony, 3 Physical characteristics, 37 Physical observations, 35 Pickering, Robert, 5, 36, 132 Pillars of skeletal identification, 103 Pins (medical devices), 149 Plains Indian tribes, 2, 106, 110 Plane crashes commingling of remains, 25 ground rules establishment, 31 Plants blood typing (ABO), 132 DNA databases, 142 information sharing, context of case, 30 soil disturbances, 49 time since death, 117, 119 Plastic bags, 133 Plates (medical devices), 149 Poisons, 174 Polymerase chain reaction (PCR) testing, 135, 140 Polynesians, 104 Positioning of remains clues to death, 173 reconstruction of context, 56 recovery site scenario, 8, 11 Posterior, 191 Postmortem, 192 Postmortem disturbance burned remains report, 41, 42 nearly complete remains report, 43-44 Postmortem trauma burned remains report, 40, 42 fundamentals, 151-154 nearly complete remains report, 43-44

Precipitation, 119 Pre-Civil War, 1–2 Previous trauma, 18, *see also* Injuries, past Primary malignant tumors, bones, 167 Procedures, case report, 68 Process, 192 Proper recovery site method, 10–12 Prostheses, 99, 149, 192 Proximal, 192 Pseudo, 192 Pseudotrauma, 155 Pubic symphysis, 3, 93, 95 Pubis, 192 Publications list, as credential, 28

Q

Questions, see Key questions

R

Race/ethnicity/ancestry accuracy, 109-110 burned remains report, 40, 41 complete adult skeleton report, 37 defined, 104-107 expectations, forensic anthropologists, 173 flight of orphans, 25 fundamentals, xii, 103, 110 key questions, 82-84 methodologies, 107-108 nearly complete remains report, 42, 43 pillar of skeletal identification, 103 specific group focus, 18 Radiocarbon dating ancient or modern remains, 78 techniques, special, 134 Radiologists, 23 Radius, 192 Reconstruction, see also Case reconstruction forensic anthropologist training, 17 presented with remains, 54-56 sample, 169-175 Recovery, forensic anthropologist training, 23 Recovery Area form, 183 Recovery site approach fundamentals, xii, 7 implantable medical devices, 149 improper method, 8-10

proper method, 10–12 Reference population databases, 141-142 Relationships, establishing beforehand, 172-173 Remains, see also specific type agreement with artifacts, 78 ground rules establishment, 31, 33 Reports burned remains (YYY), 40-42 complete adult skeleton (XXX), 37-40 conclusions, tentative or unsubstantiated, 35-36 as credential, 28 format, 36 forms, 174-175, 177-187 fundamentals, 35-36 ground rules establishment, 29 modification, 35 nearly complete remains (ZZZ), 42-44 purpose, 35 recovering, skeletonized remains, 67-68 samples, 36-44 written vs. verbal, 35 Response times, 29 Responsibilities, 31 Resting spots, animals, 50 Restriction fragment length polymorphism (RFLP), 135, 141 Revere, Paul, 1 RFLP, see Restriction fragment length polymorphism (RFLP) Ribs, extra, 162 Rickets, 101, 167 Robbins, Louise M., 129 Rodents, 50 Ruxton, Buck, 128 Ruxton, Isabella, 128

S

Sacroiliac joint, 192 Sacrum, 192 Sagittal plane, 192 Samples, *see* Case samples Scapula, 192 Scattered remains, 173, *see also* Animals Scavengers postmortem trauma, 151–153 time since death, 119 Scene investigation, 8, 10 Schilling, Amy, 127–128 Schmorl's nodules, 160 Sciatic notch, 192 Scoliosis, 162, 192 Screws (medical devices), 149 Scrooge, Ebenezer (character), 2 Scurvy, 101 Season of year, 119 Securing site, 10 Sex burned remains report, 40, 41 complete adult skeleton report, 37 expectations, forensic anthropologists, key questions, 84-90 mandible, 88 nearly complete remains report, 42, 43 pelvis importance, 108 photography, 31 pillar of skeletal identification, 103 specific group focus, 18 Sex chromosomes, 140 Sexual assault bitemark analysis, 132 Y-STR typing, 140 Sexual dimorphism, 85 Shiny objects, 153 Shoes, see also Boots footprint impression analysis, 129-130 recovery site scenario, 11 Short tandem repeats (STRs), 139 Shy, William M. (Lt. Colonel), 75, 115 Sinuses, 159, 192 Size/mass of body, 115 Skeletal abnormalities, follow-up steps, 167 "Skeletal Age Changes in Young American Males," 4 Skeletal remains, see also Race/ethnicity/ ancestry accuracy, 109-110 commingling, 25 defined, 104-107 degree of difficulty identifying, 172 examination, scenarios requiring, 18 expectations, forensic anthropologists, 173 fundamentals, 103, 110-111 improper recovery site method, 8-10 lack of soft tissue or organs, 25 methodologies, 107-108 proper recovery site method, 10-12 rapid recovery, 17 steps to facilitate investigation, 174

Skull age indicator, 92 defined, 192 indicator of sex, 88, 90 measuring, 125 racial characteristics, 83, 107-108 Smith, ol' man (example character), 29 Snow, Charles, 3-4 Snow cover, 119 Soil and soil disturbances blood typing (ABO), 132-133 field recovery, 66 information sharing, context of case, 30 recovery site scenario, 11-12 Speculation, 35 Spine, 192 Spine infections, 163, 165 Spitzer, Victor, 127 Stab wounds, 149 Stacked caskets, 54-55, see also Coffins Standardized forms, 175, see also Reports Stature, see also Height burned remains report, 40, 41 disarticulated remains, 7 expectations, forensic anthropologists, 173 key questions, 97-99 pillar of skeletal identification, 103 specific group focus, 18 Steele's formula, 38 Sternum, 192 Stewart, T. Dale, 1, 3-4 STRs, see Short tandem repeats (STRs) Subspecies, 104 Sunlight exposure, 116 Superficial, 192 Superimposition, 128–129 Superior, 192 Supplies and services, 30 Supraorbital, 192 Surgeries, past, 21, see also Injuries, past Surgical devices, see Medical devices

Т

Talus, 192 Tarsal bones, 192 Tattoos forensic anthropologist training, 21 nearly complete remains report, 42, 43 Taylor, Zachary (President), 115, 134 Team selection, 10

Technical tests, 35 Techniques, recovery activities burned remains, 65-66 case report, 67-68 complicating factors, 60-63 destruction of remains, 65-66 equipment requirements, 45-47 excavation, 57-59 field recovery, 66-67 finding remains, 47-50 fundamentals, xiii, 45 presented with bone(s), 50-53, 60-62 presented with complete set of bones, 54-56, 62-65 recovery list, 68-69 scenarios, 57-66 Techniques, special ABO blood typing, 132-133 bitemark analysis, 131-132 craniofacial superimposition, 128-129 direct facial reconstruction, 122-128 DNA testing, 134-135 facial reconstruction, 121-129 footprint impression analysis, 129-130 forensic toxicology, 133-134 fundamentals, 121 osteon counting, 130-131 radiocarbon dating, 134 video superimposition, 129 Teeth, see also Bitemark analysis; Dental work age indicator, 91, 94 ancient or modern remains, 78 carving, 105-106 decorating, 105-106 forensic anthropologist training, 18, 21 human remains determination, 74 individual characteristics, 99 Native American, 75-76 soil conditions, 49 Temperature, 119 Temporal bone, 192 Terrorism attacks, 138 Testimony, see Court and court testimony Tests, case reports, 35 Thallium, 134 ά e Human Skeleton in Forensic Medicine, 3 Thomas, Charles C., 3 Thorax, 192 Three-race model, 83 Tibia, 192 Time of year, 116, 118-119

Time since death algor mortis, 114 body considerations, 115-116 buried vs. exposed bodies, 116 burned remains report, 41, 42 clouds, 119 daylight/darkness hours, 119 embalming, 115 environmental categories, 118-119 expectations, forensic anthropologists, 173 fundamentals, xiii, 113-114 humidity, 119 insects, 119 intact body, 115 key questions, 75-80 livor mortis, 114 mass/size of body, 115 microenvironment, 116-118 pH factor, 119 plant growth, 119 precipitation, 119 reconstruction of context, 56 scavengers, 119 season of year, 119 snow cover, 119 sunlight exposure, 116 temperature, 119 time of year, 116, 118-119 unwitnessed death, 172 Todd, T.W., 3 Tooth, see Bitemark analysis; Dental work; Teeth Toxic metals, 133-134 Toxicologists, see Forensic toxicology Transfer, 137 Trauma antemortem trauma, 145-149 commingling remains, 25 examination, scenarios requiring, 18 follow-up steps, skeletal abnormalities, 167 fundamentals, xiii pathologic bone changes, 159-167 perimortem trauma, 149-151 photography, 31 postmortem trauma, 151-154 pseudotrauma, 155 skeletal abnormalities, follow-up steps, 167 Trials, see Court and court testimony Trochanter, 192

Trotter, Mildred, 4 Tubercle, 192 Tuberculosis, 101 Tuberosity, 192 Tucker, Harold (Lt. Colonel), 35 Tumors, bones, 167 Tunneling mammals, 50, *see also* Animals Turtle shell confusion, 74

U

Ulna, 192 Union Oil Refinery (Romeoville, Illinois), 72 University of Colorado, 127 University of Glasgow, 128 University of Tennessee educational program, 26 FORDISC software program, 127 forensic anthropologist location concentration, 26 skull measurement database, 108 Unsolved crime scene DNA databases, 141–142 Unusual biological characteristics, 18, 31 Unwitnessed deaths, 171–172

V

Ventral, 192 Vertebra, 192 Vertex, 192 Video Inventory form, 187 Video recording, 68 Video superimposition, 129 Vietnam War, 4, 82 Viruses, DNA databases, 142

W

WAG (wild-assed guess) principle, 99

Warren, Charles P., 4-5, 25 Warren, Joseph, 1 Washington, D.C., 26 Water, cold, 63, 117 Webster, John White, 2 Weight, 7 Well-meaning individuals, 55-56 Wenu-hotep (mummy), 85-86 "What are the individual characteristics of the remains?", 99-101 "What bones are present?", 81 "What is the age?", 90-96 "What is the race, ethnicity, or cultural affiliation?", 82-84 "What is the sex?", 84-90 "What is the stature?", 97-99 White, as racial label, see also Race/ ethnicity/ancestry describing remains, 104 racial traits, 107 Wildlife officer, local, 173 Will County, Illinois, 63 Witnessed deaths, 171 World War II, 3, 93

X

Xiphoid process, 192 X-rays, 9

Y

Yada, Shoichi, 132 Yap Island, 47, 49, 116 Y-STRs, 140

Ζ

Zoological skeletal collection, 34 Zygomatic bone, 192

THE USE OF FORENSIC ANTHROPOLOGY SECOND EDITION

A forensic investigation requires a team of specialists from many different scientific fields of study along with legal and law enforcement specialists. In recent years, the range of cases on which forensic anthropologists have been consulted has expanded dramatically. When skeletal or severely decomposed remains are discovered, normal methods of identification such as facial recognition and fingerprinting are ineffective. *The Use of Forensic Anthropology, Second Edition* offers insights on how to find the right professional to assist with these difficult cases.

Features

- Presents the latest scientific technologies in easy-to-understand language
- Evaluates techniques such as facial reconstruction, blood typing, and analyzing bone fragments
- Discusses the major categories of trauma-antimortem, perimortem, and postmortem
- · Provides guidelines for finding and evaluating forensic anthropologists
- Uses examples and anecdotes to convey key information

The first responder to a scene with skeletal remains and the law enforcement agencies who become involved will likely be confronted with evidence that they cannot interpret. This volume provides a bridge for these professionals, enabling them to develop a standard protocol for investigating skeletal remains, highlighting important questions that must be answered, and assisting them in finding the right forensic anthropologist to solve the puzzle of an unexplained death.



CRC Press Taylor & Francis Group an **informa** business www.crcpress.com 6000 Broken Sound Parkway, NW Suite 300, Boca Raton, FL 33487 270 Madison Avenue New York, NY 10016 2 Park Square, Milton Park Abingdon, Oxon OX14 4RN, UK



68776

www.crcpress.com